



Dr. HAMMO`s

endo diary

with **MEDICLUS**



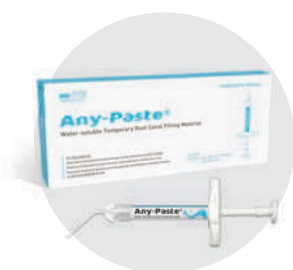

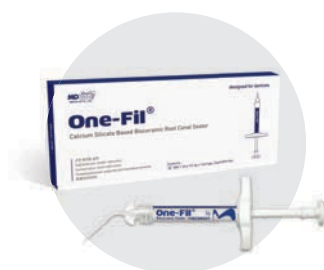

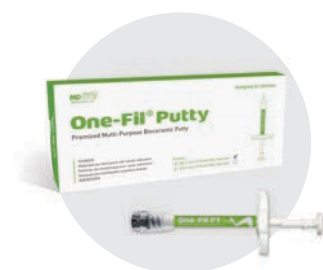

2021



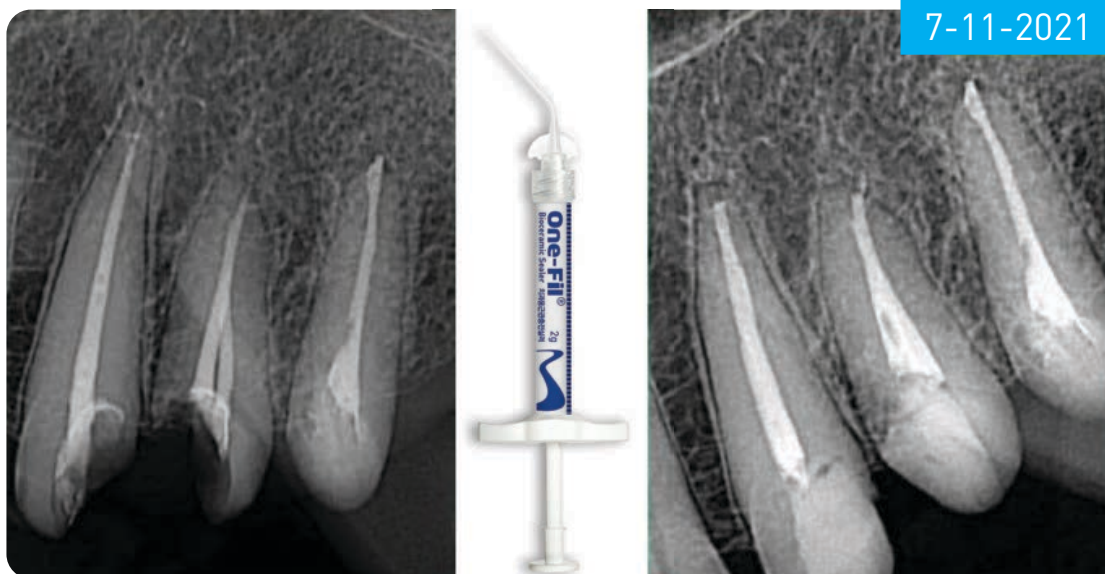

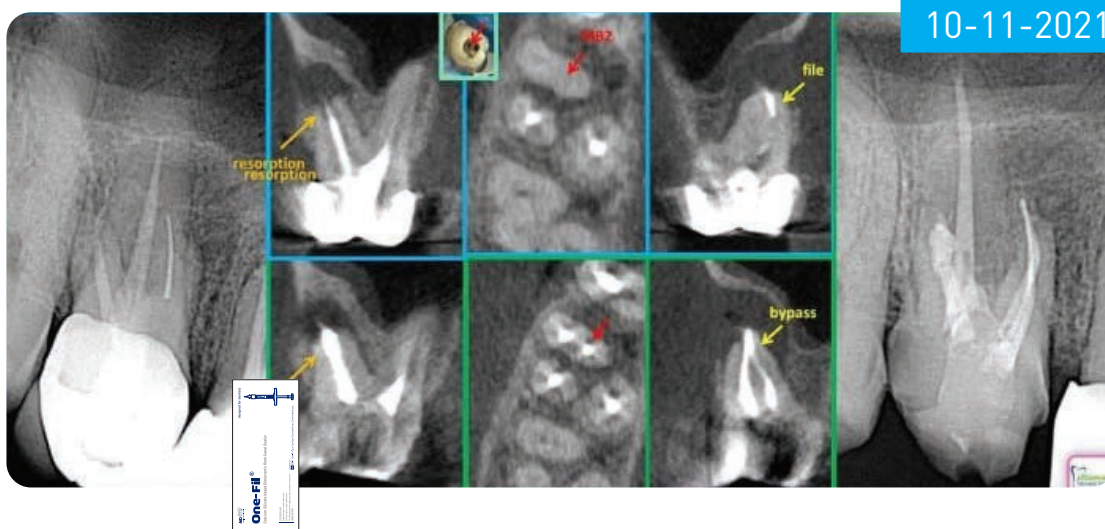

3 Challenges...

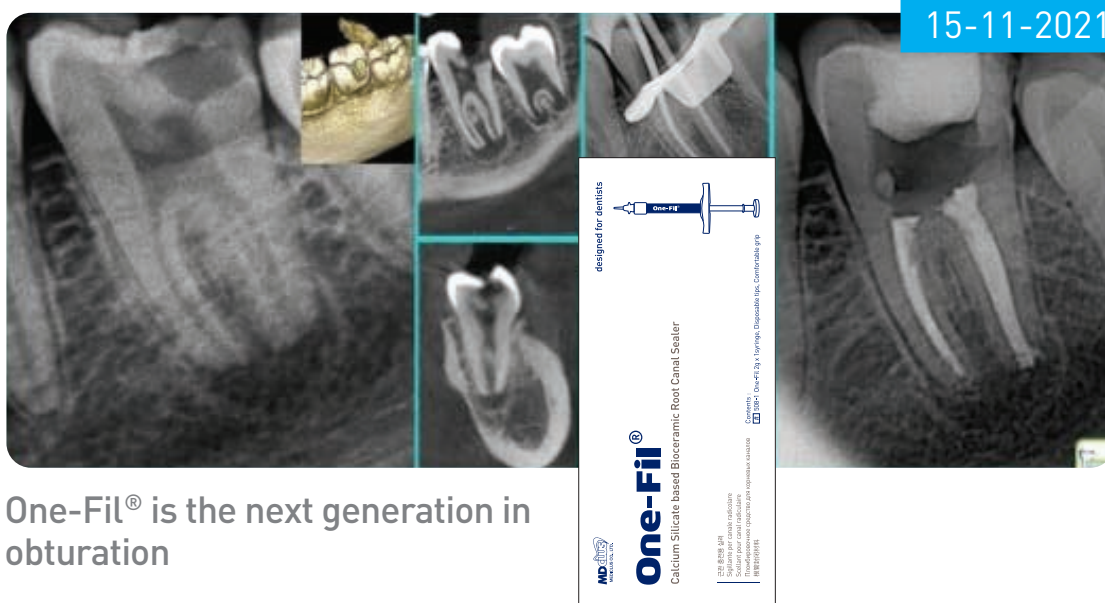

2022

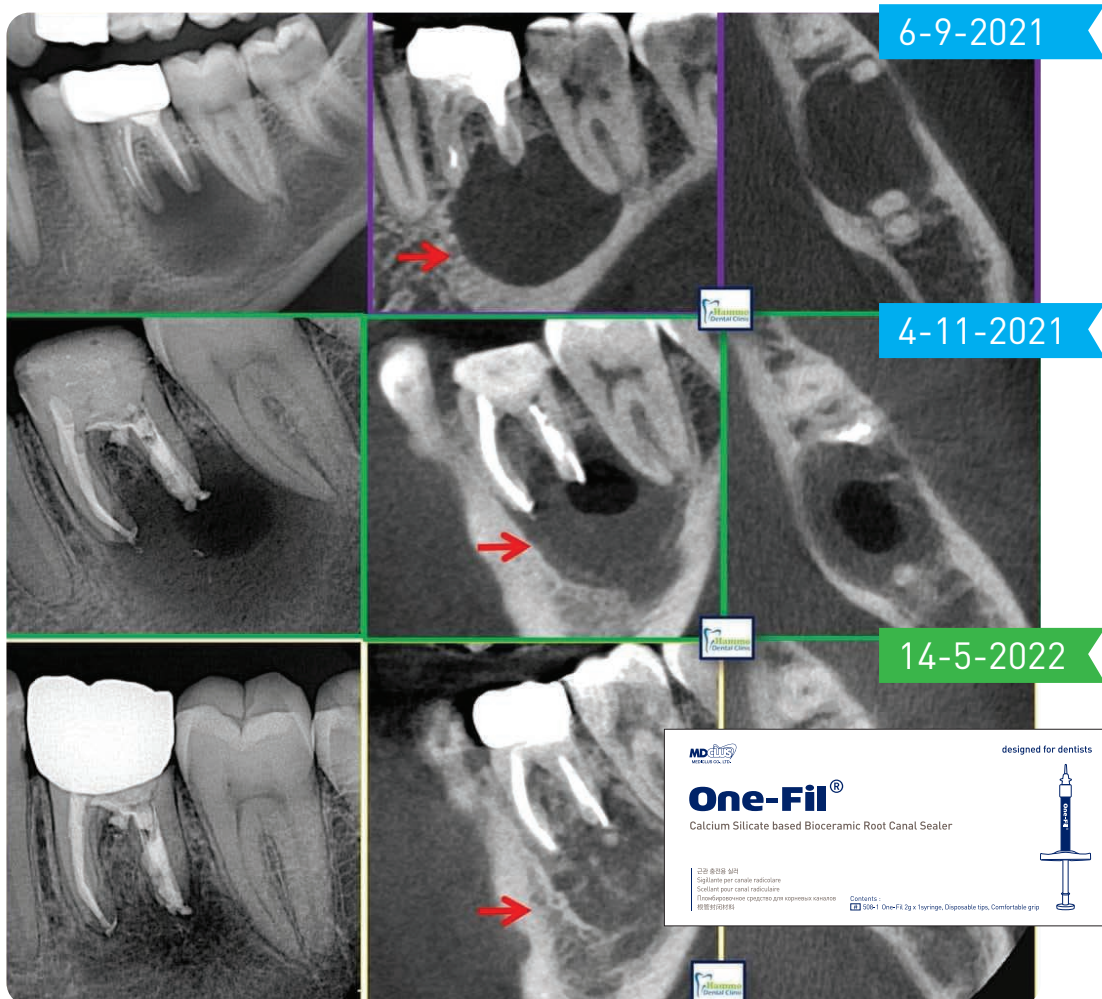

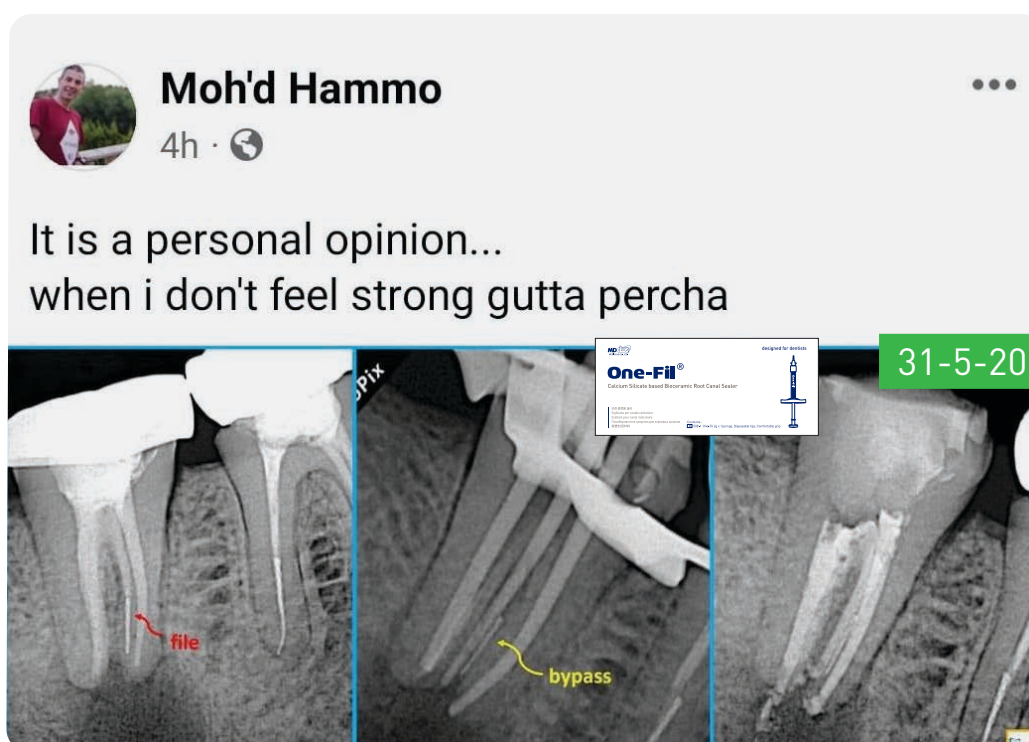

No tug back...use One-Fil®

2022



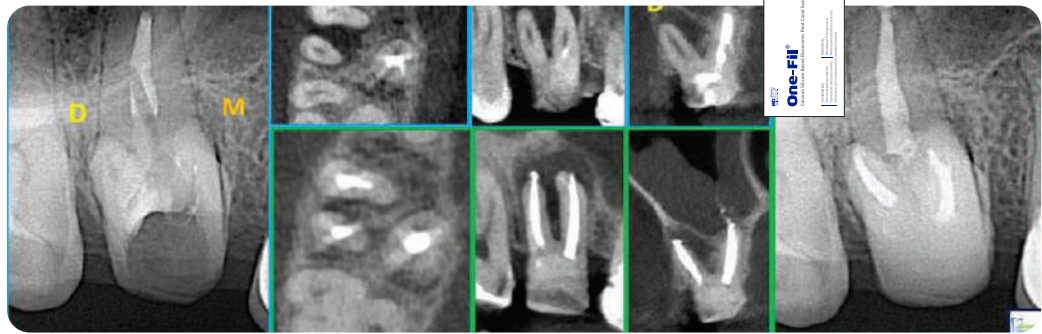

No strong Tug Back...Use One-Fil®



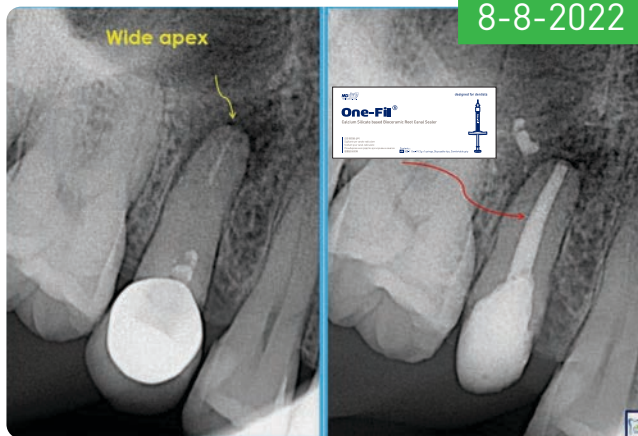

8-8-2022

10:54 AM

← Review Posts and Tags

Review Posts You're Tagged In

Settings

Moh'd Hammo

Just now · 🌐

wide foramen...tug back isn't strong enough...I use Bioceramic sealer with Gutta percha

Wide foramen...GP+Bioceramic sealer



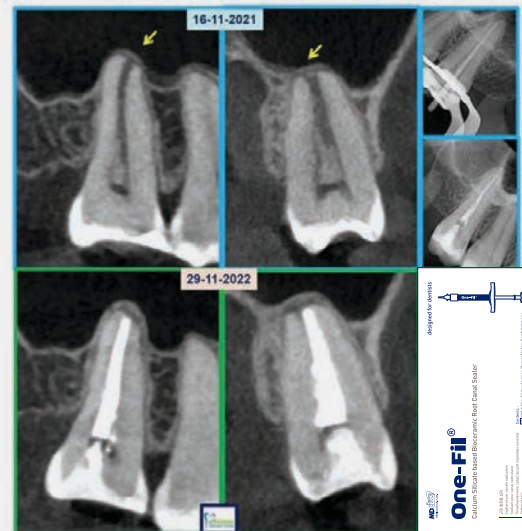

👍 Like

💬 Comment

➦ Share

Hide

Add to Profile



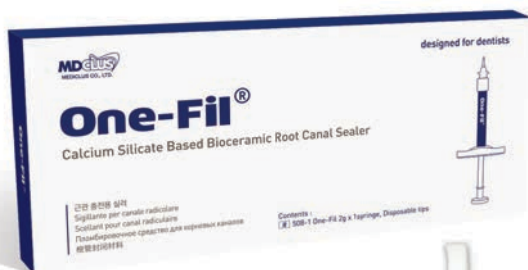

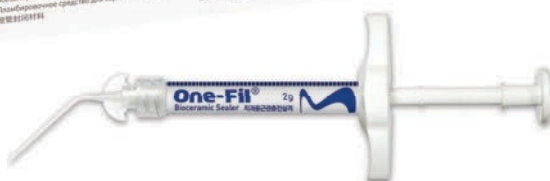

2022



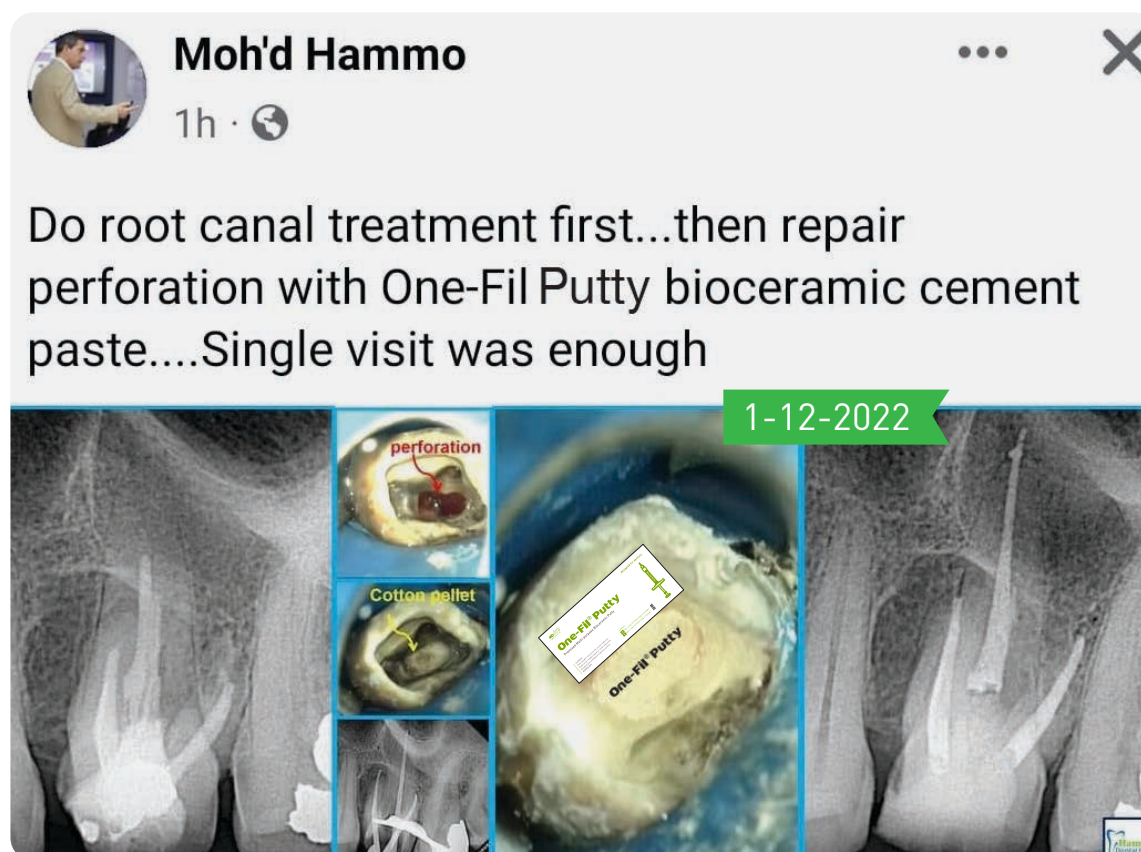

Single visit



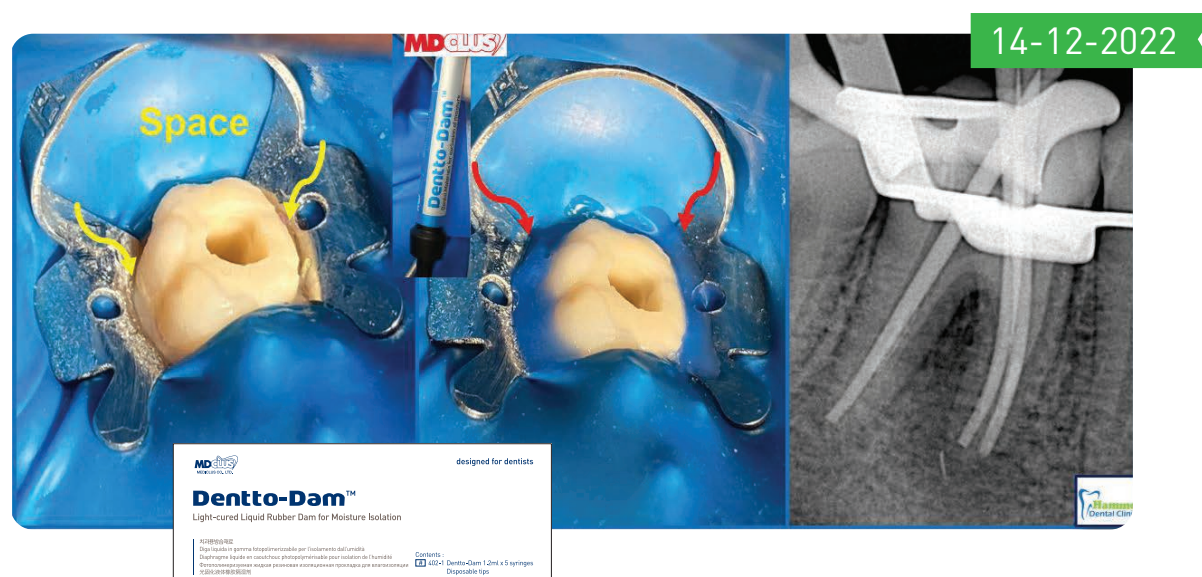

Secondary Isolation

2022

20-12-2022

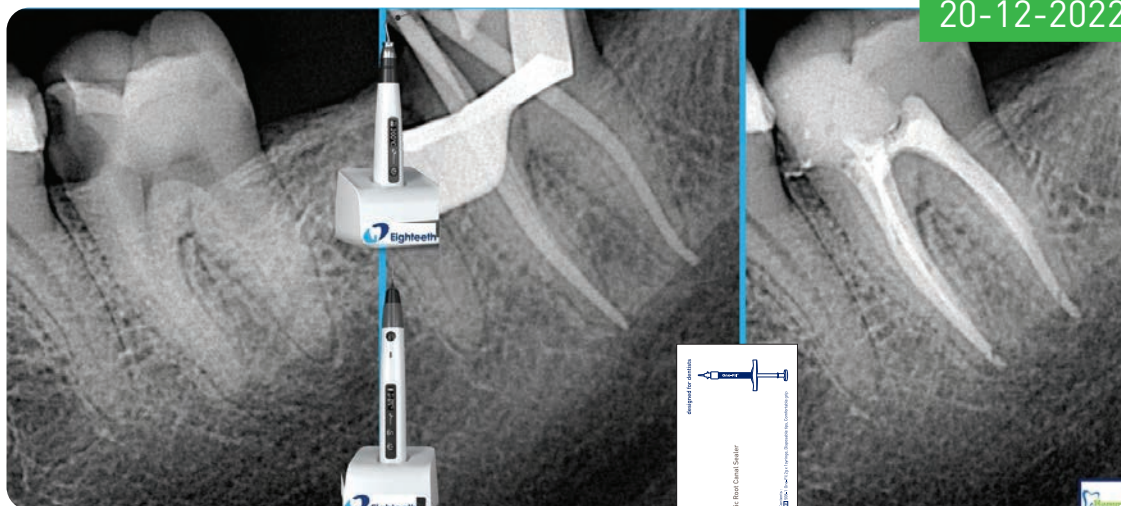

Warm Obturation with One-Fil®

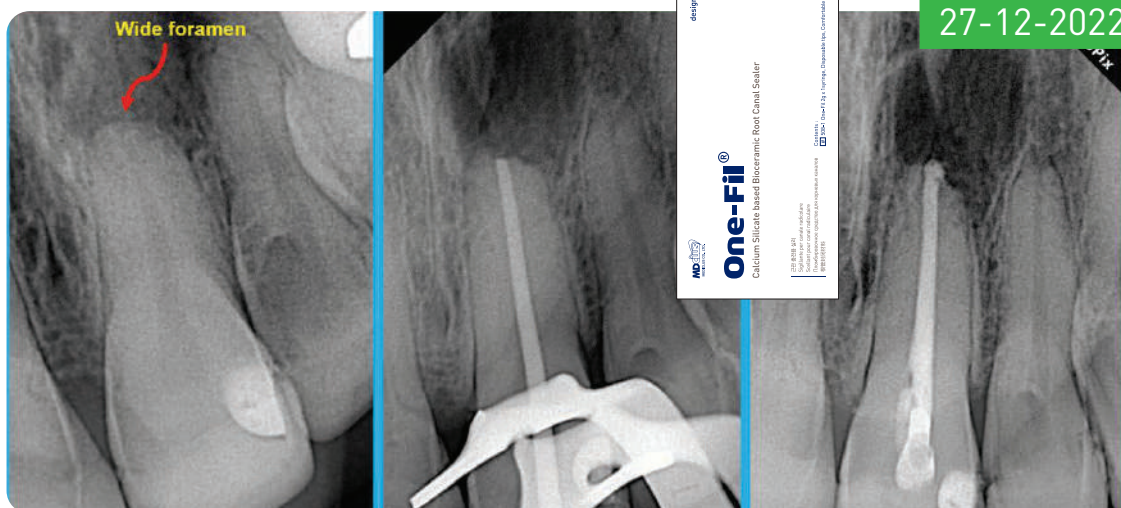

27-12-2022





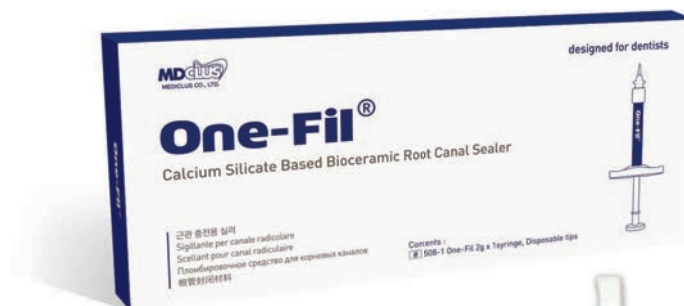

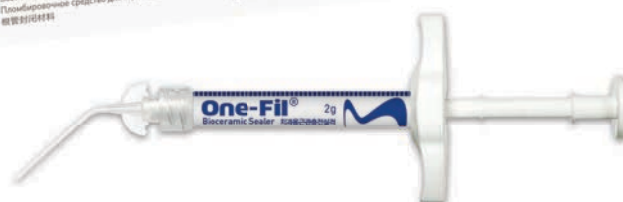

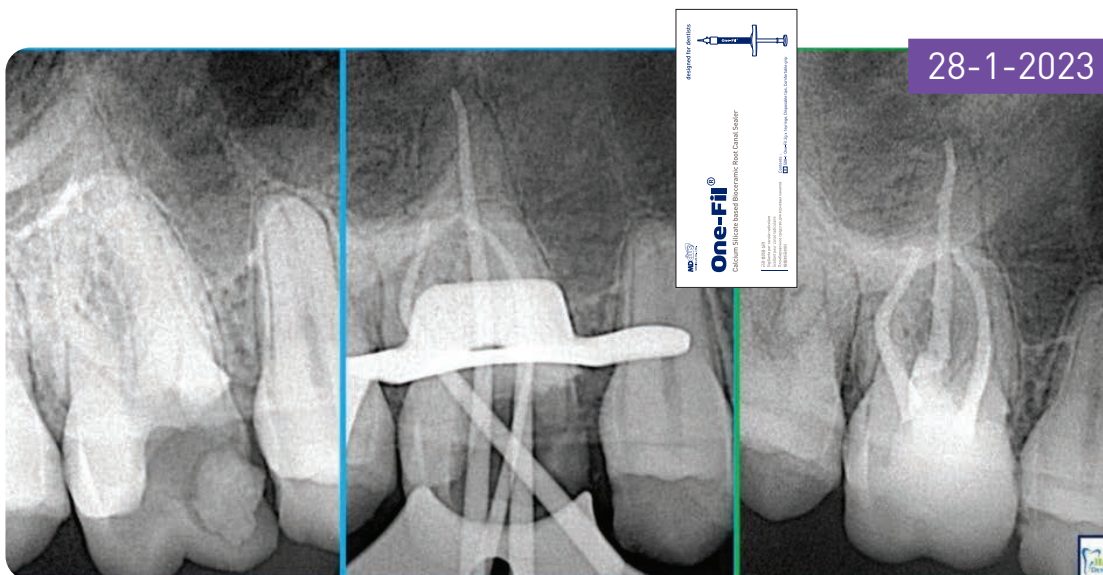

2023



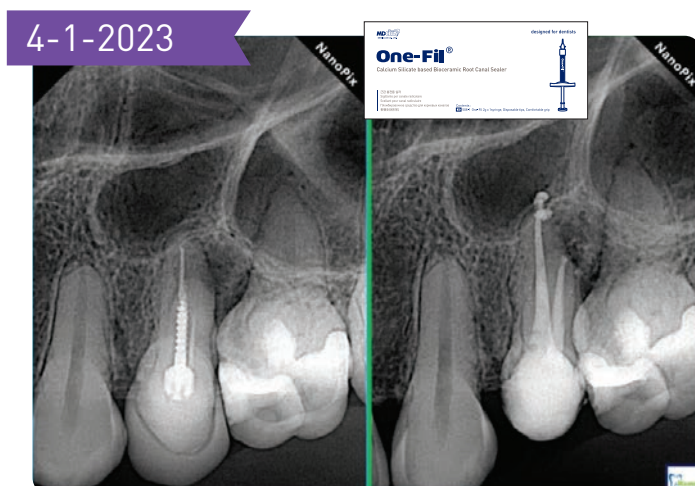

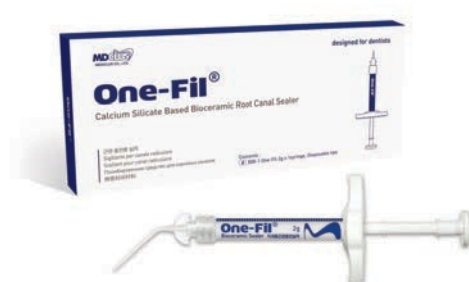

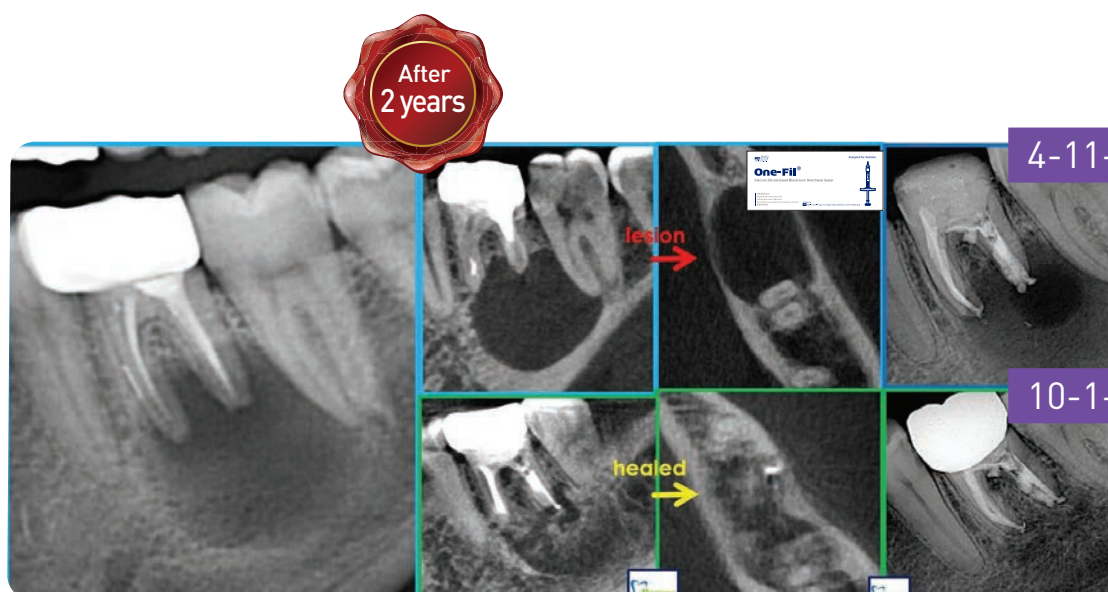

Impossible is nothing

2023

11-1-2023



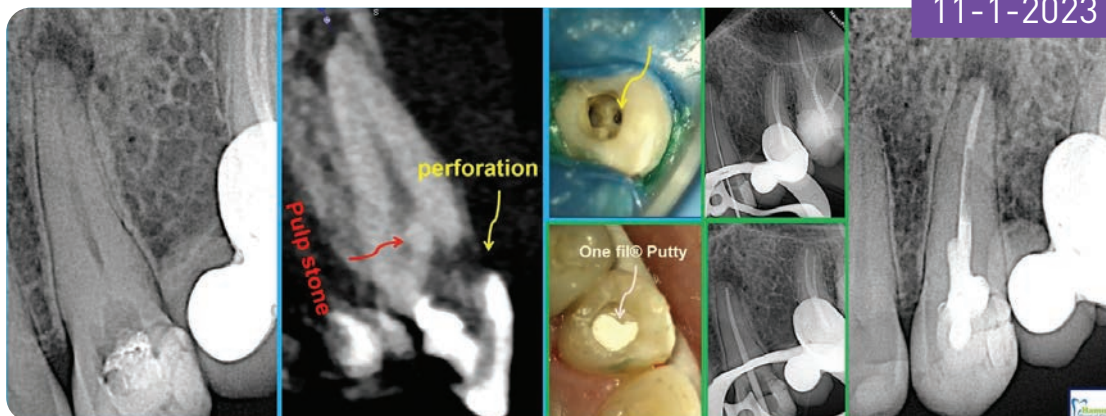

CBCT makes the whole difference

15-1-2023



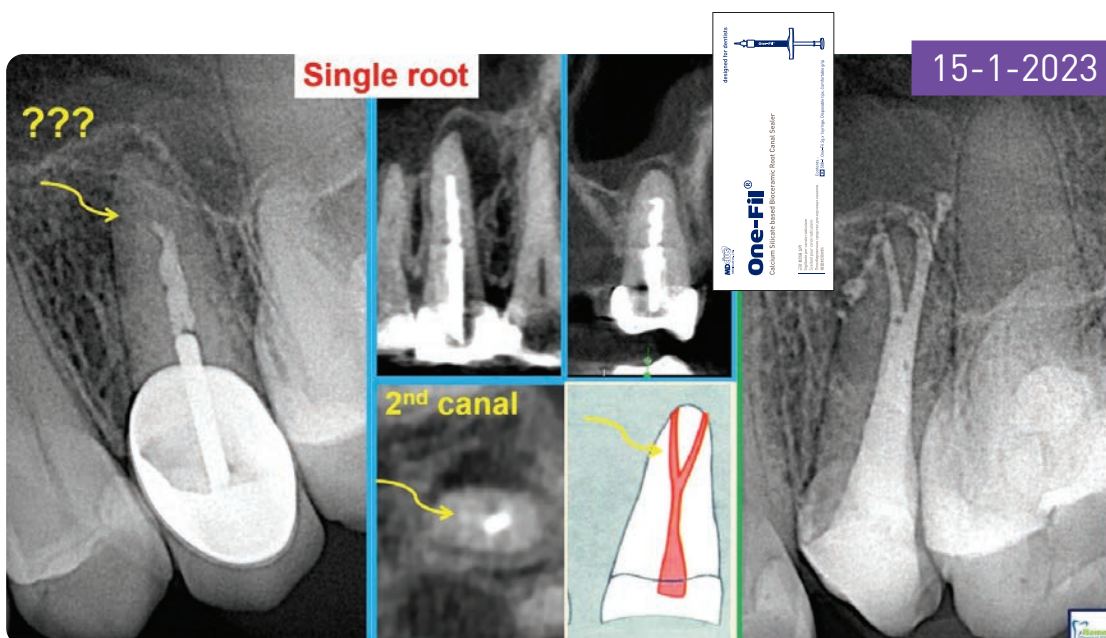

Type IV canals filled with One-Fil®

21-1-2023

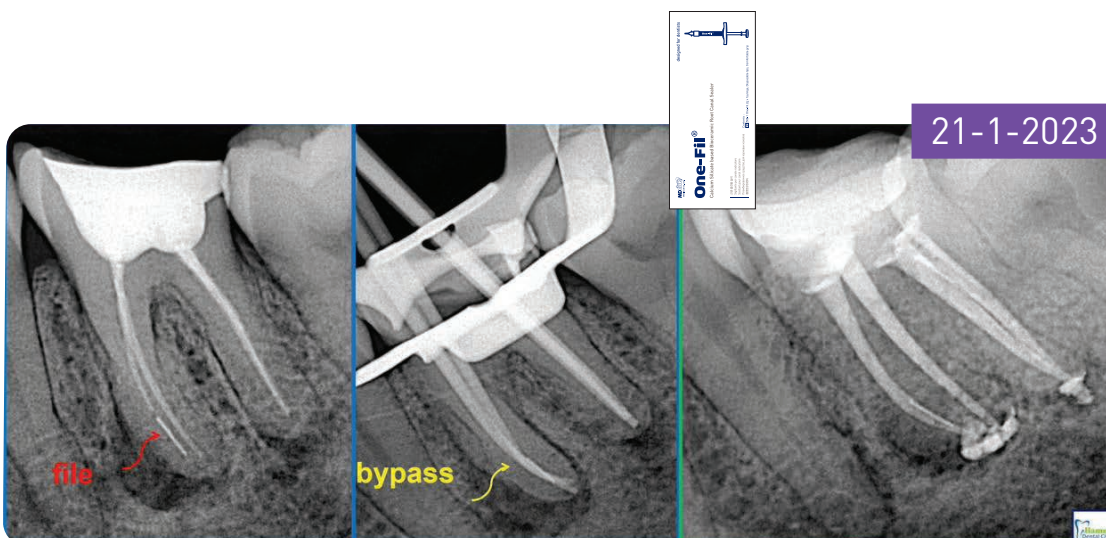

Bypass...Manual files game

2023

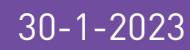

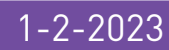

2023



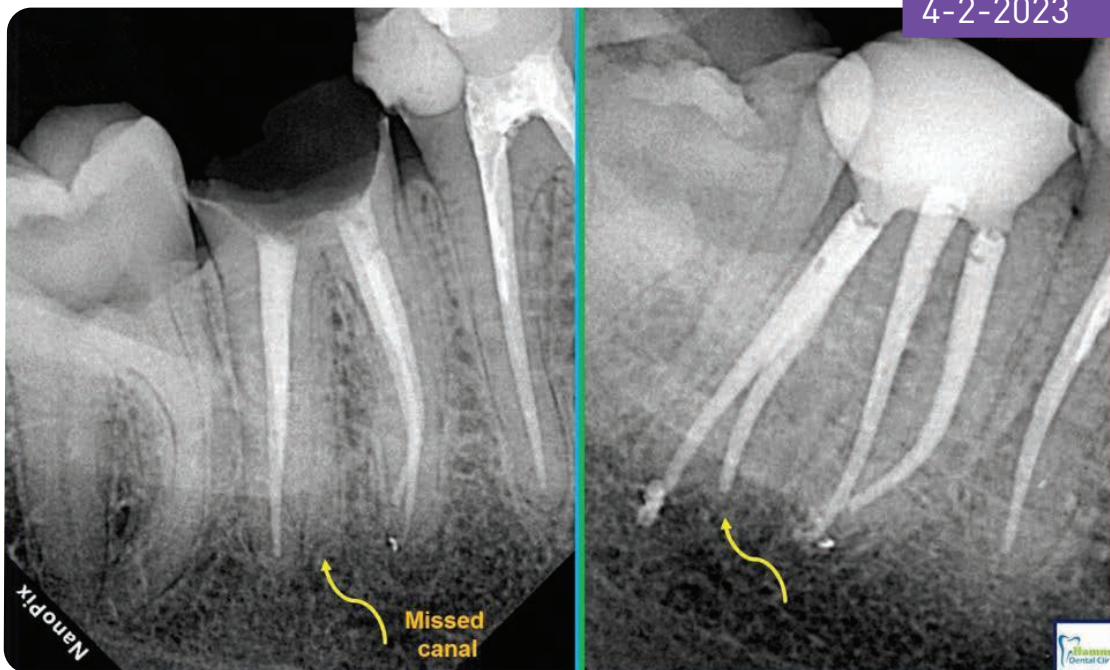

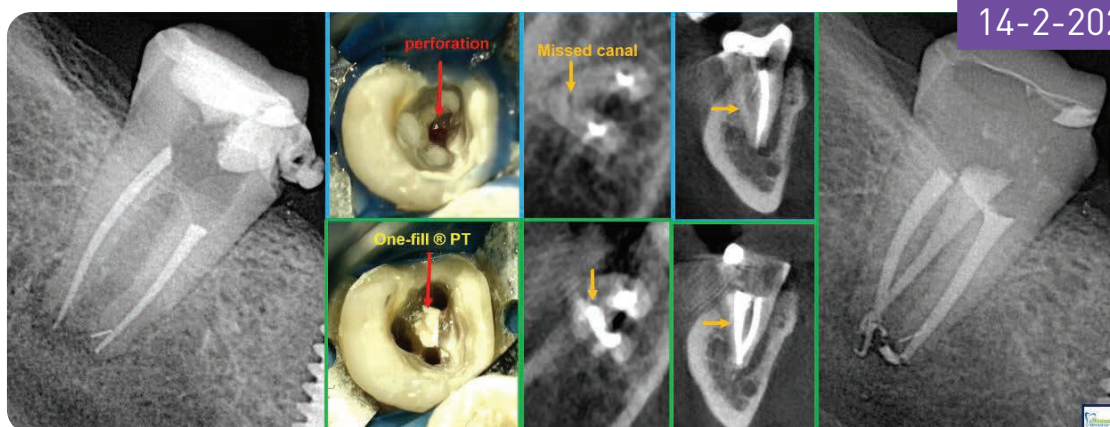

A difficult case





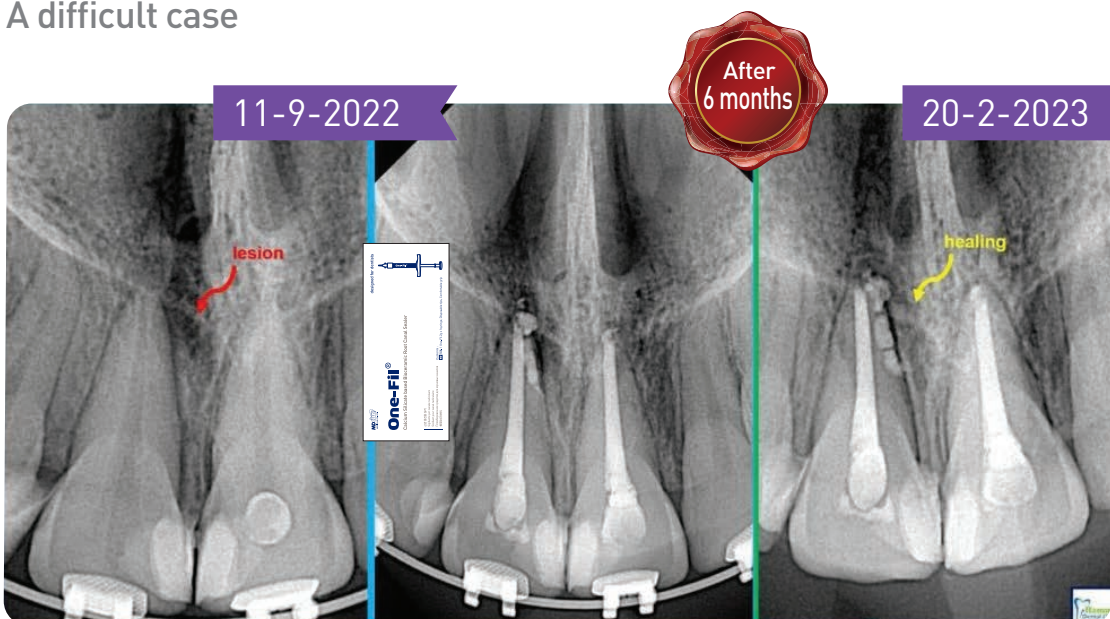

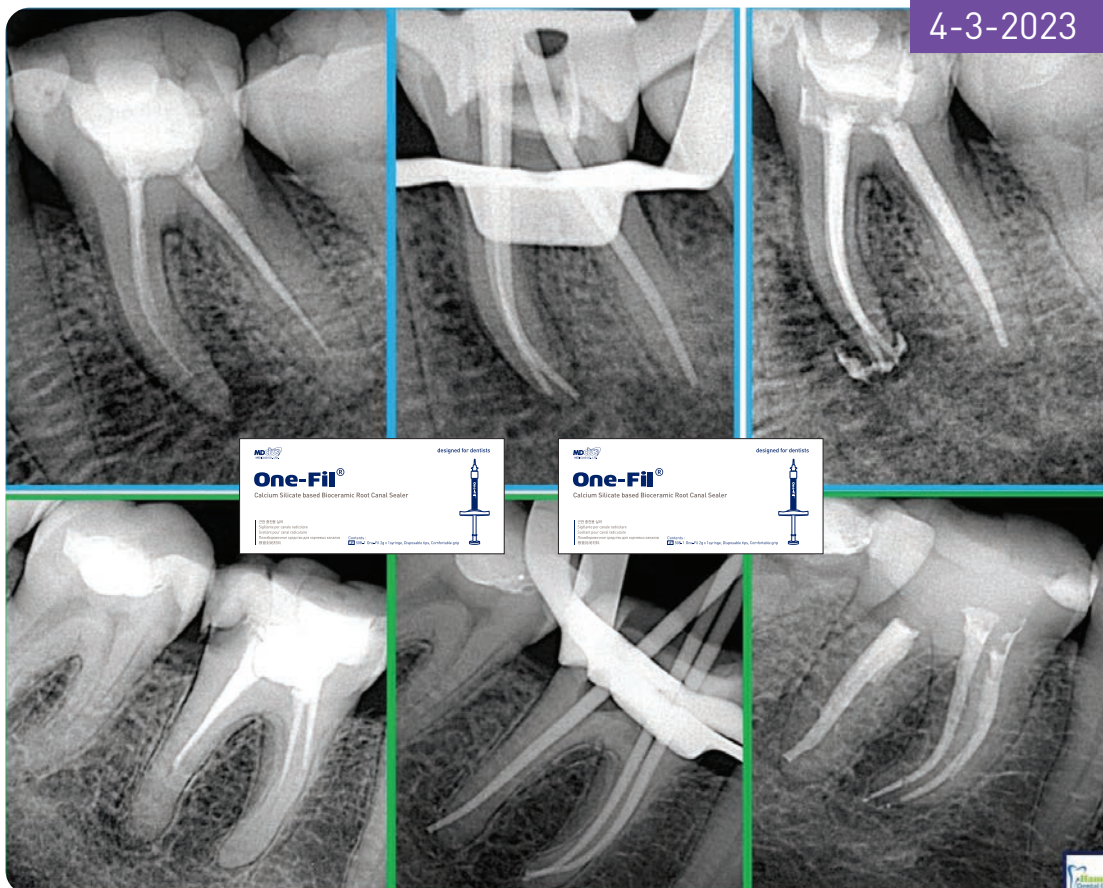

4-3-2023

2023

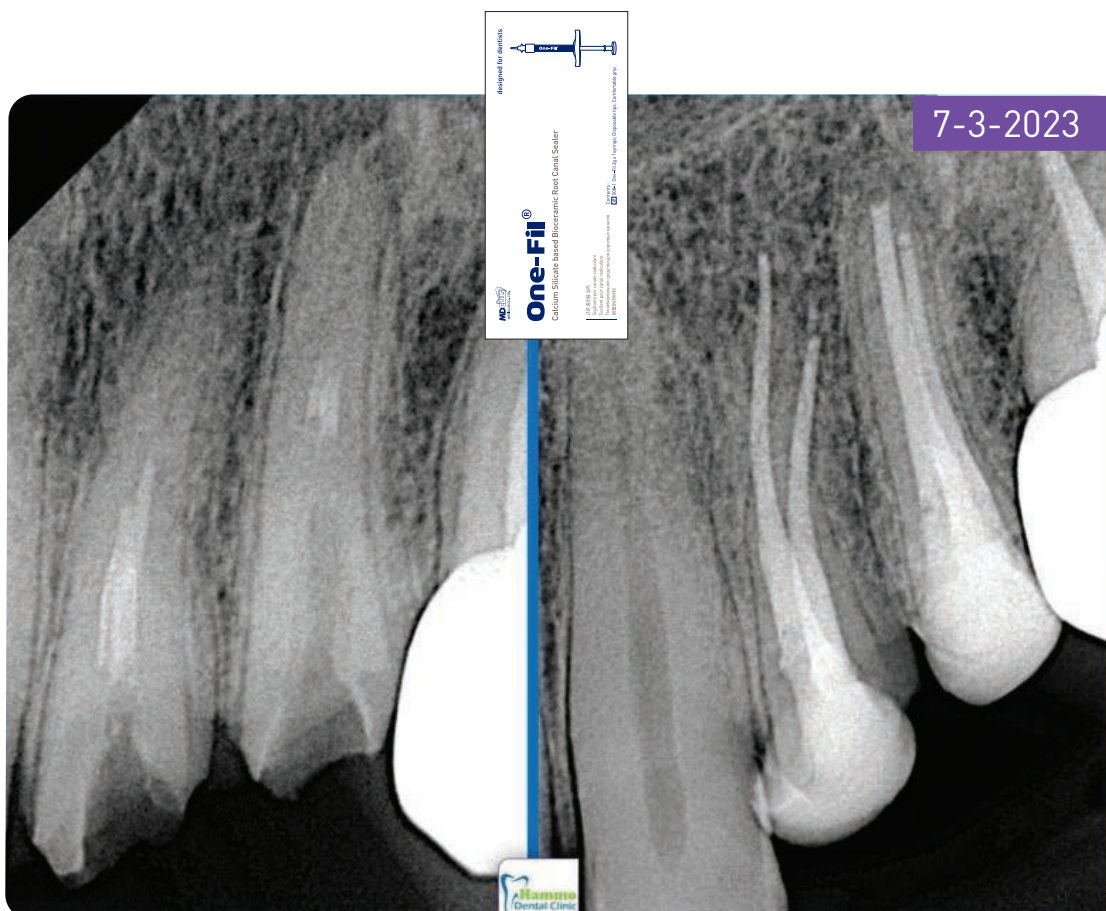

7-3-2023

2023



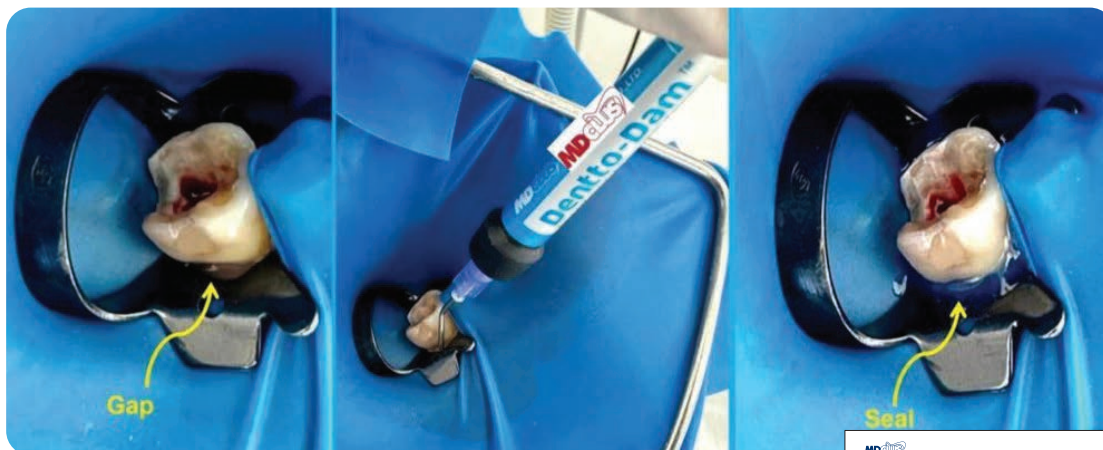

Light-cured rubber dam barrier



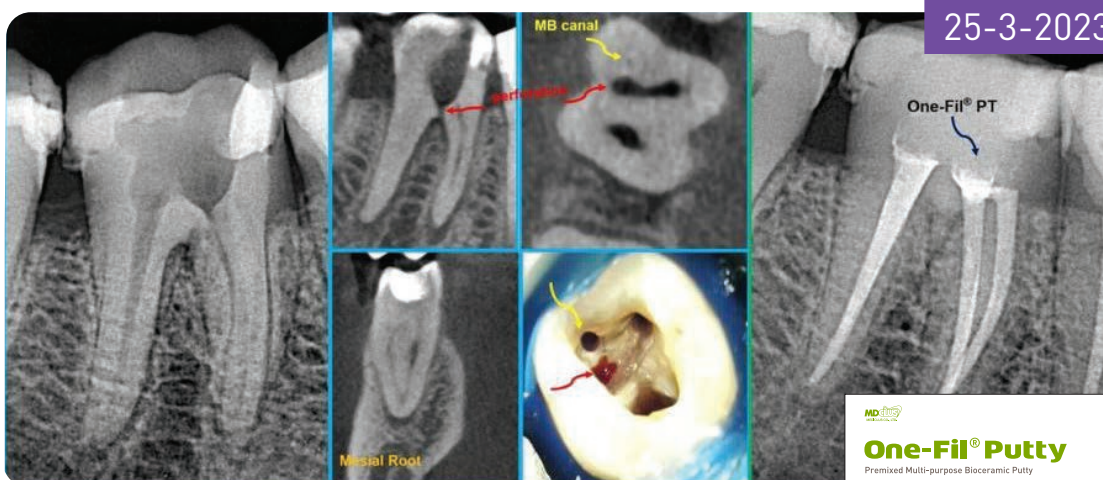

25-3-2023



2 challenges to solve

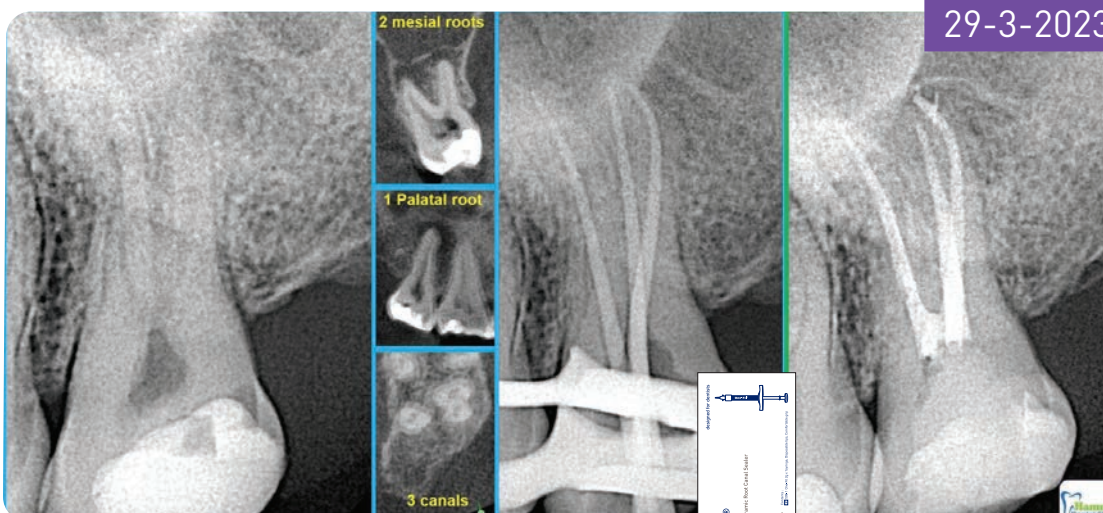

29-3-2023





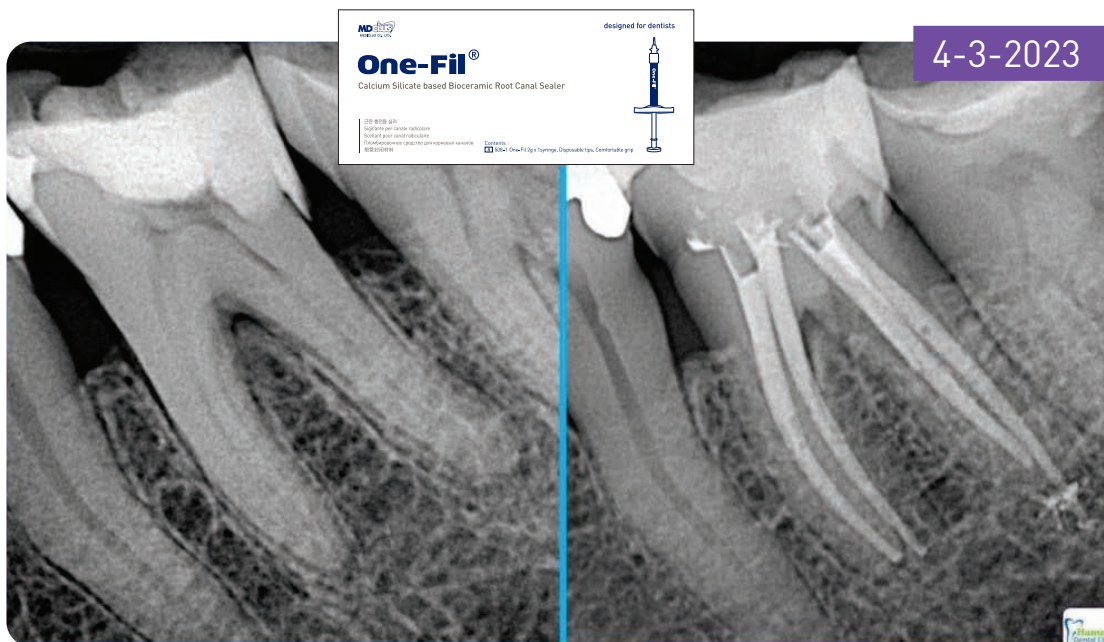

2023

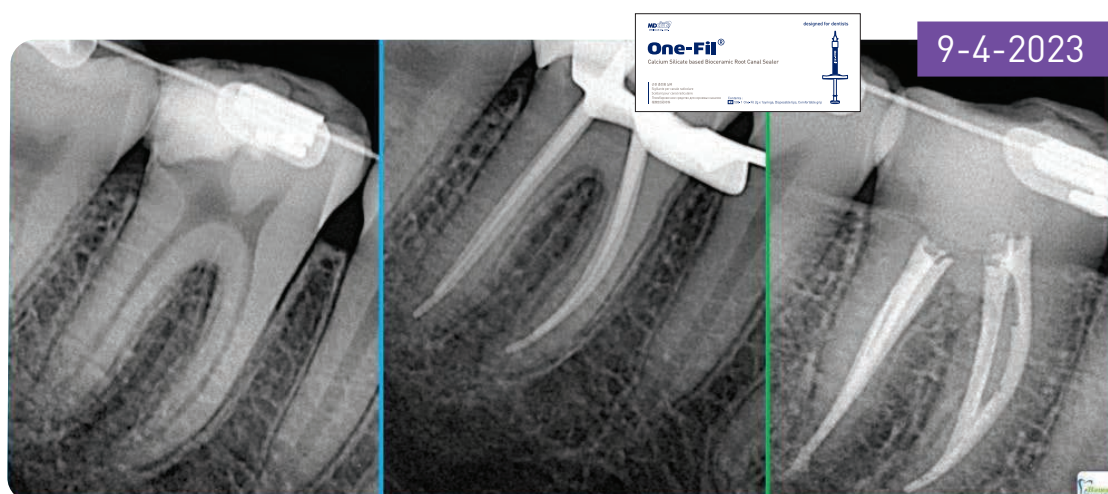

Hydraulic condensation with One-Fil®

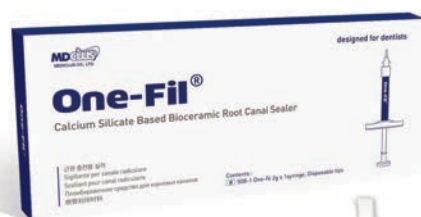

2023

10-4-2023



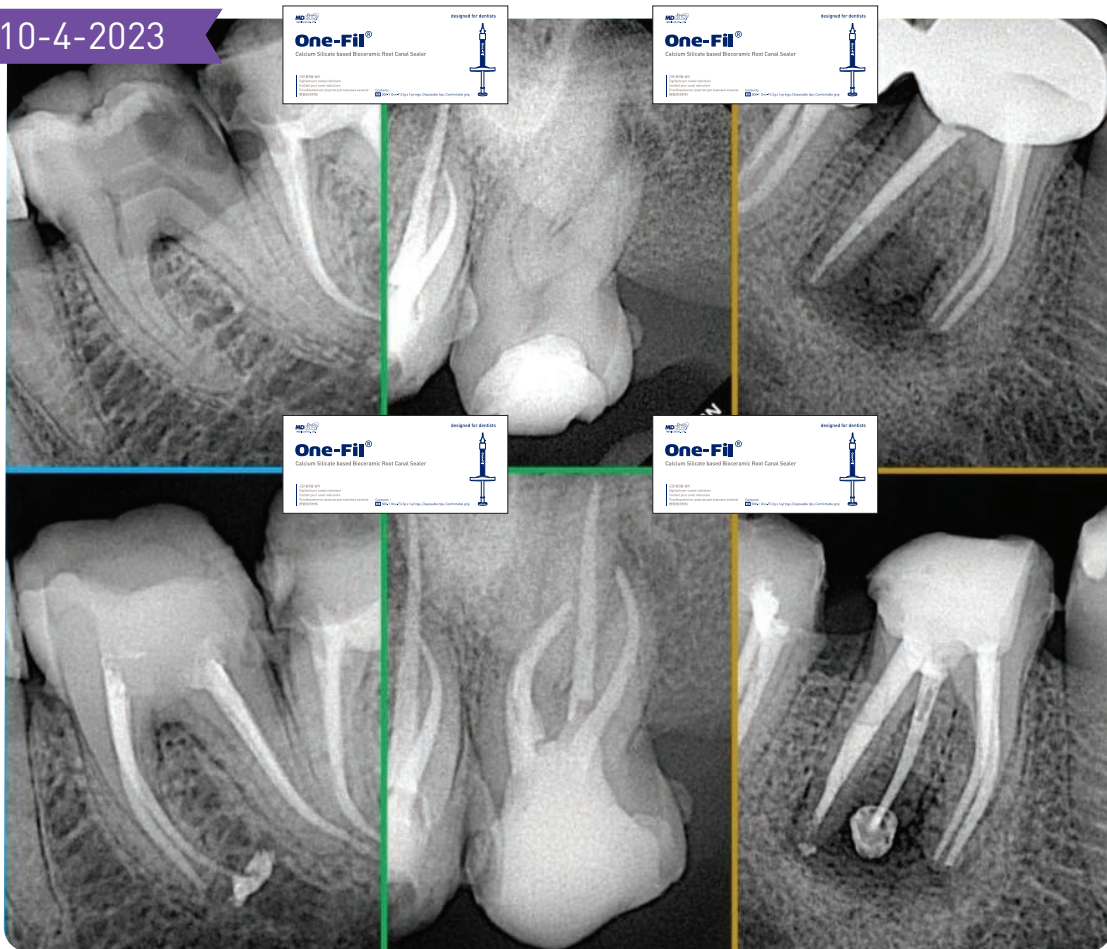

30-4-2023



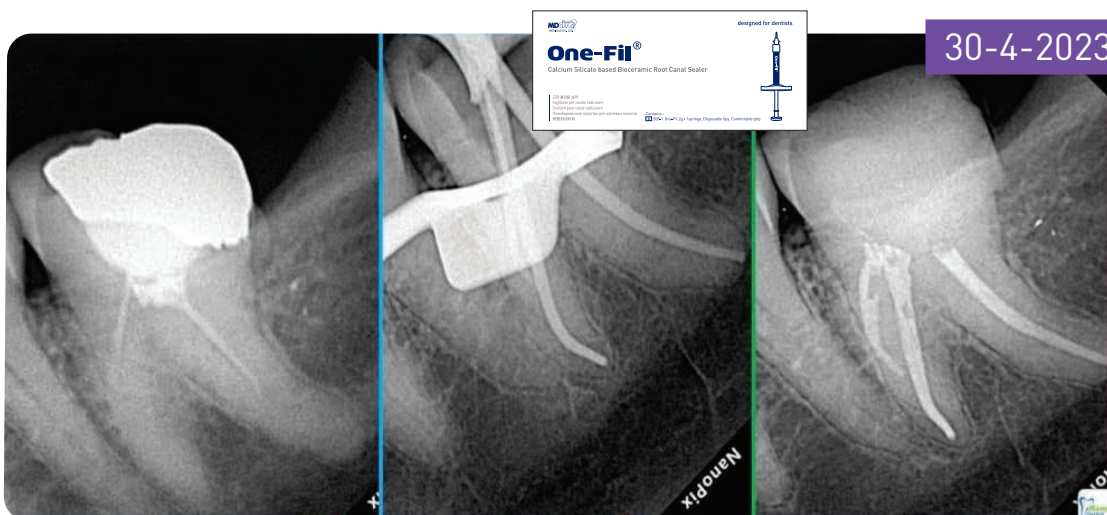

2023



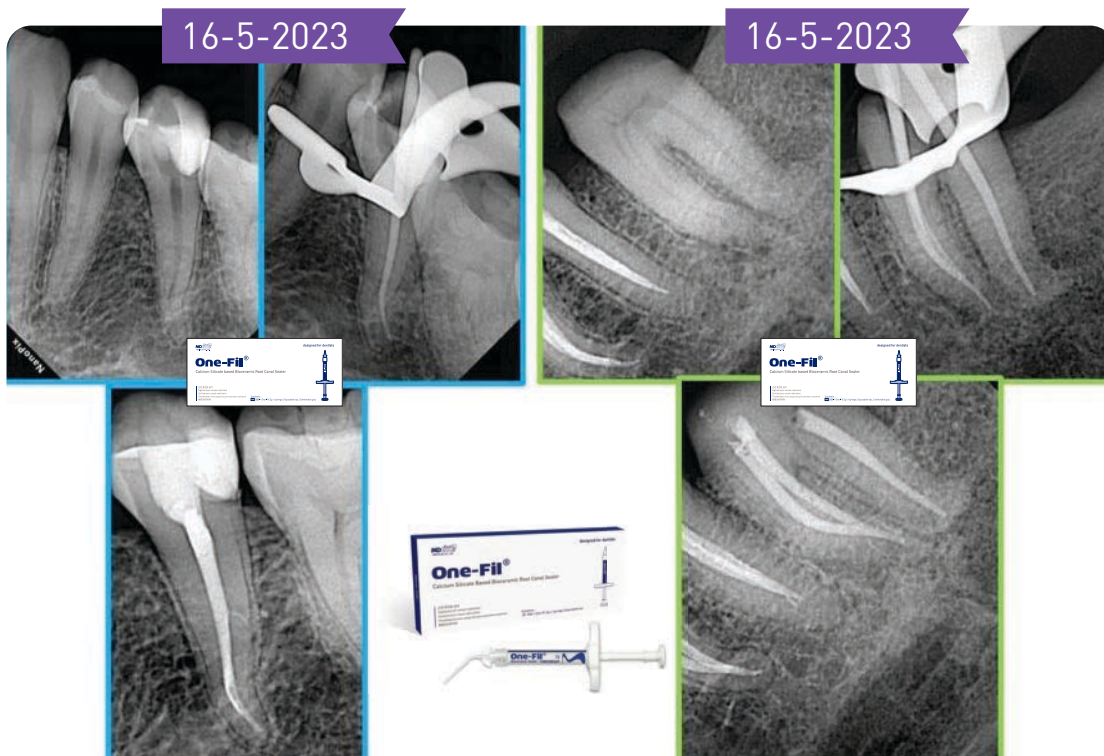

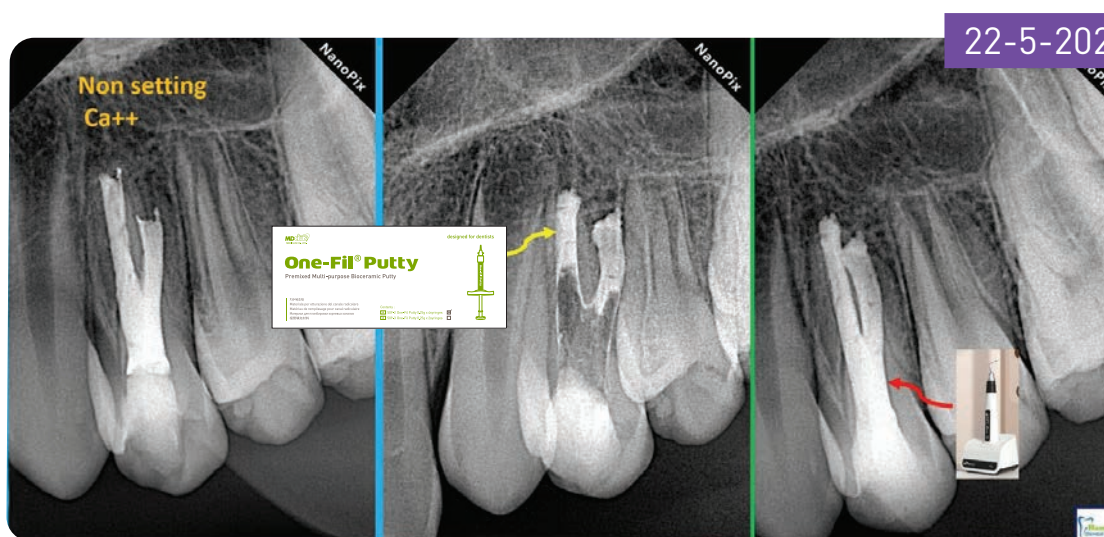

Apexification



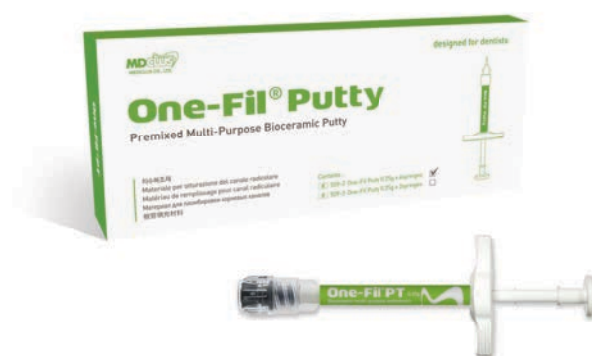

2023



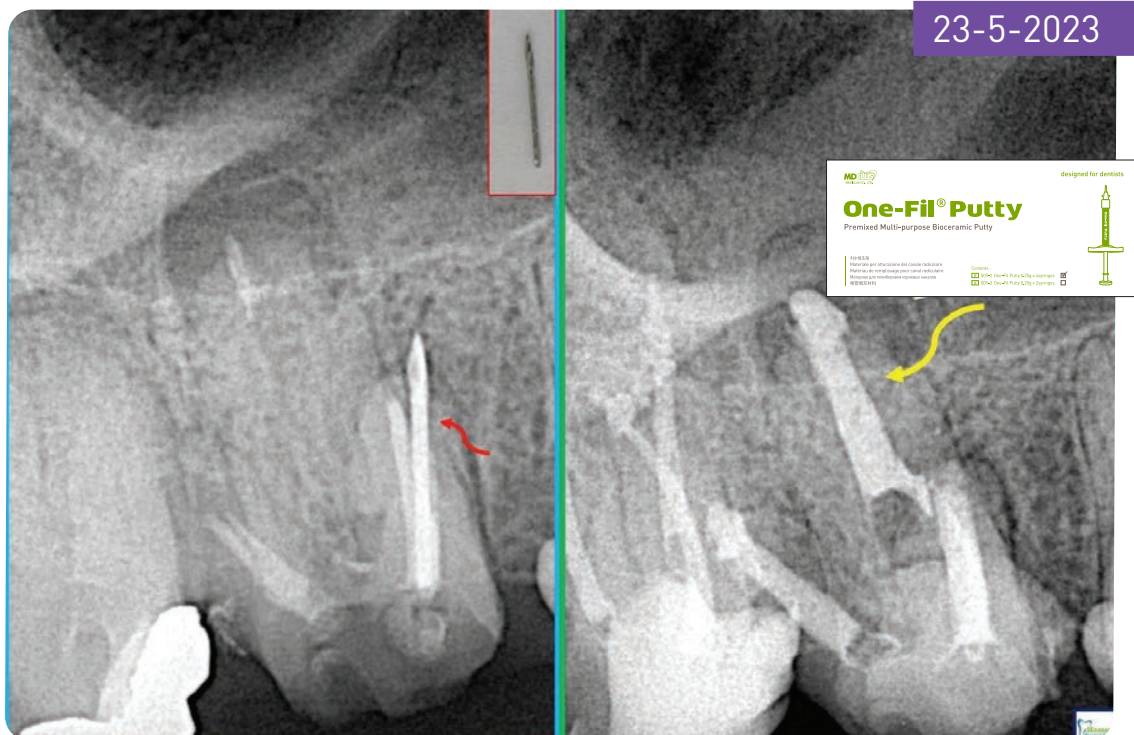

Wide Apex : One-Fil® Putty

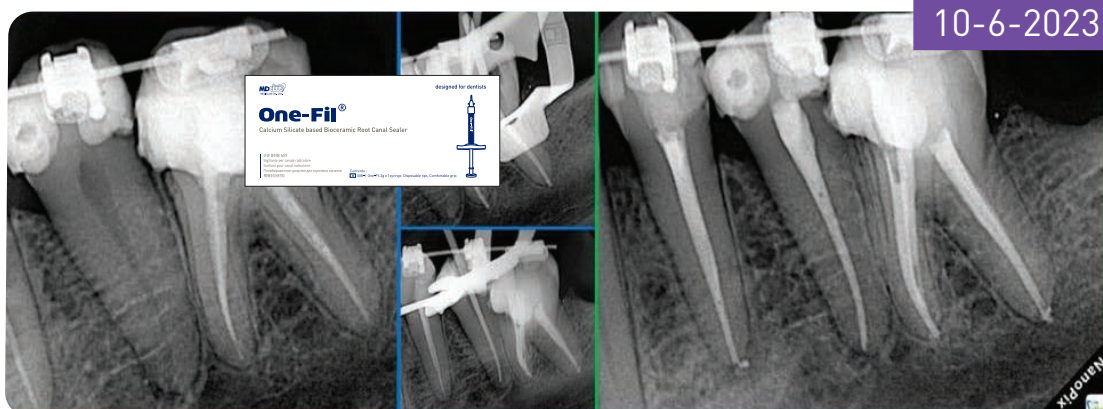

Cold Hydraulic obturation with One-Fil®



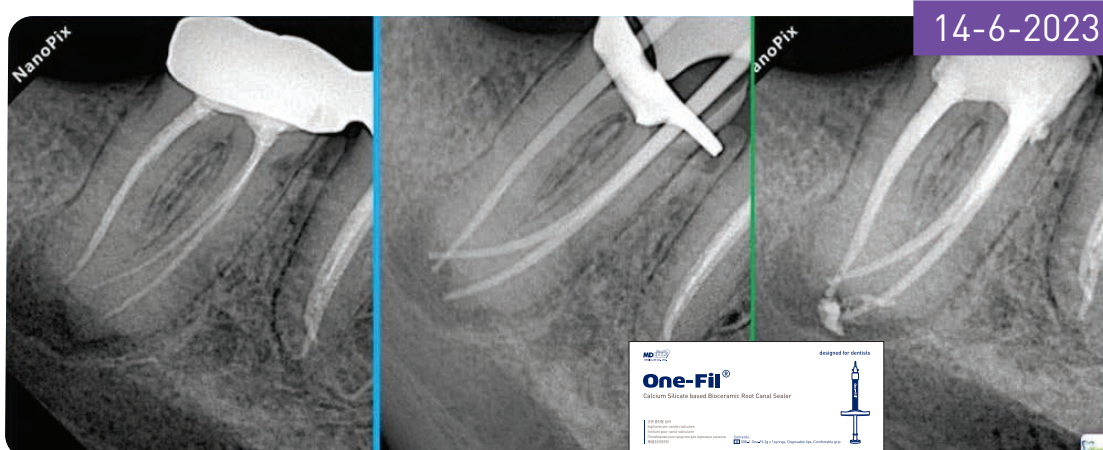

One-Fil® has antimicrobial effect

2023

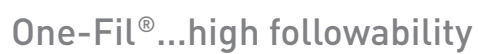

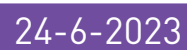

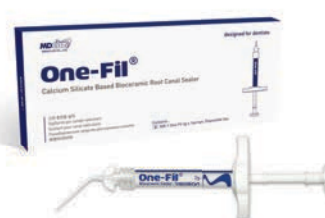

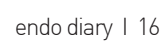

2023

After
2 years

25-9-2021

2-7-2023



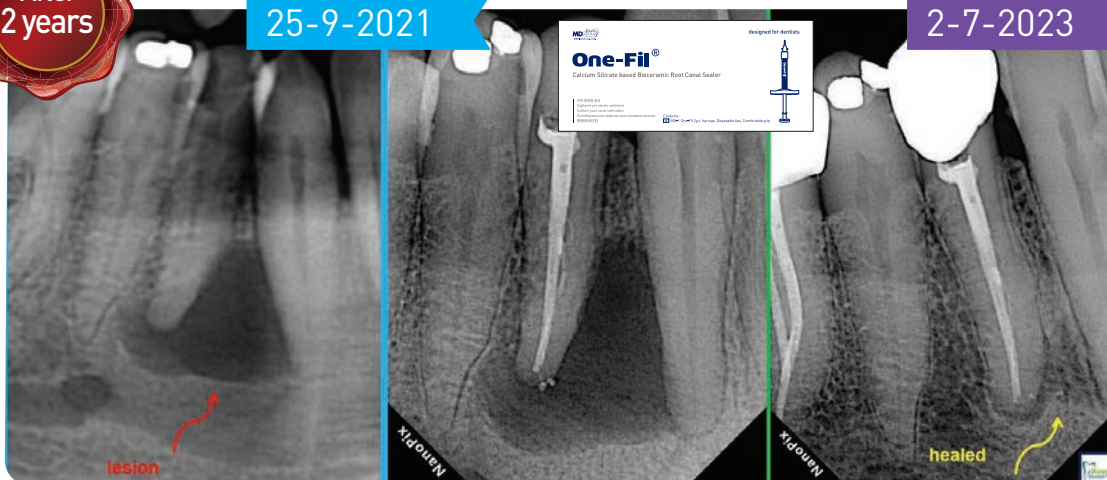

12-7-2023



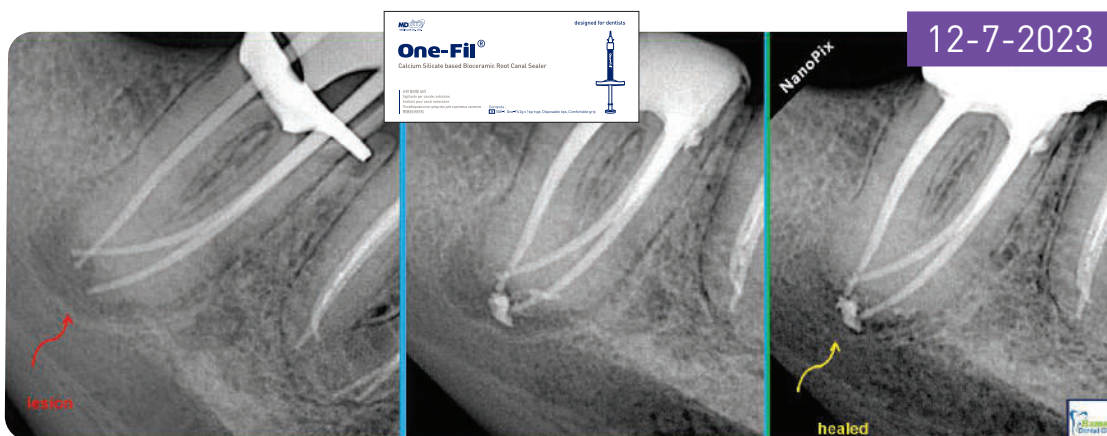

16-7-2023





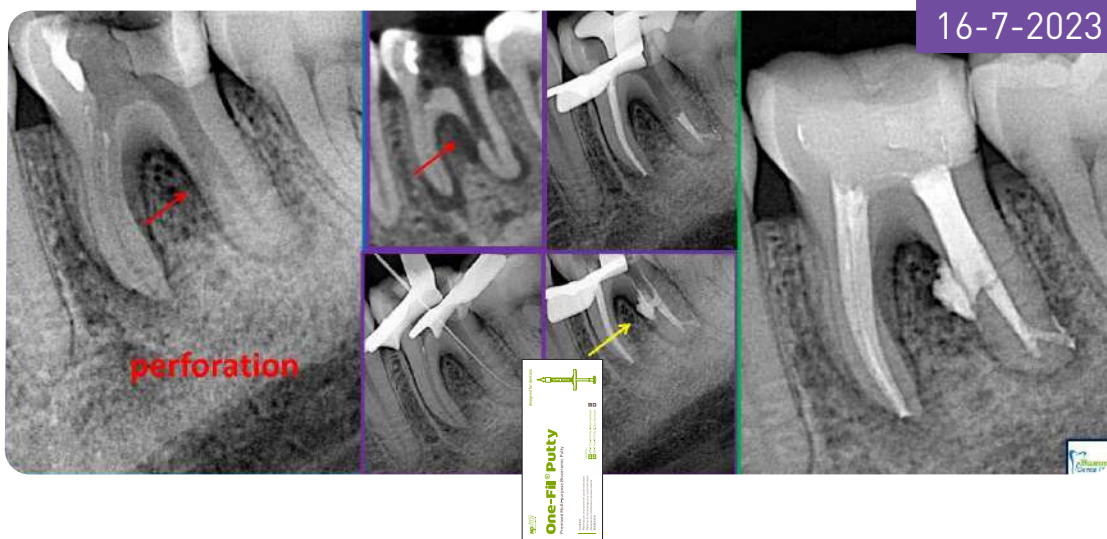

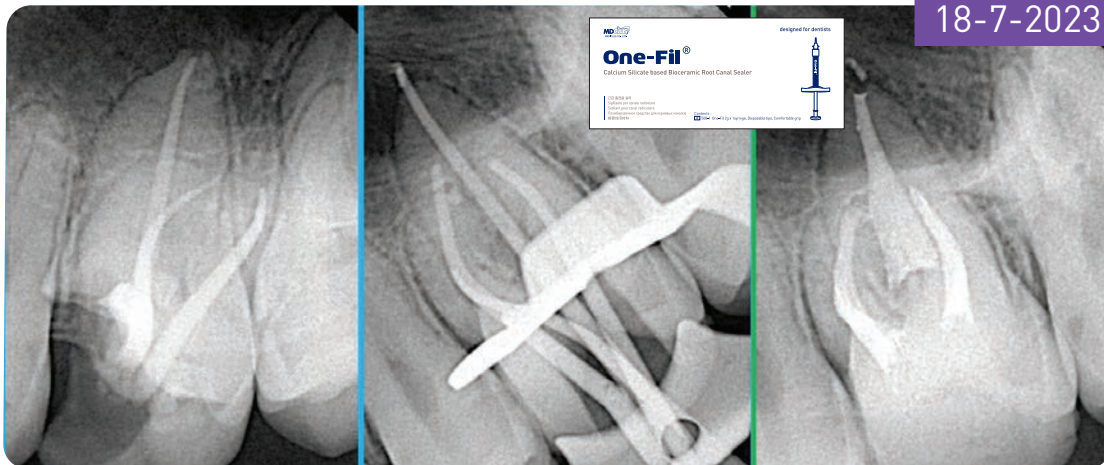

2023

Warm Hydraulic obturation with One-Fil®



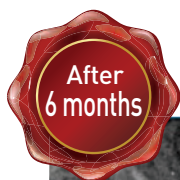

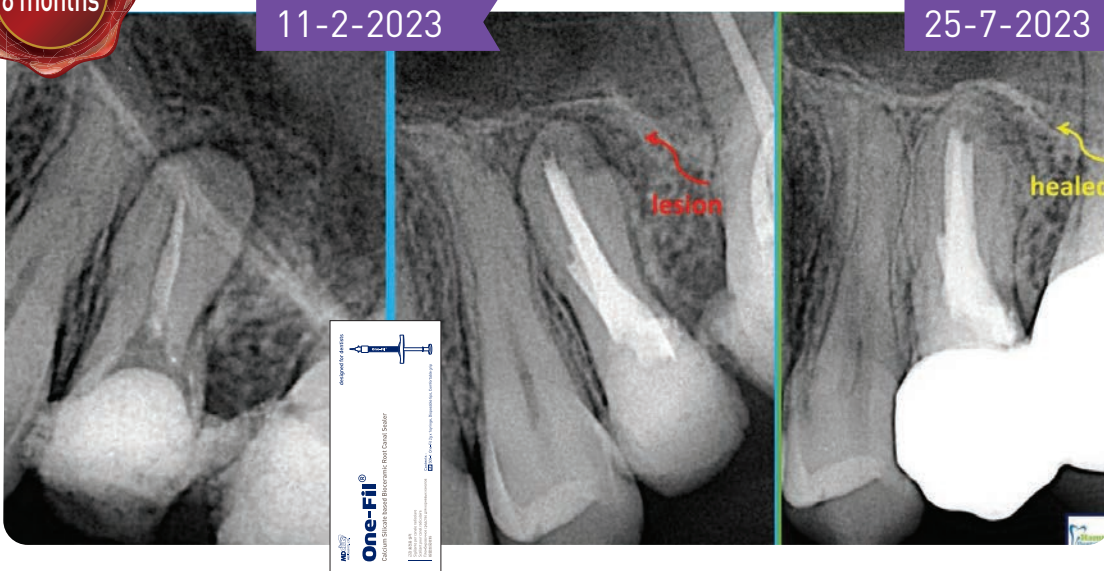

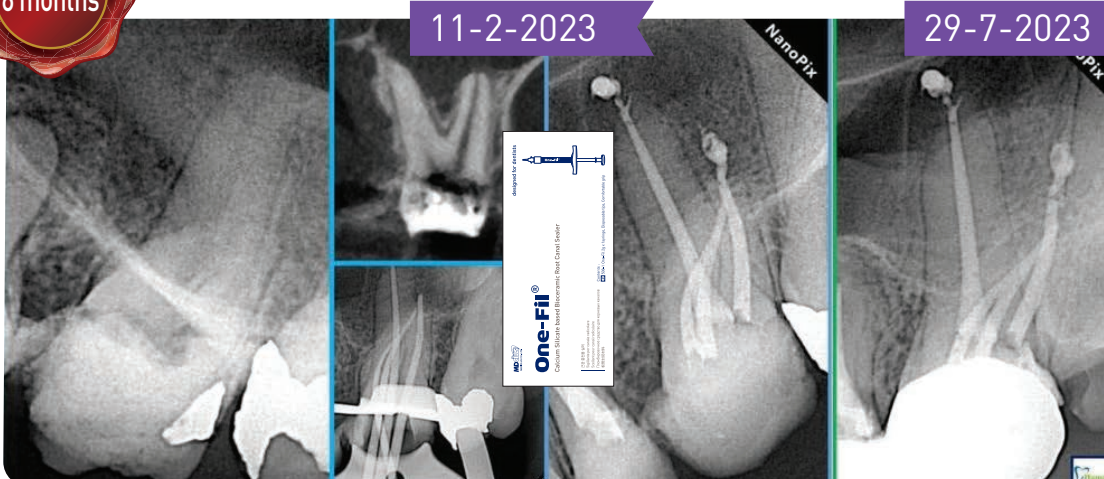

2023



30-7-2023



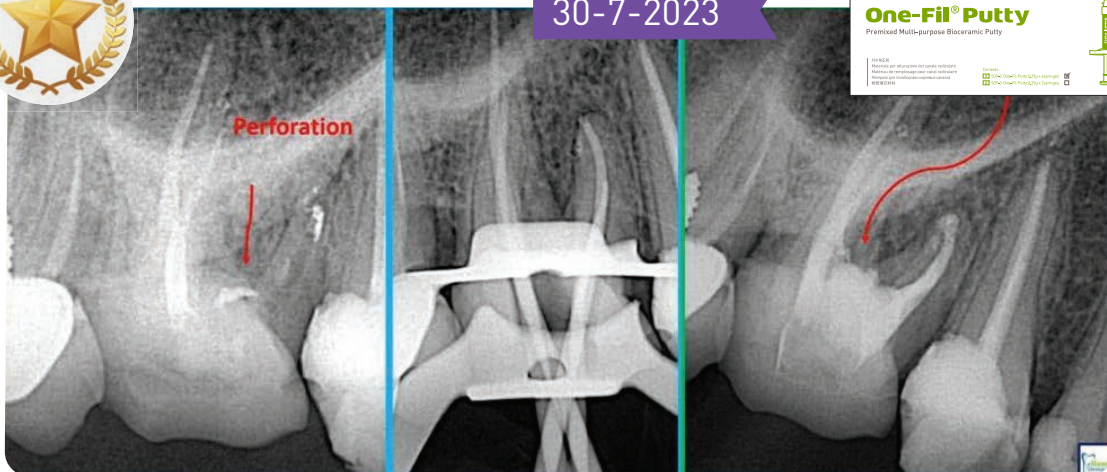

Perforation Repair

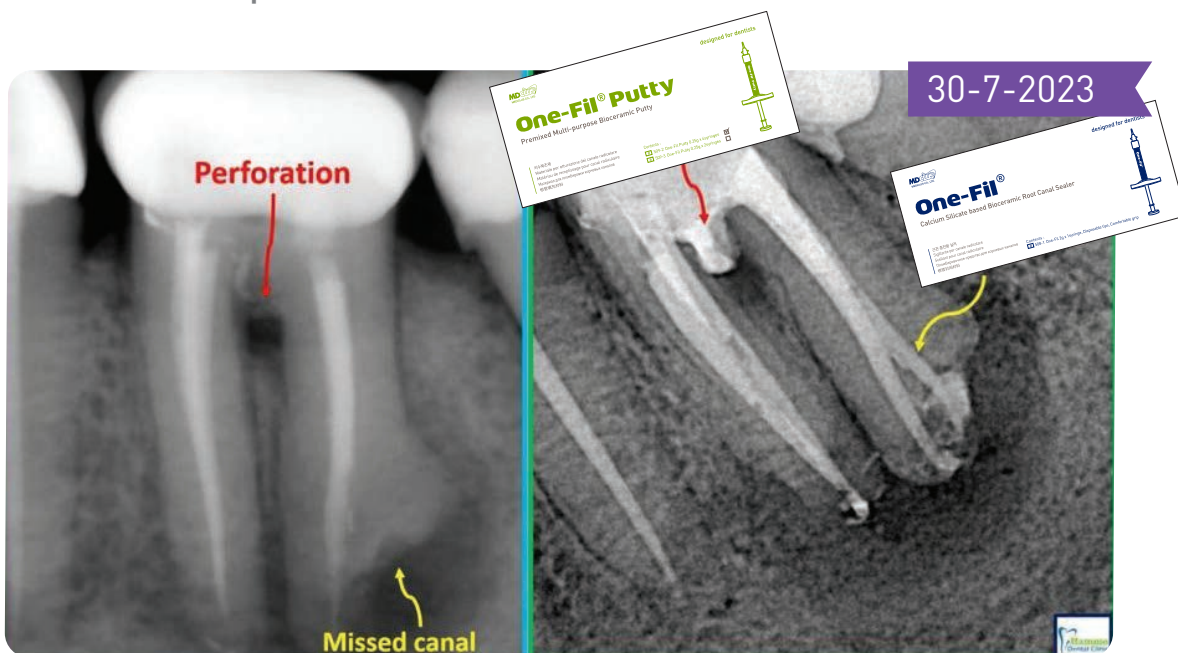

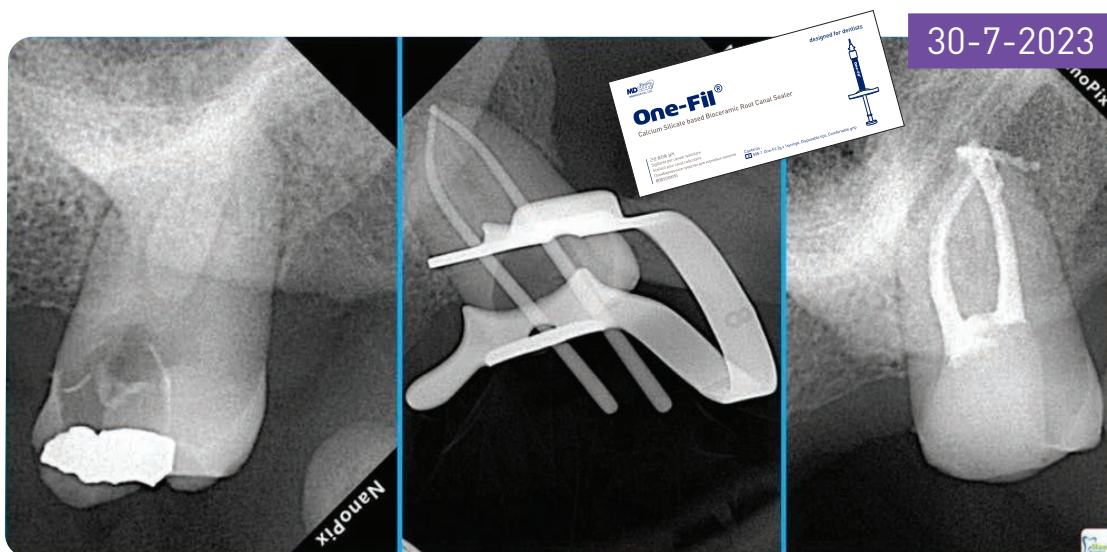

2023



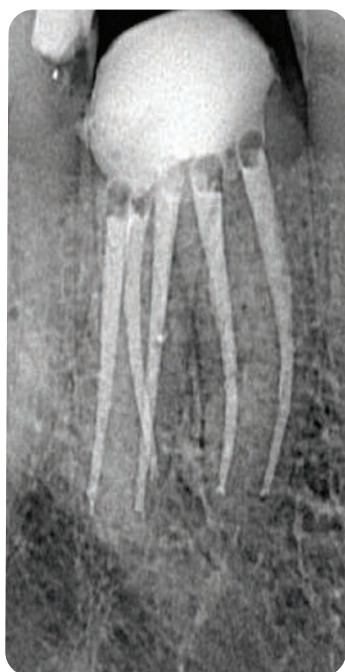

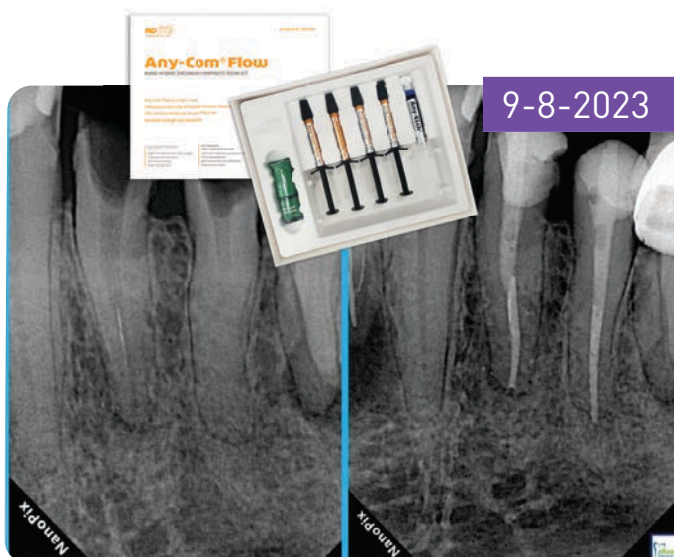

9-8-2023

Restoratives with Any-Com Flow
(Zirconium composite resin)



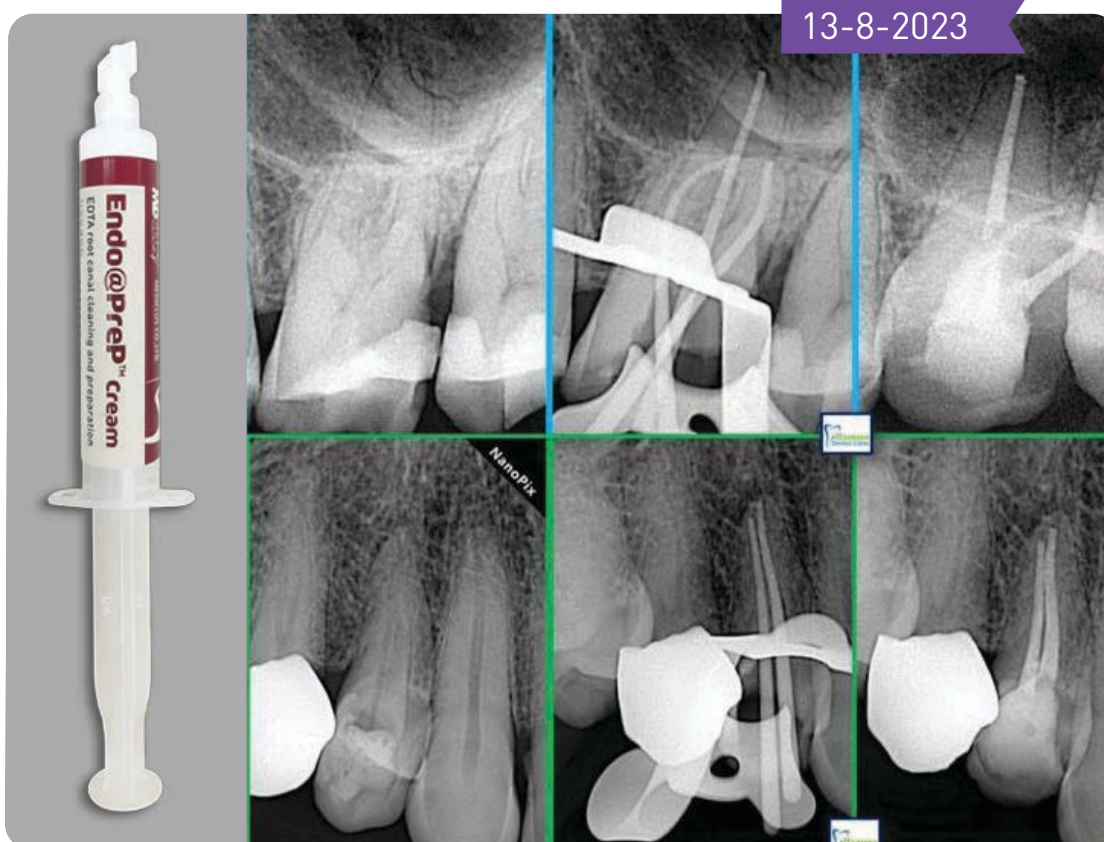

13-8-2023

Irrigation with Endo@PreP™ Cream

2023



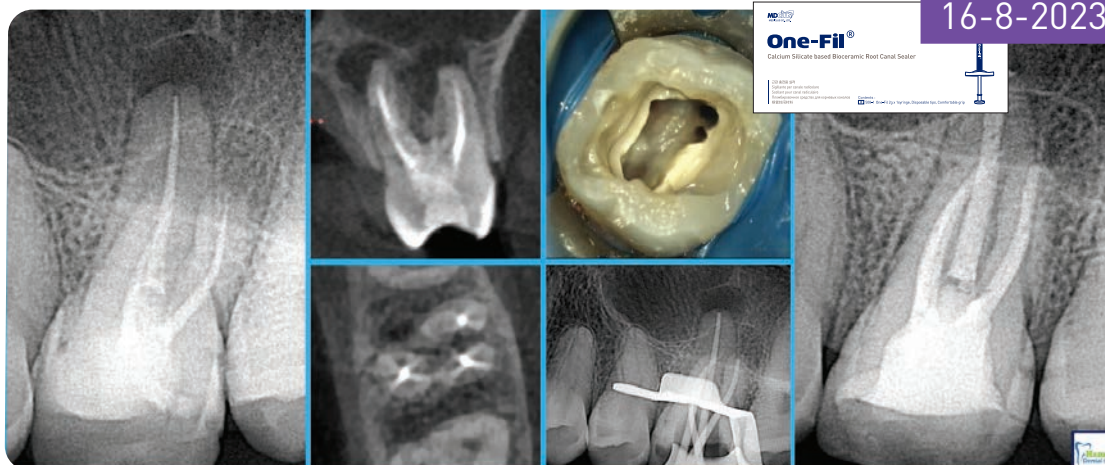

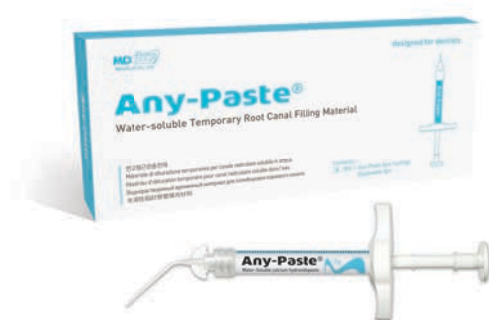

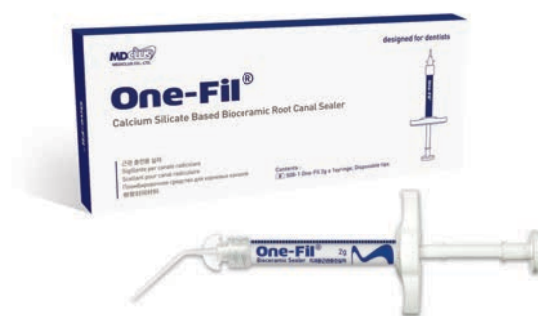

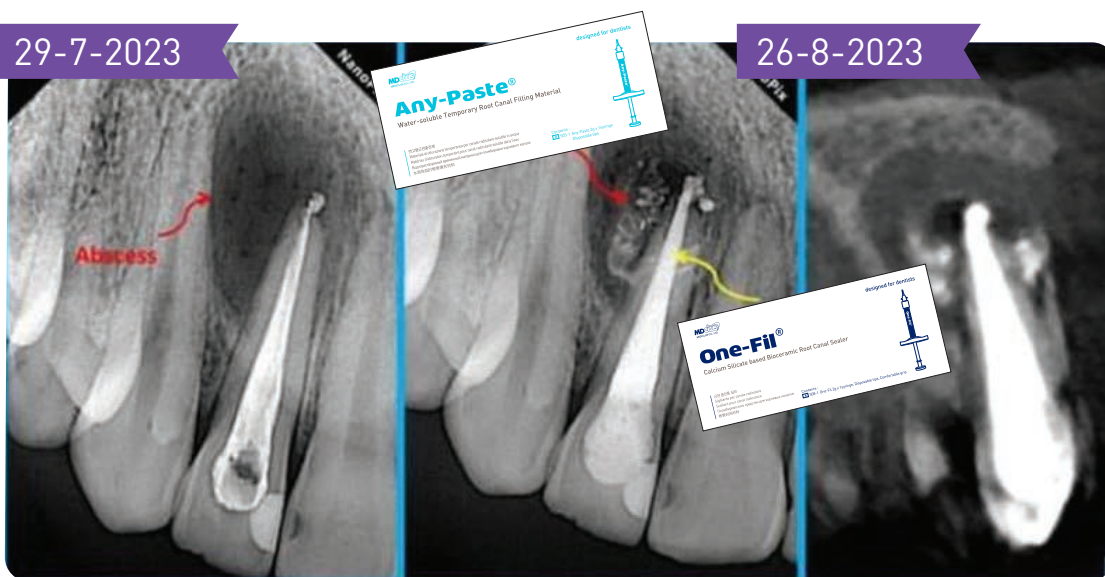

4 visit to get a dry canal

14-2-2023



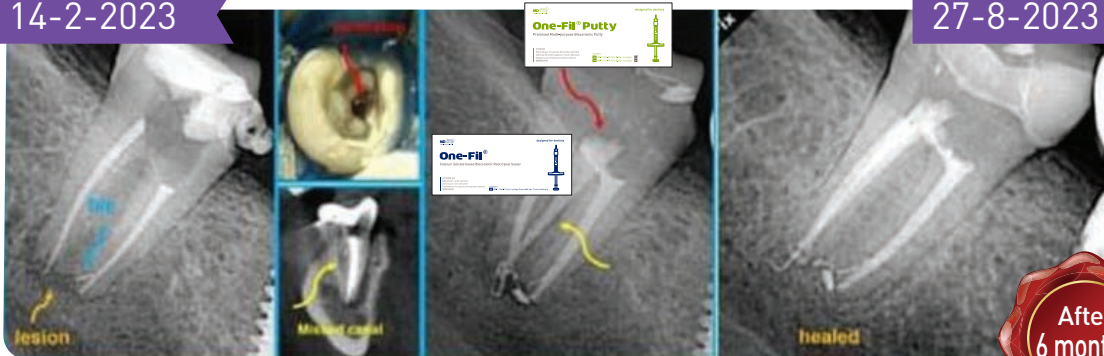

27-8-2023

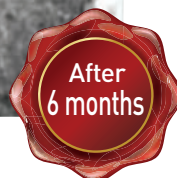

2023



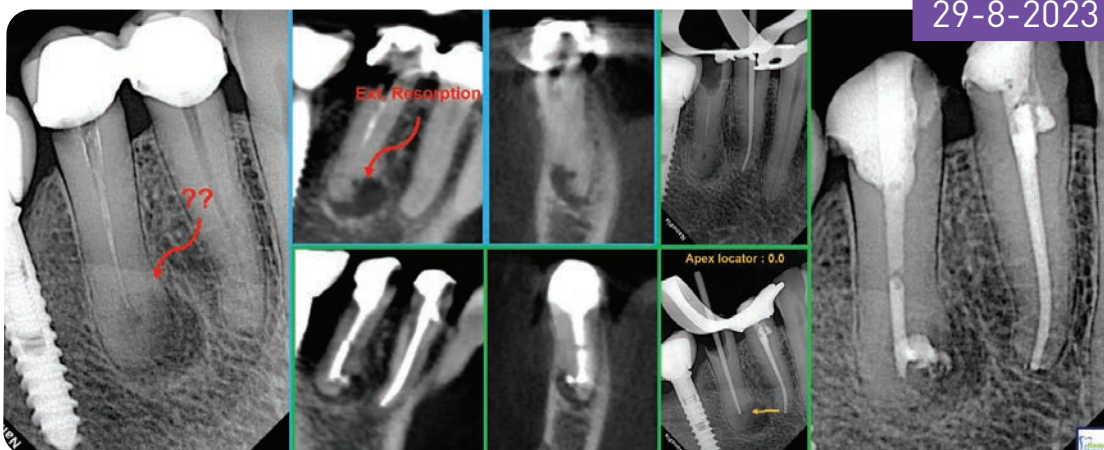

29-8-2023

External Resorption

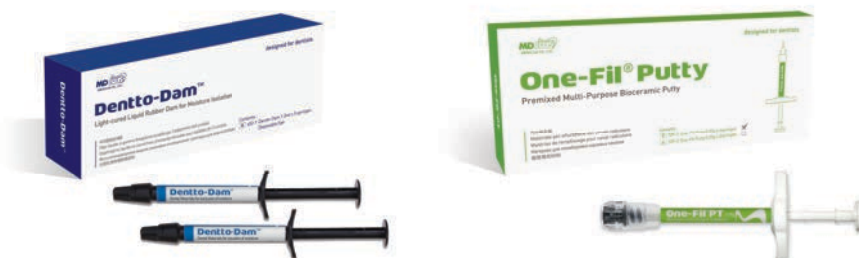

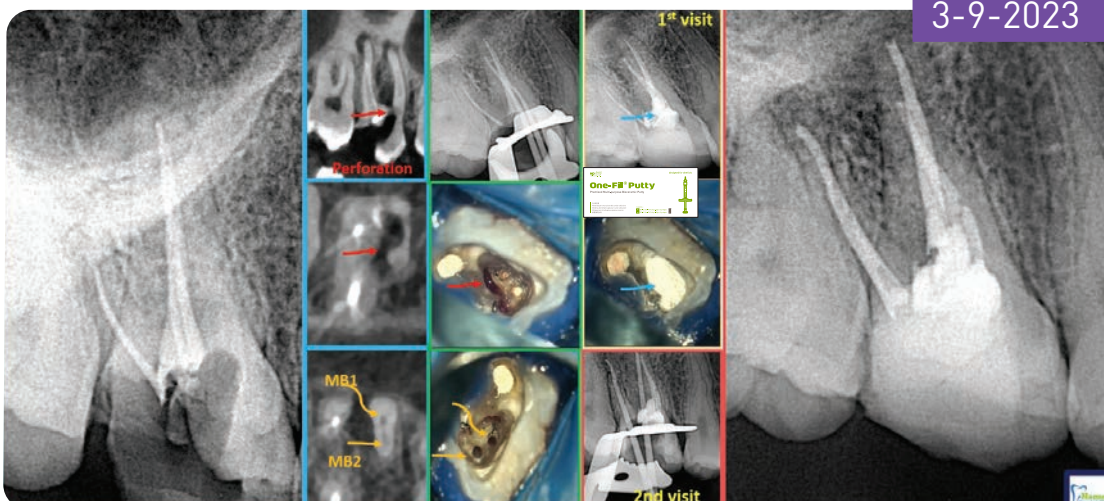

3-9-2023

Seal perforation first

2023

4-9-2023



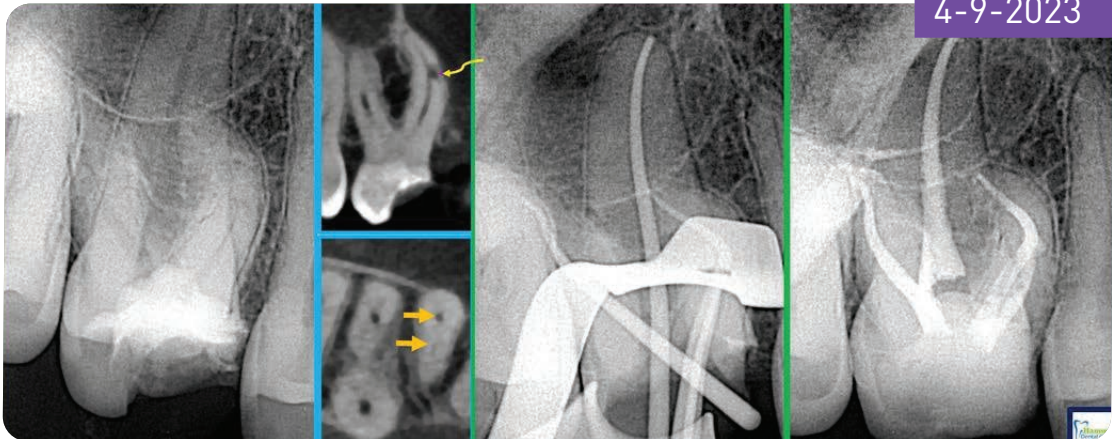

Un expected resorption

11-9-2023





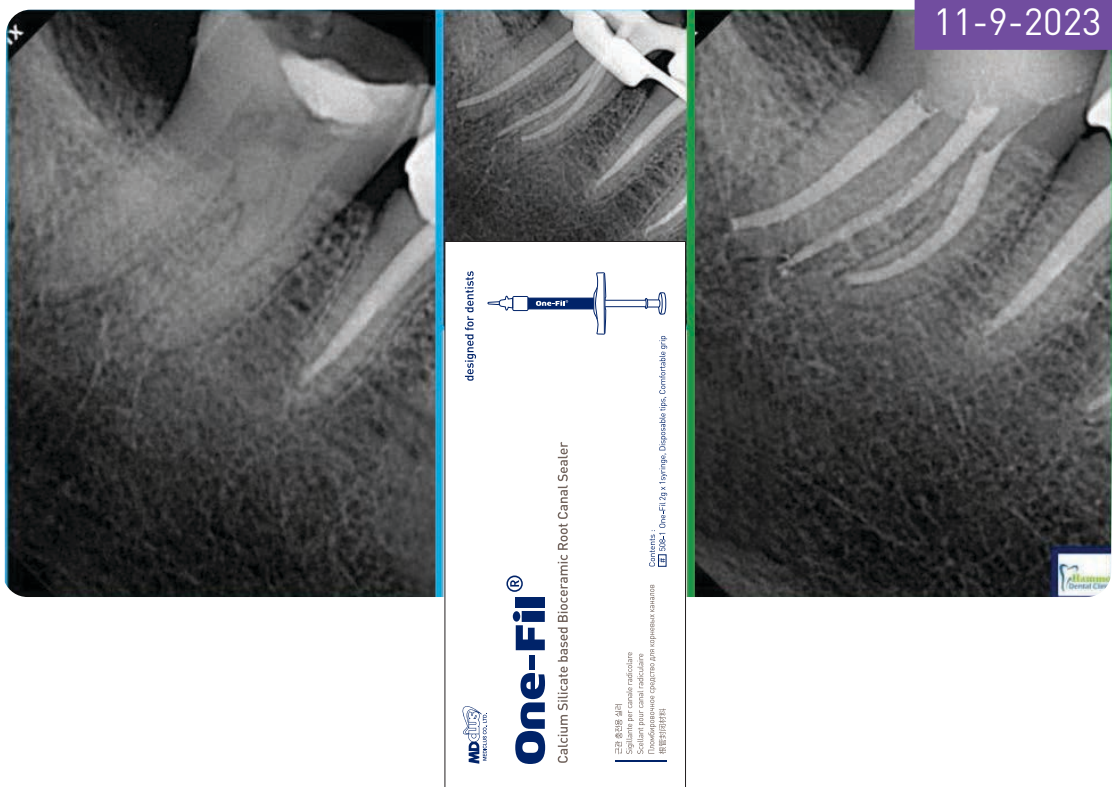

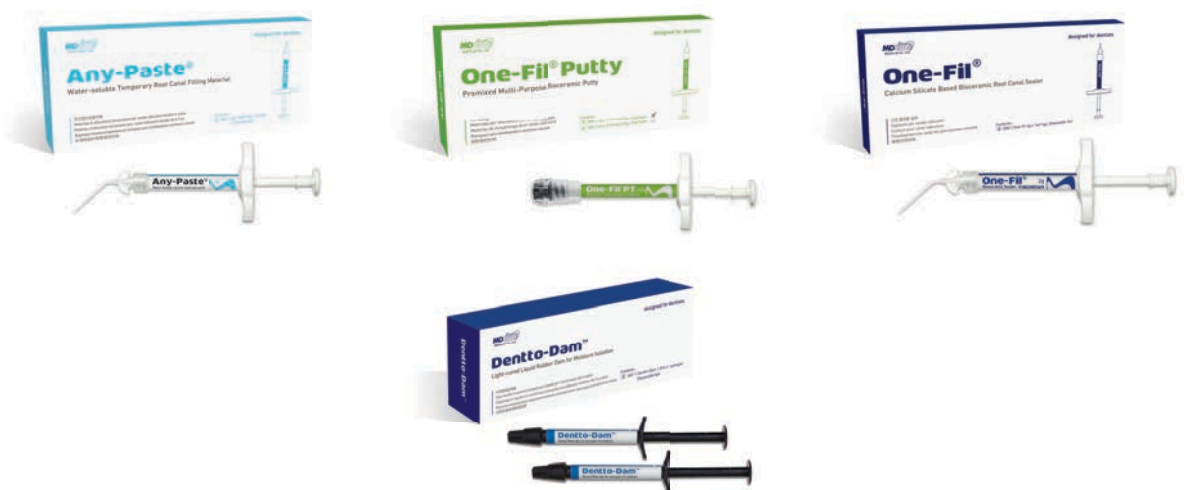

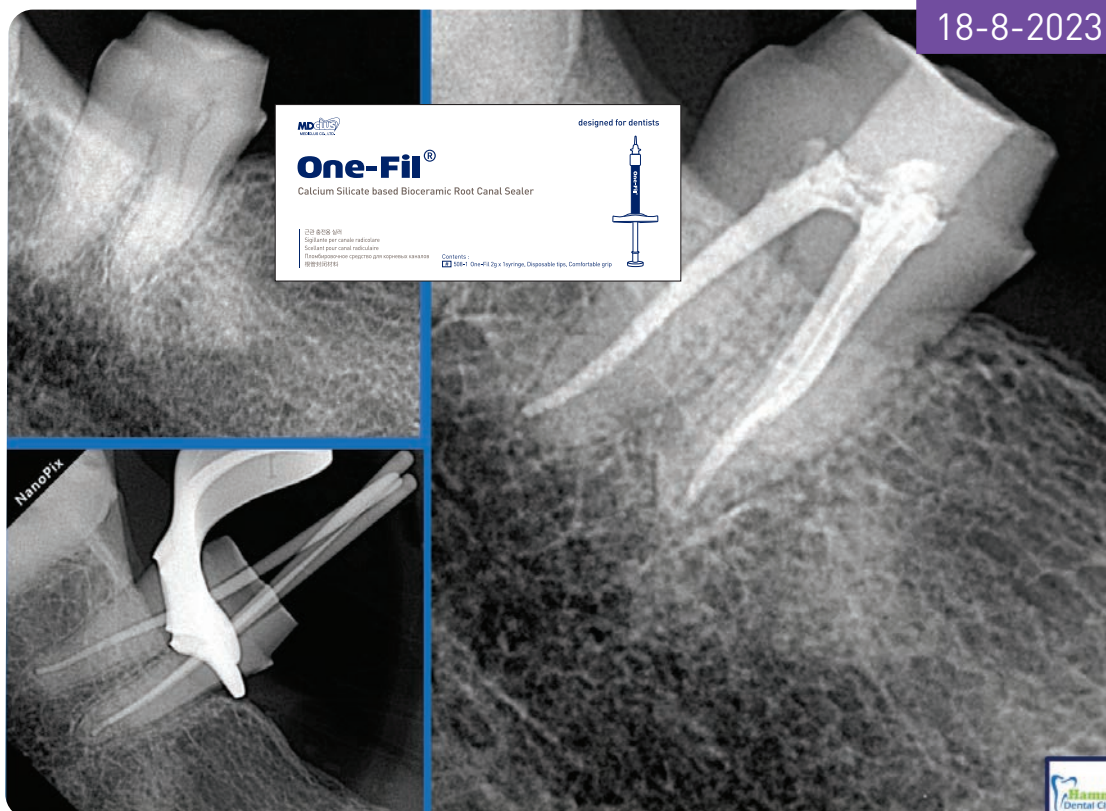

18-8-2023

2023



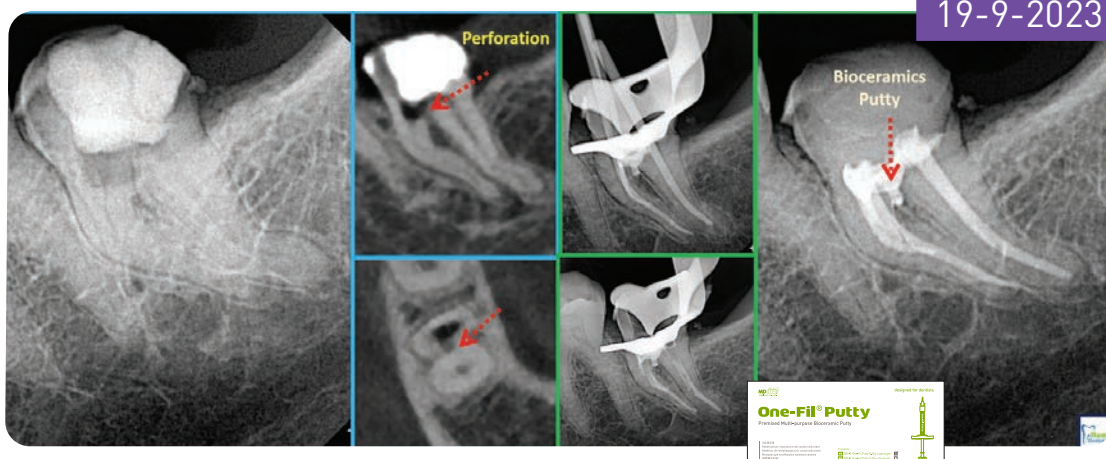

19-9-2023



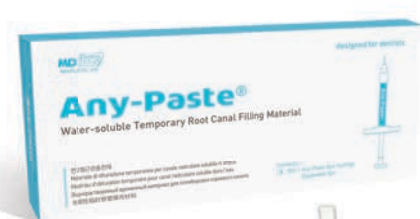

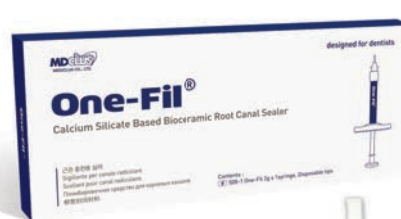

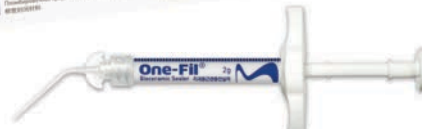

2023



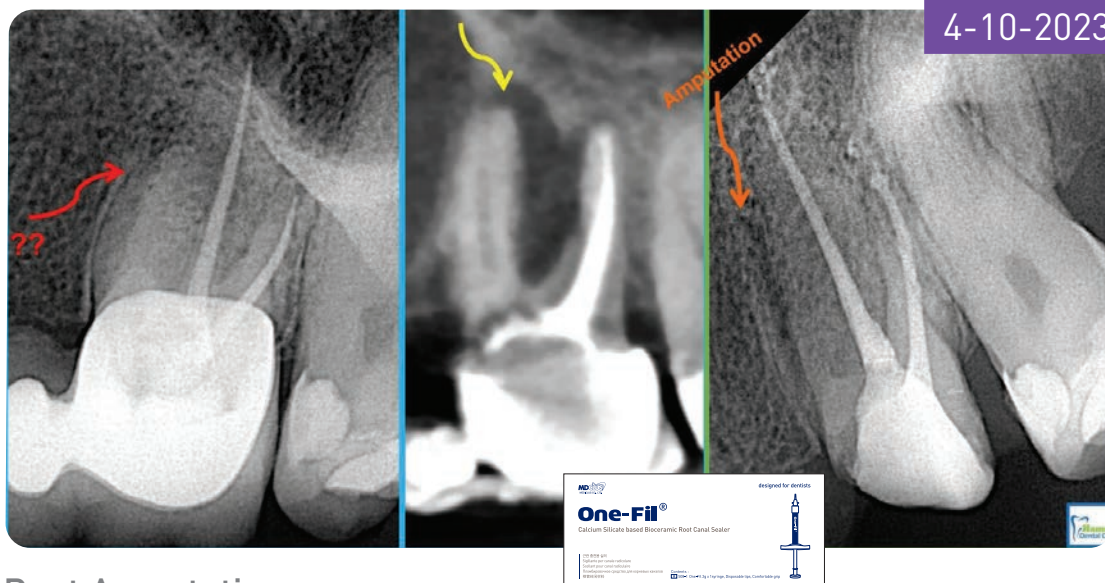

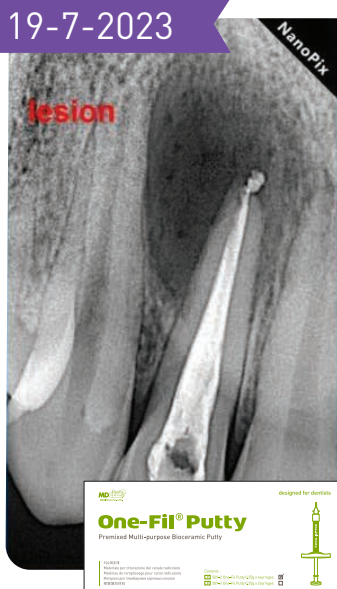

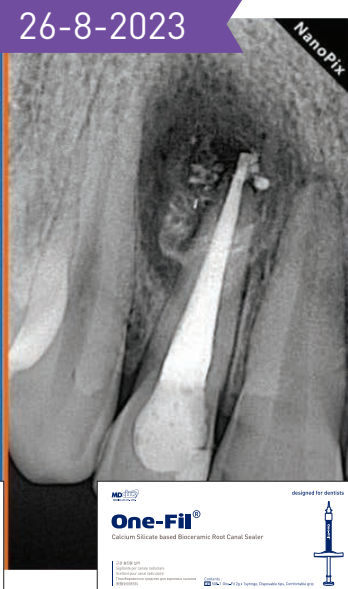

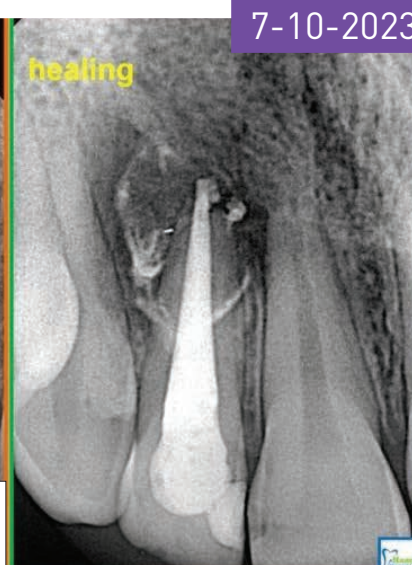

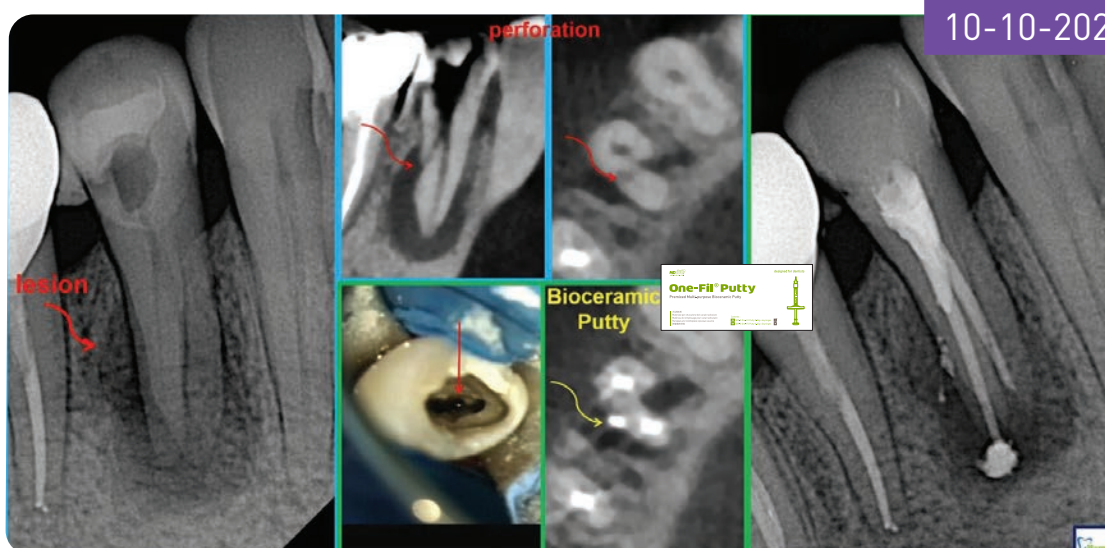

Unexpected perforation!!

2023

24-10-2023

1-11-2023

2023





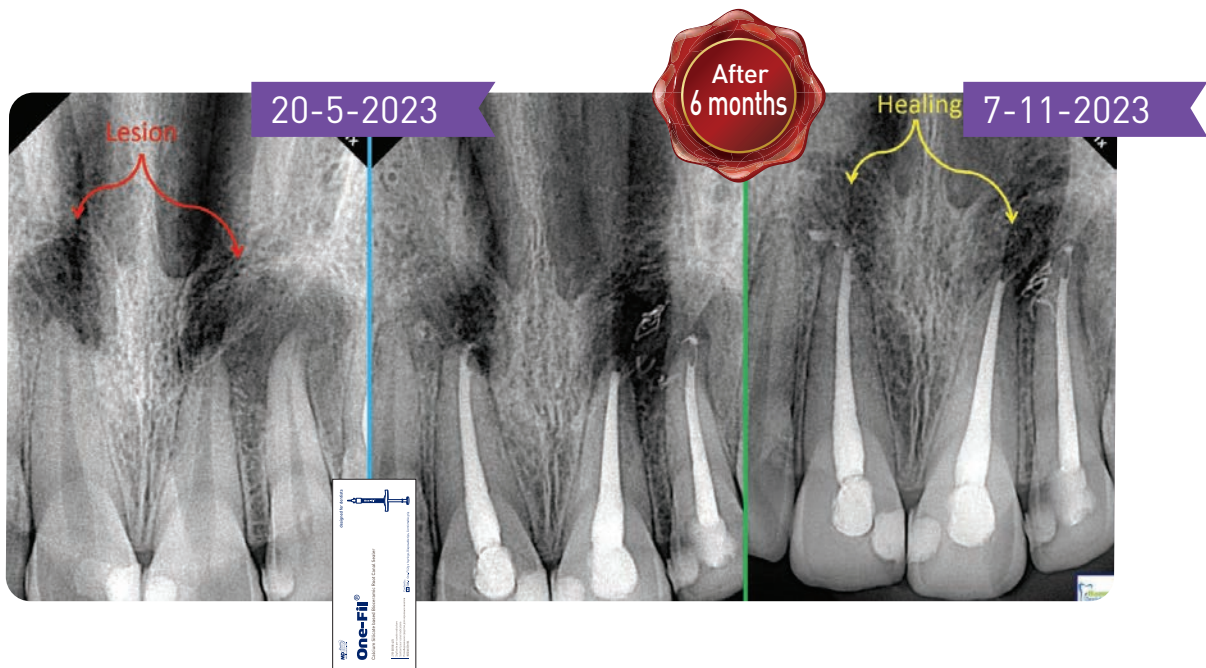

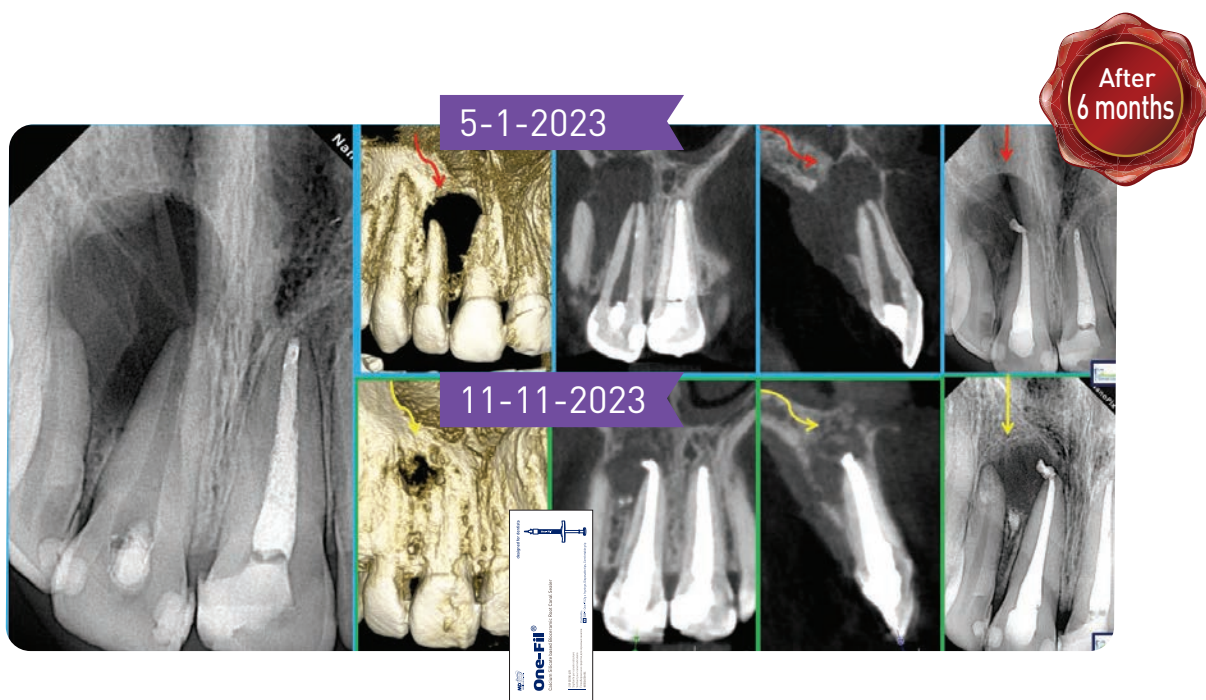

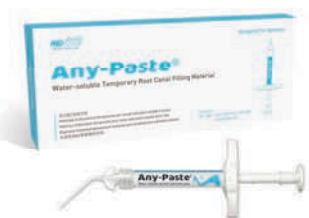

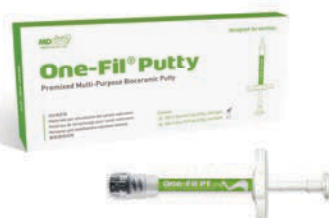

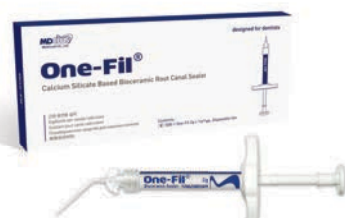

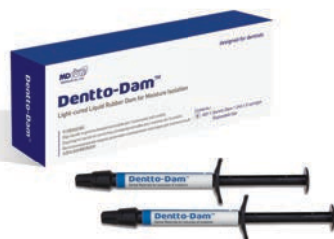

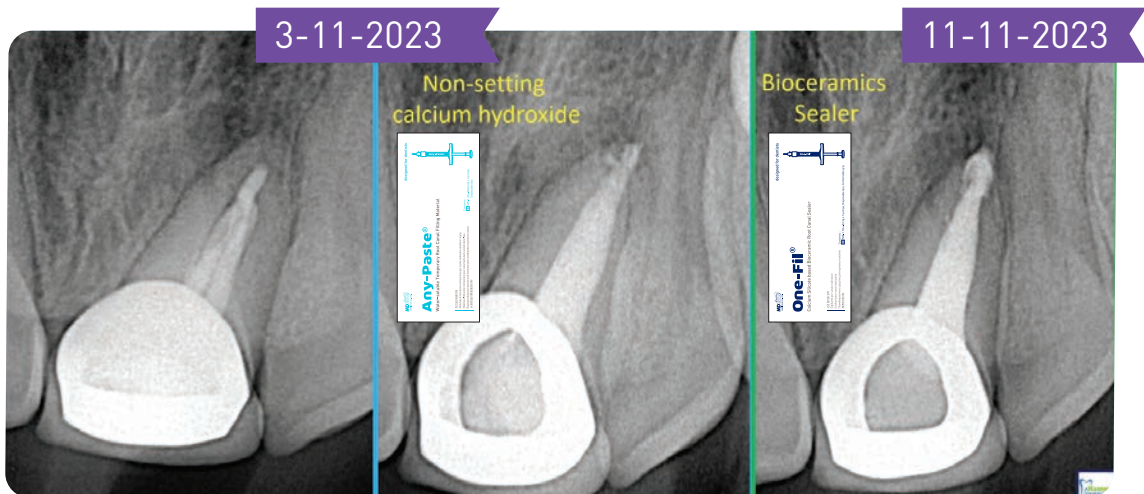

2023



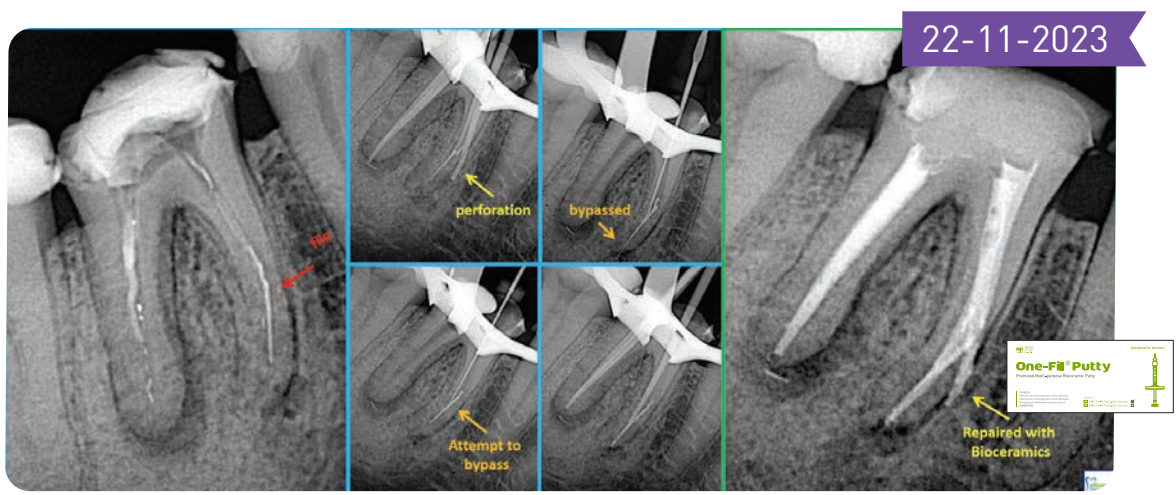

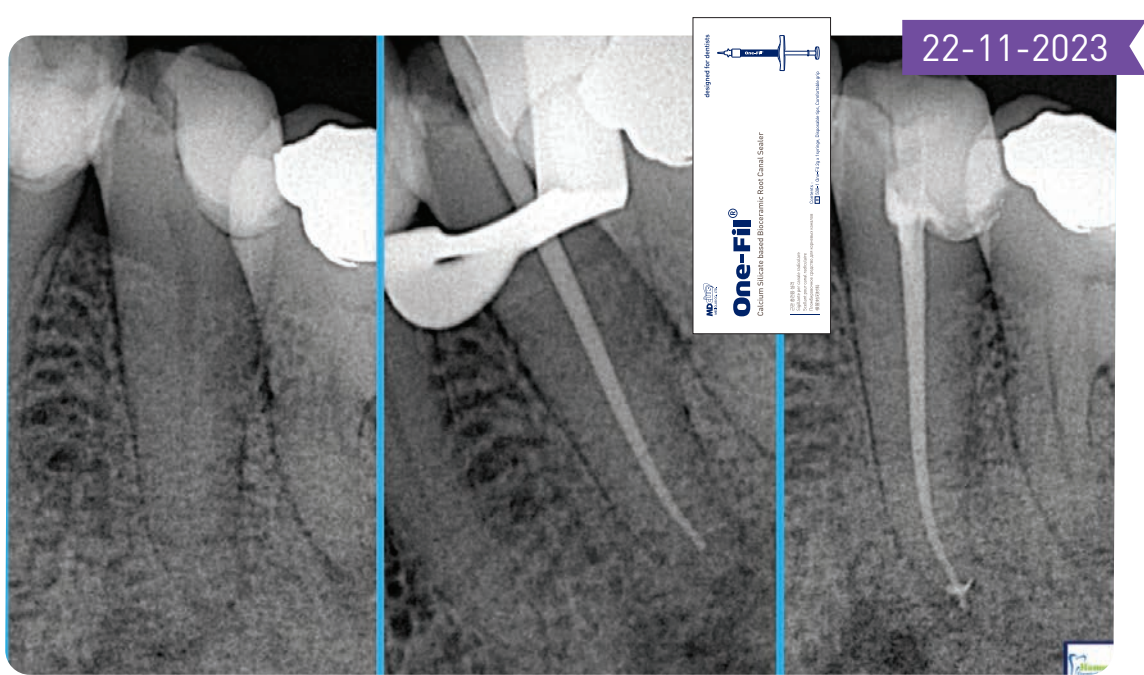

2023



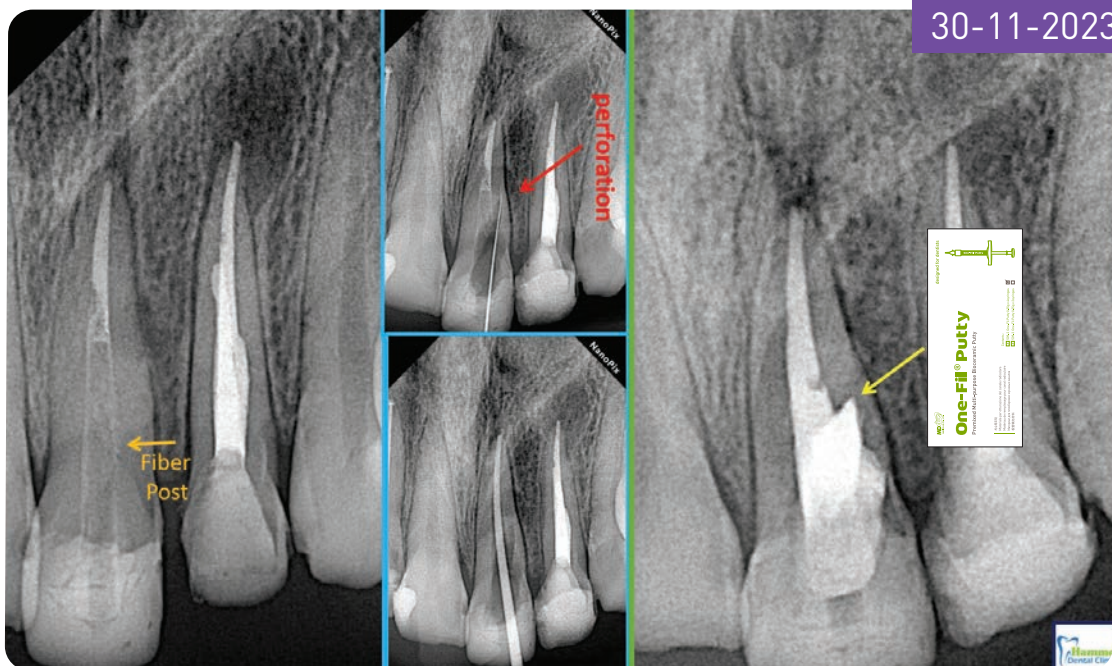

Perforation Repair



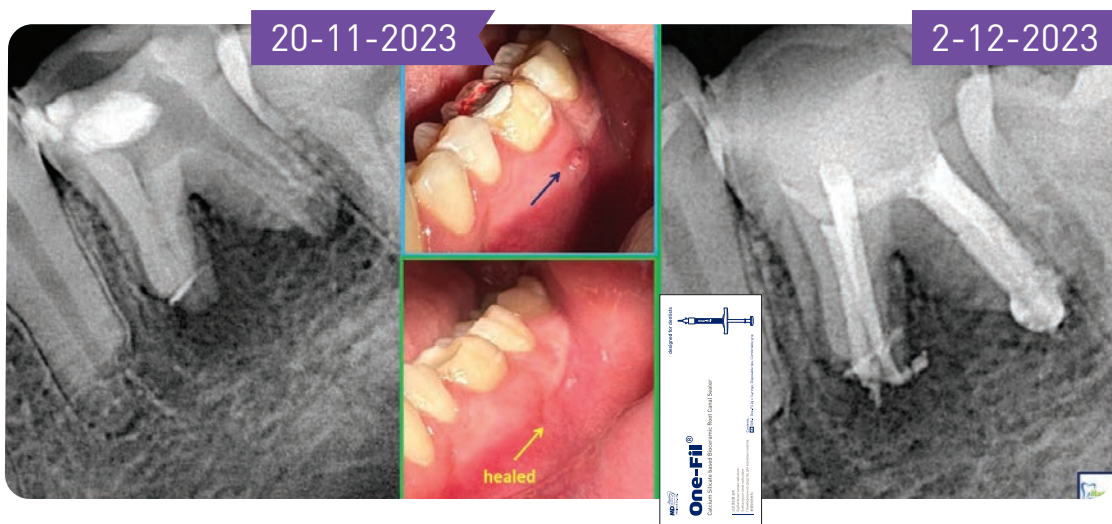

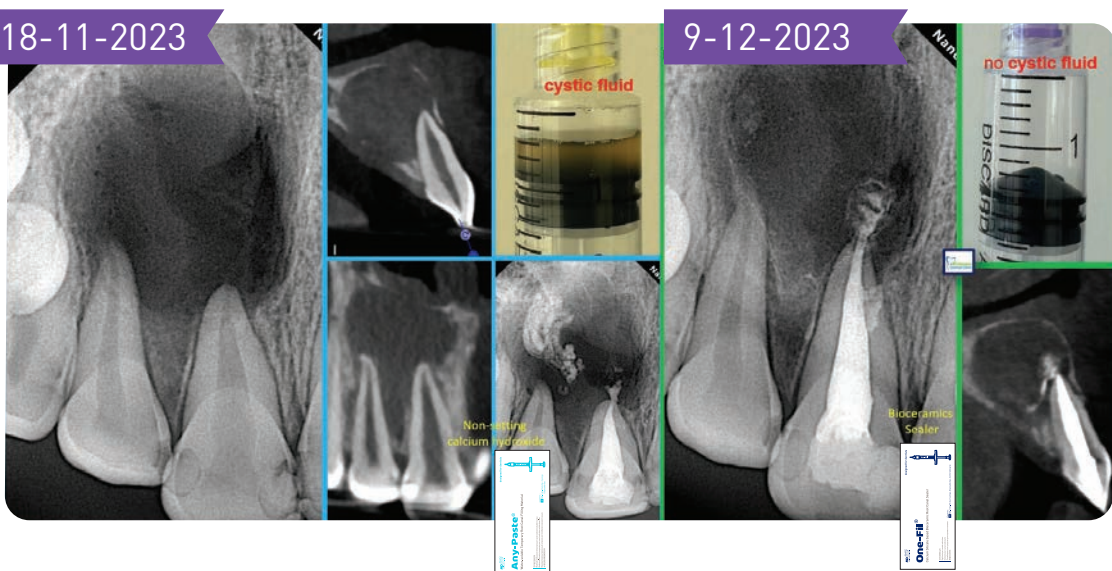

Non surgical treatment of periapical cystic



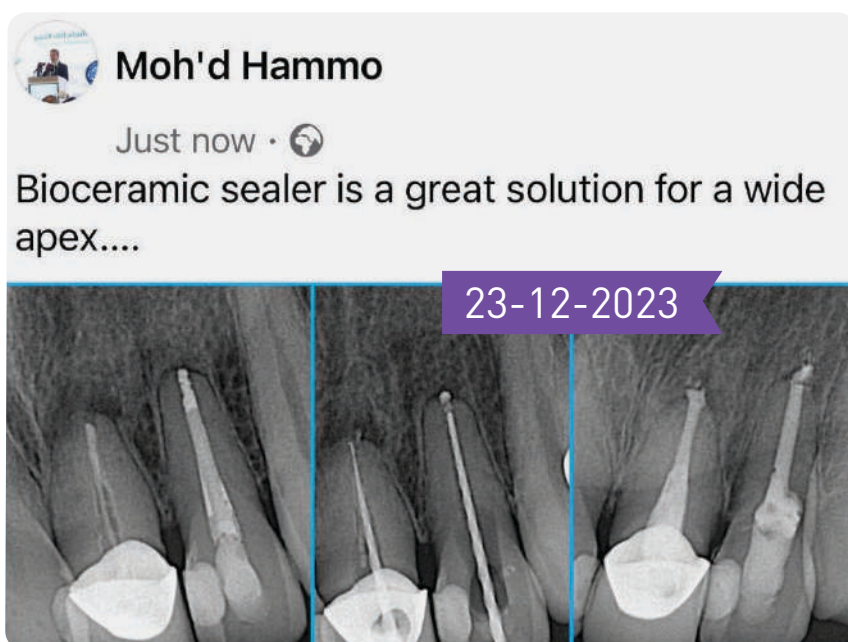

Wide Apex : One-Fil®



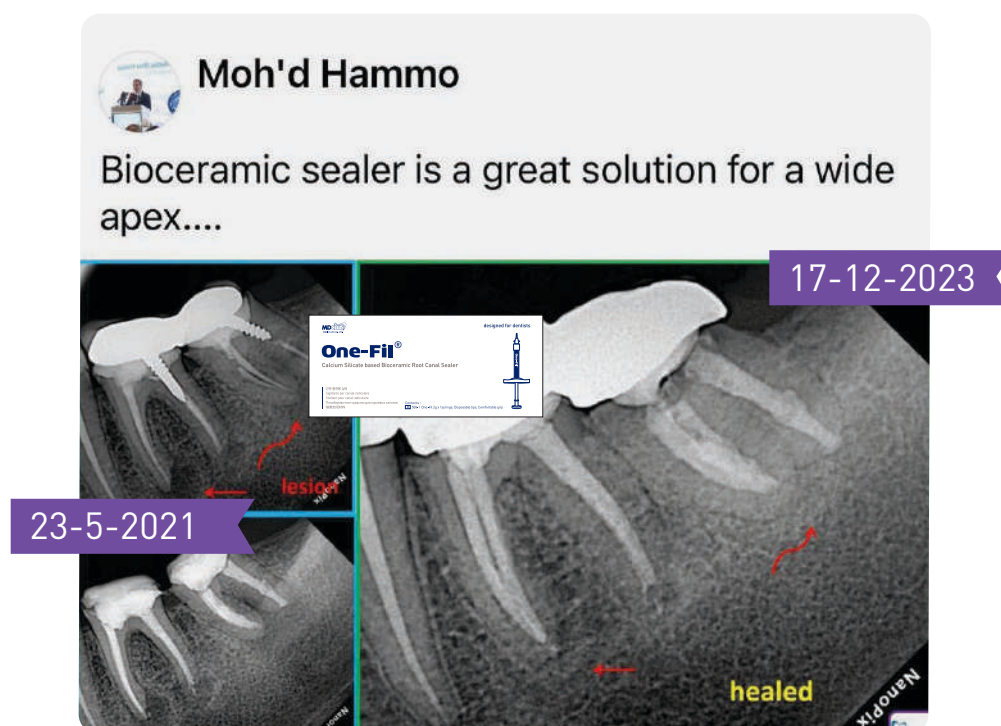

2024



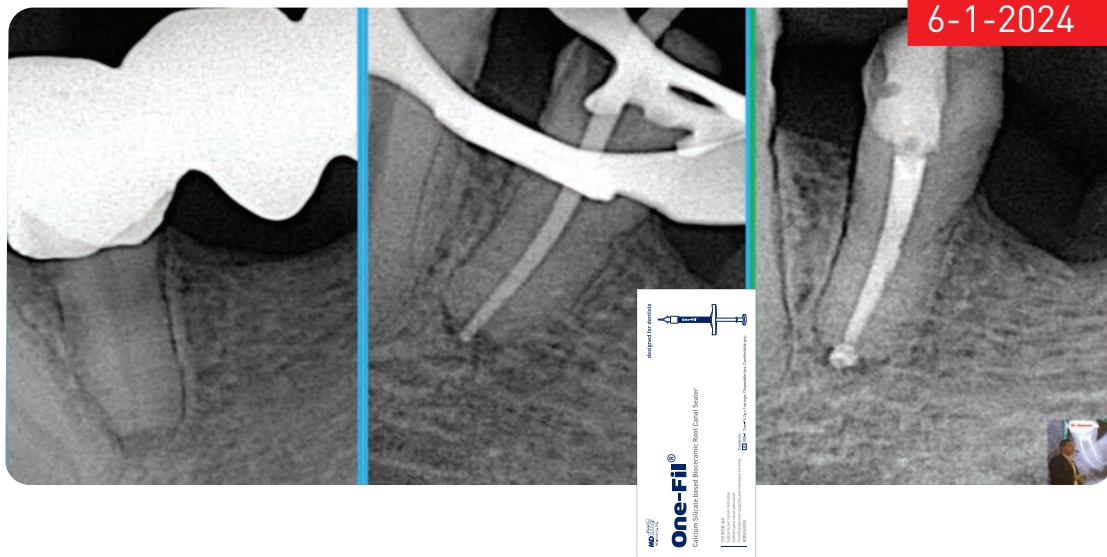

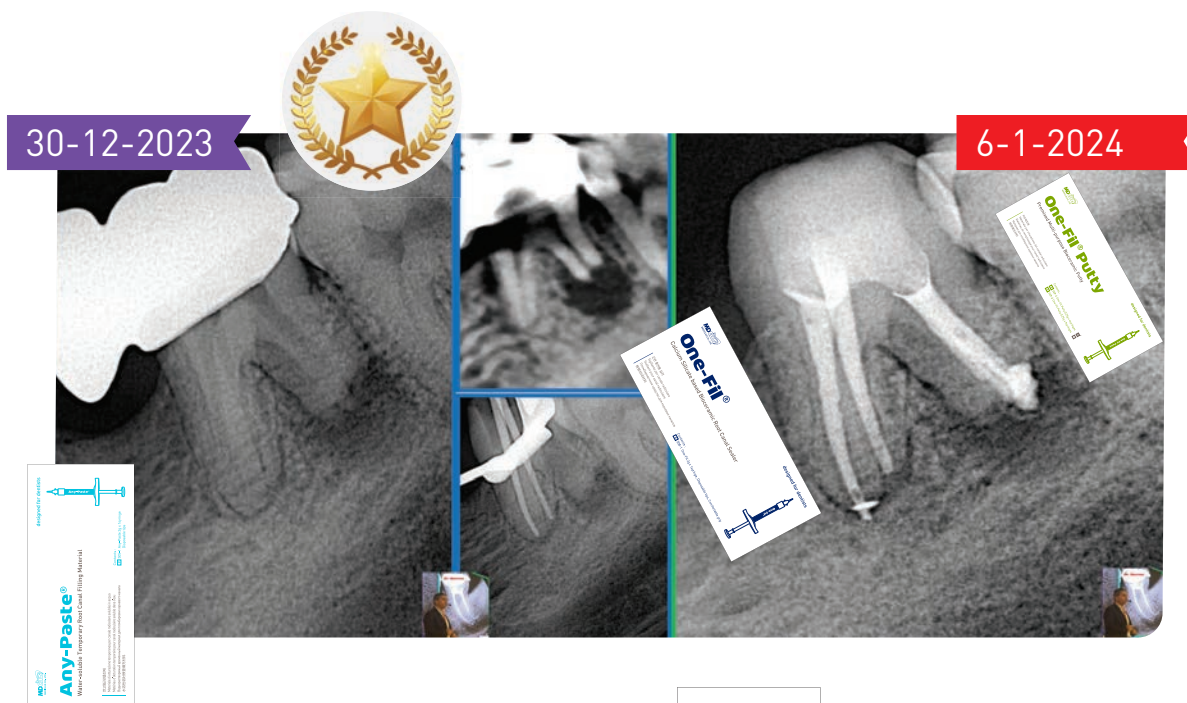

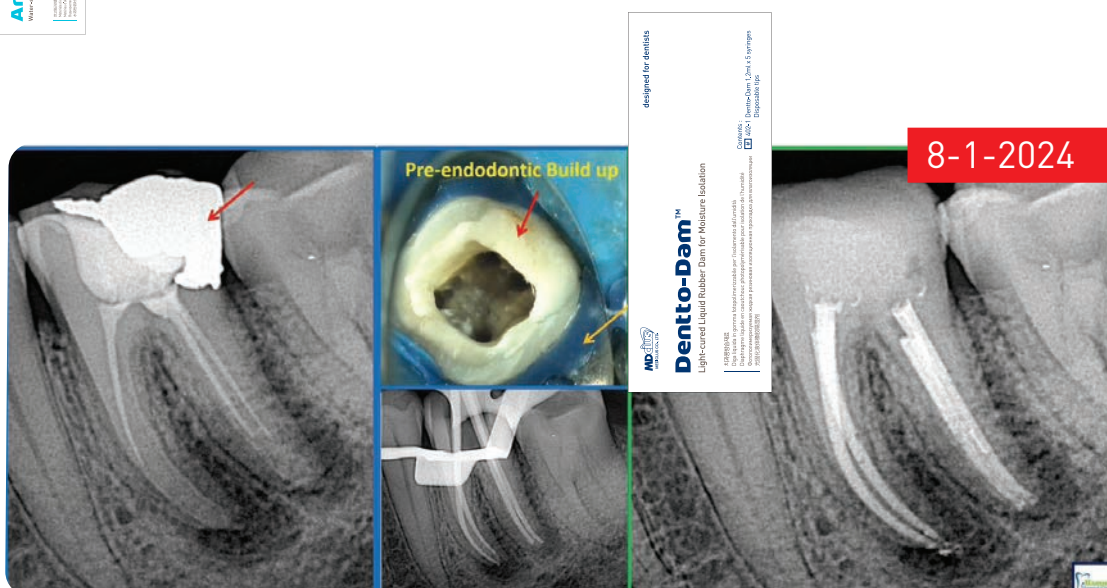

Isolation



designed for dentists

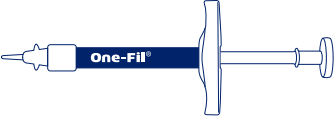

One-Fil®

Calcium Silicate based Bioceramic Root Canal Sealer

근관 충전용 실러
 Sigilante per canale radicolare
 Scellant pour canal radicaire
 Пломбировочное средство для корневых каналов
 根管封剂材料

Contents :
 [#] 508-1 One-Fil 2g x 1 syringe, Disposable tips, Comfortable grip



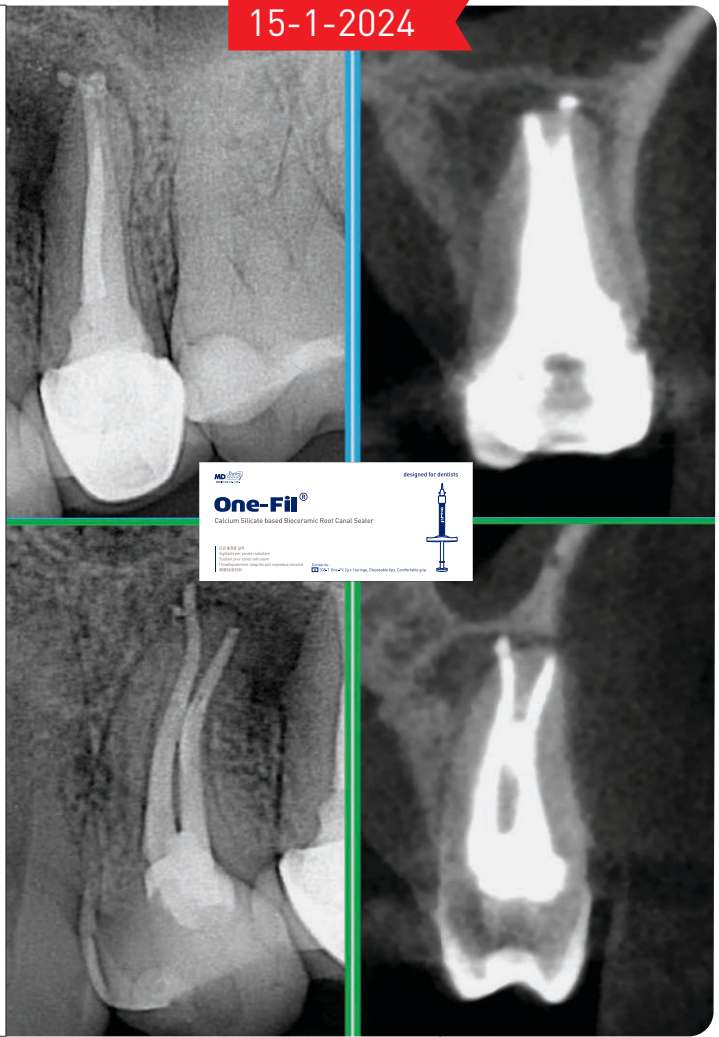

2024



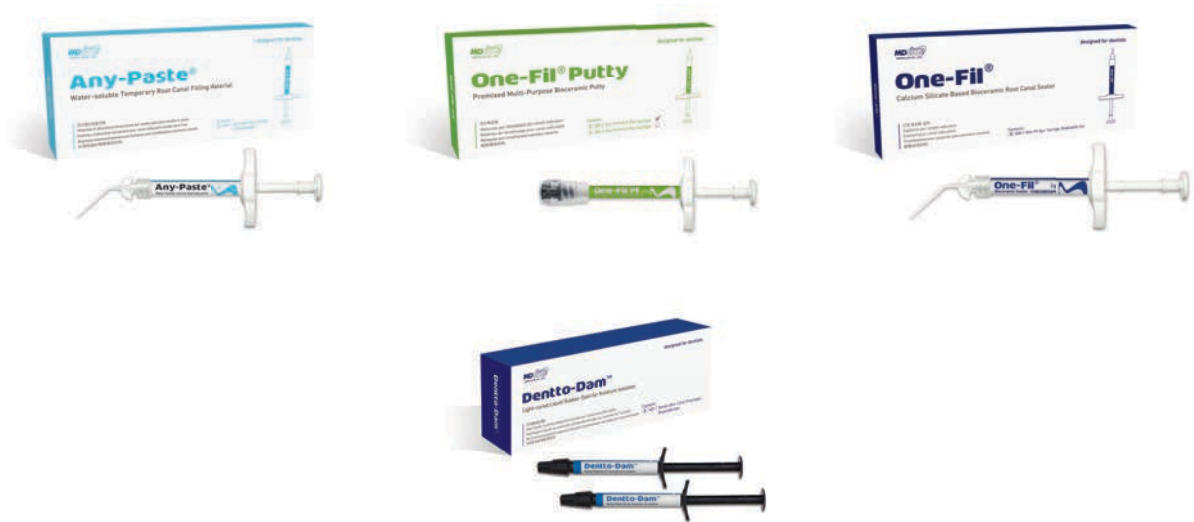

2024

designed for dentists



One-Fil®

Calcium Silicate based Bioceramic Root Canal Sealer

MDentist
MEDICAL DENTISTRY CO., LTD.

Content: 1
[] 300-1 One-Fil 2g x 1yrings, Disposable tips, Comfortable grip

고민 풀이해 줘
Siguante per canal radicolare
Scellant pour canal radulaire
Паста-пломбировочная для корневого канала
根管封填剂

15-1-2024

Islam Jaran Violinist · هرة المدائن



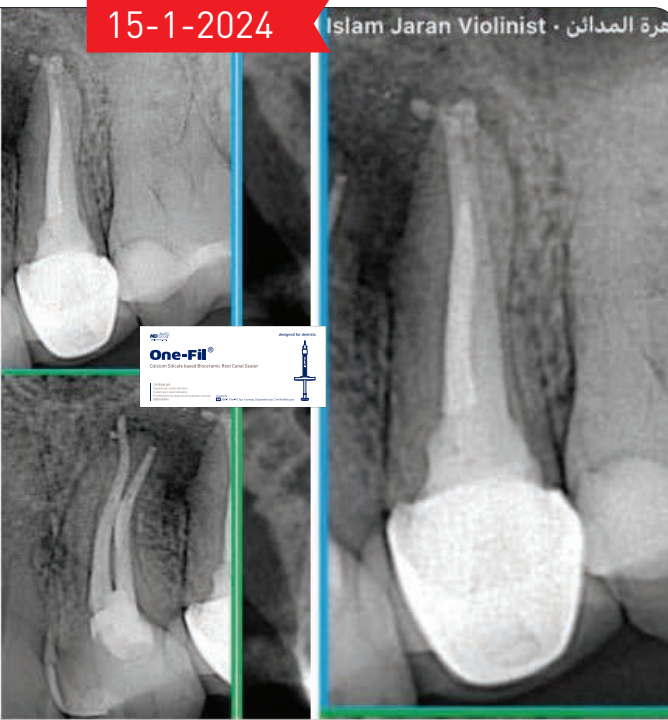

DONE USING ONEFIL
BY THE GOLDEN HANDS
DR. MOHAMMED HAMMO

2024

Moh'd Hammo

Cold Obturation Technique using One Fil bioceramic sealer...



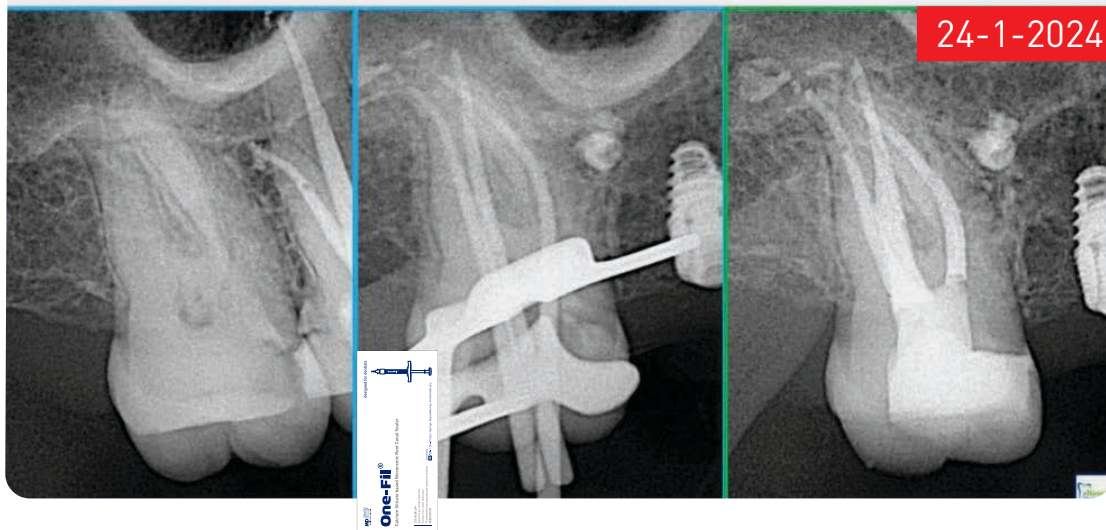

11-2-2021



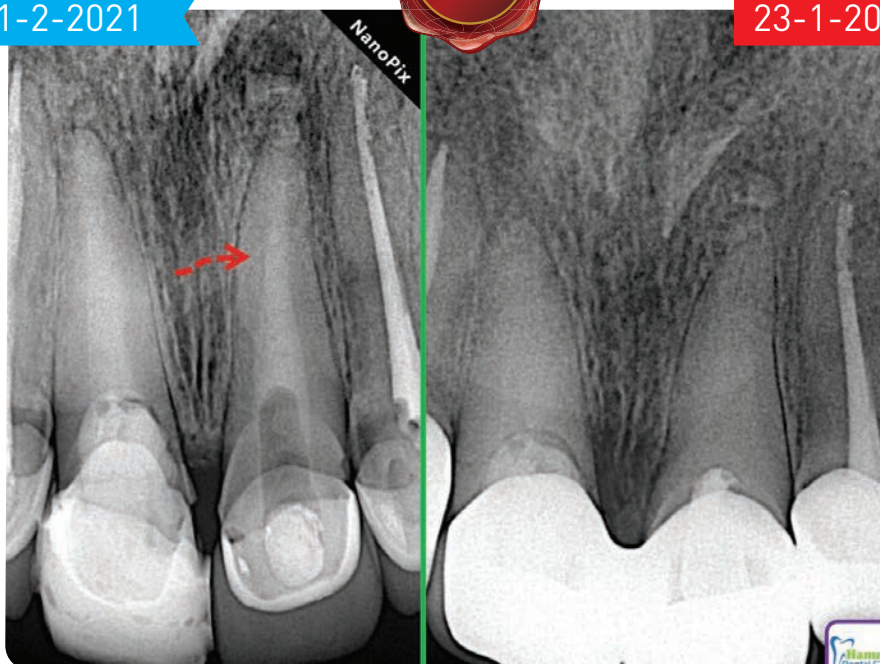

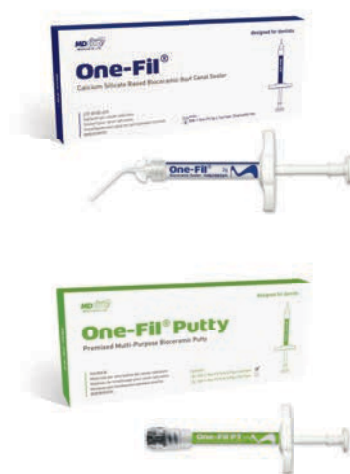

2024



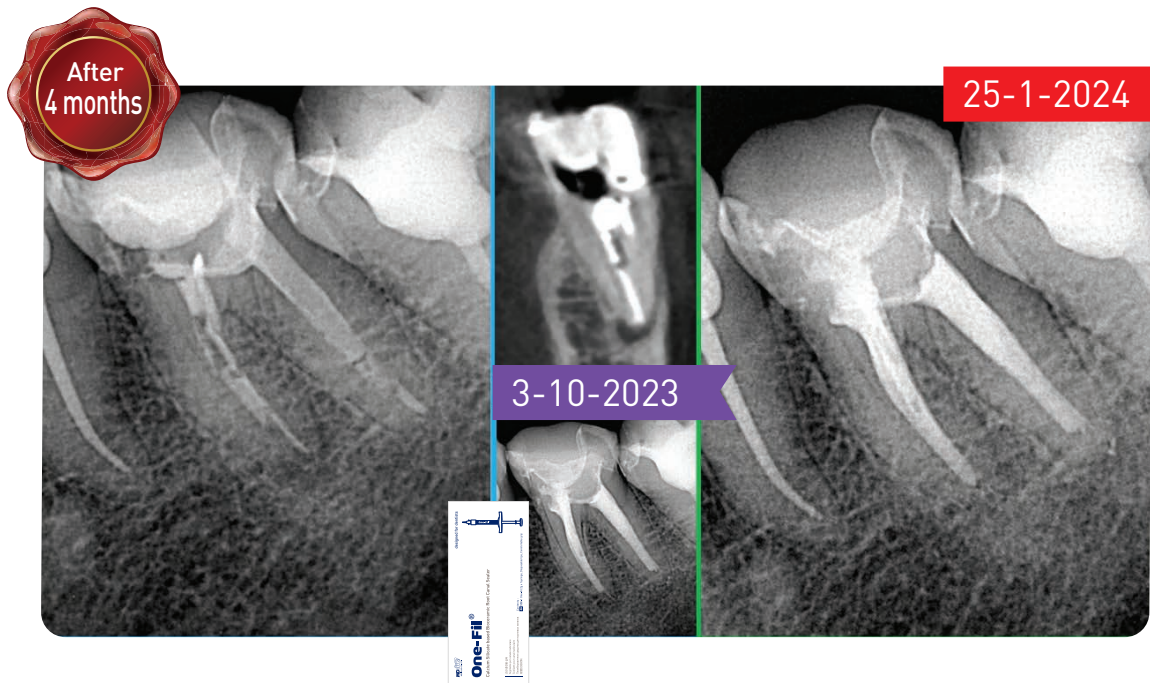

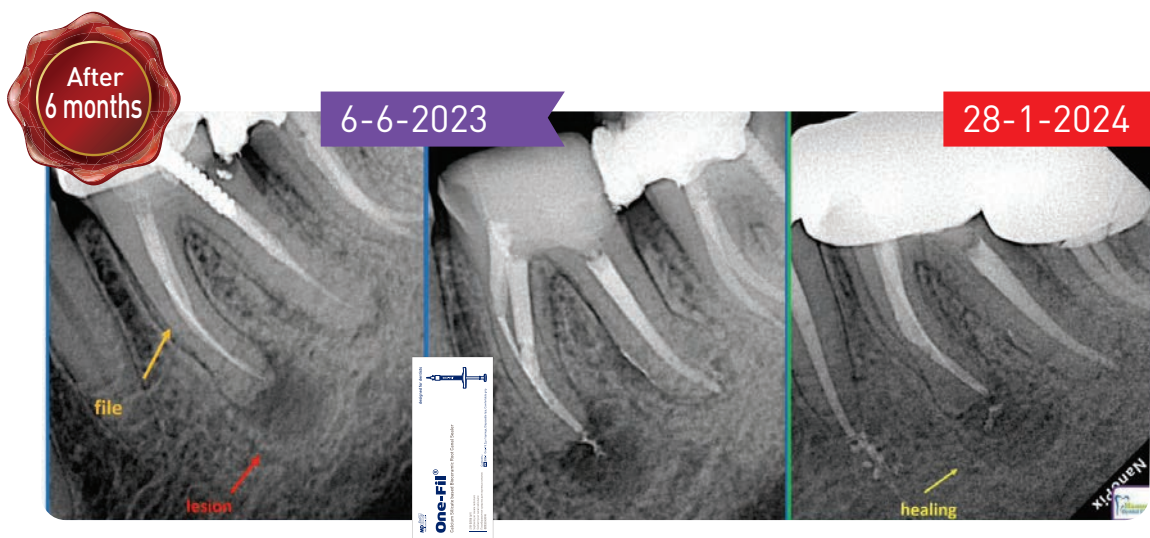

Failure was due to Bacteria inside

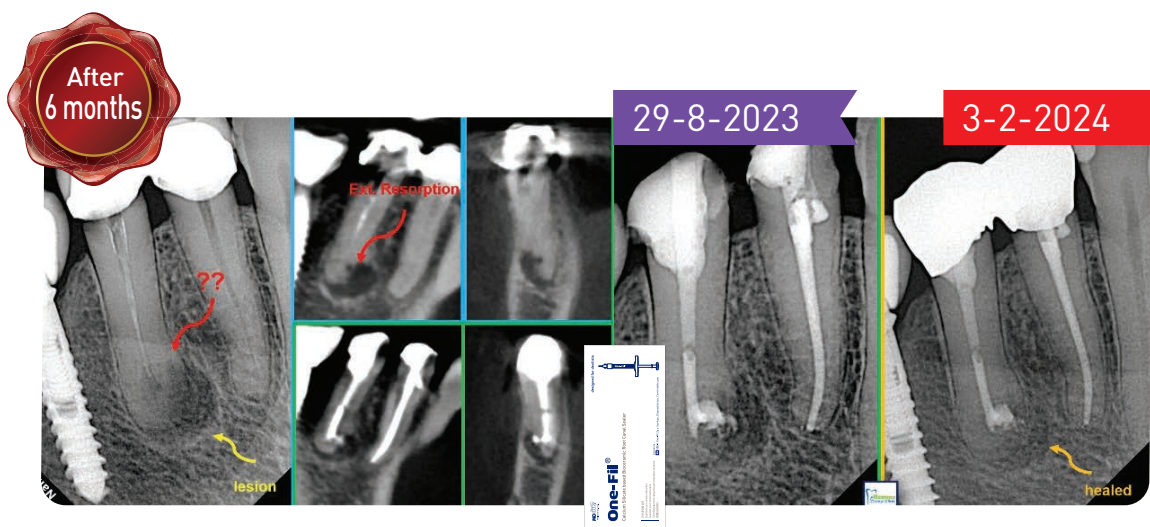

External Resorption Management

After
2 years



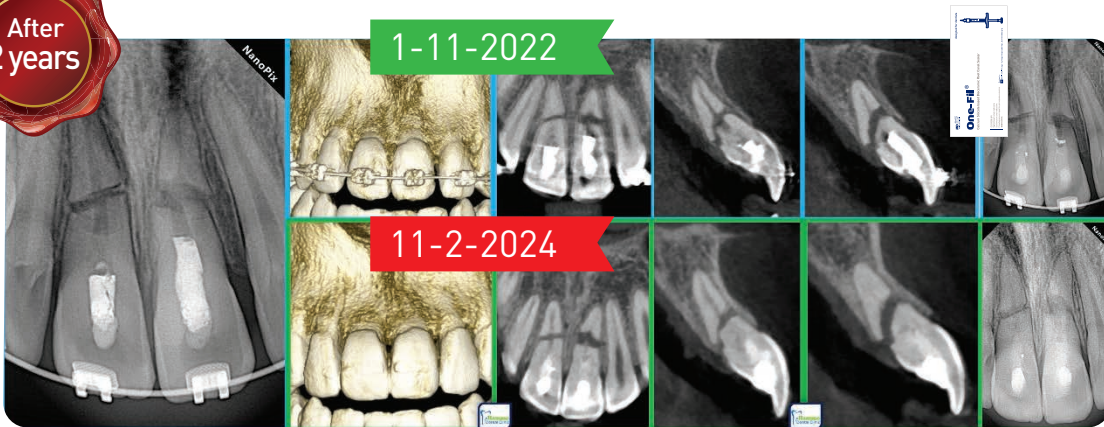

2024



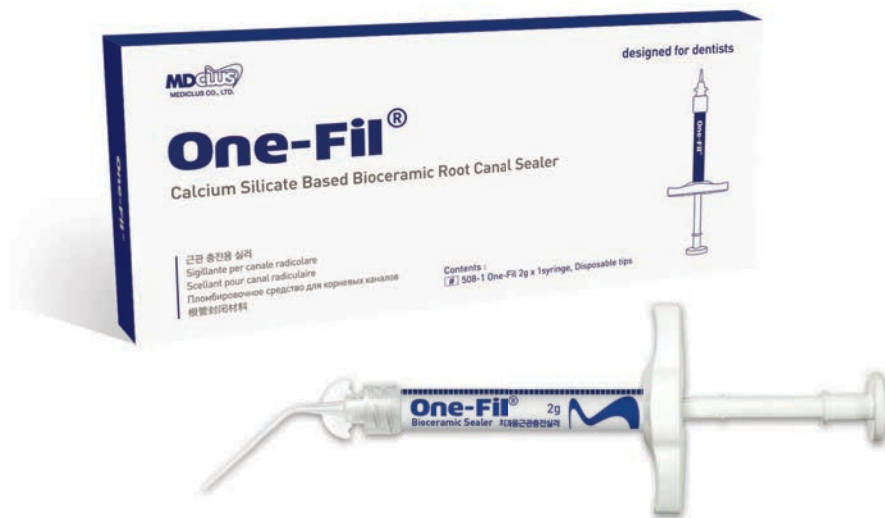

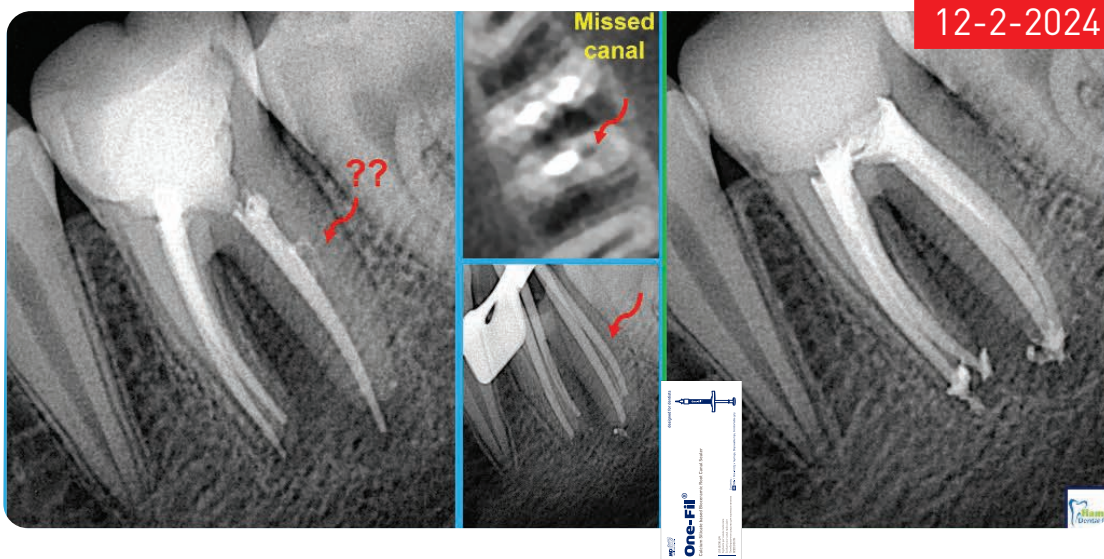

3D X-Ray (CBCT) is helpful

2024

After 1 years

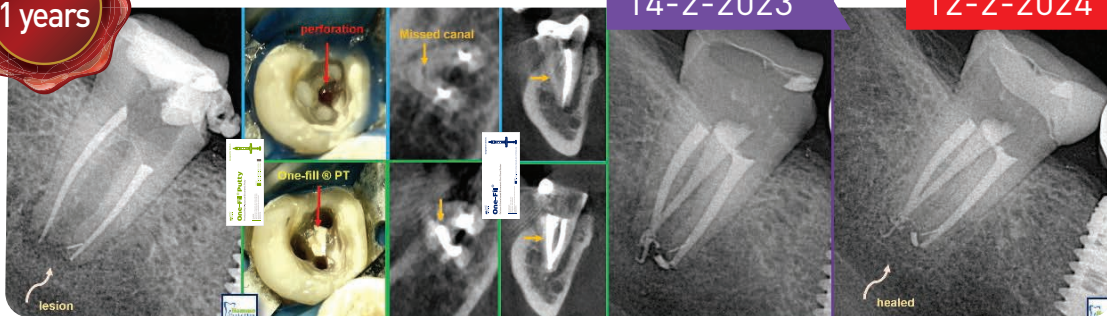

A difficult case

After 2 years



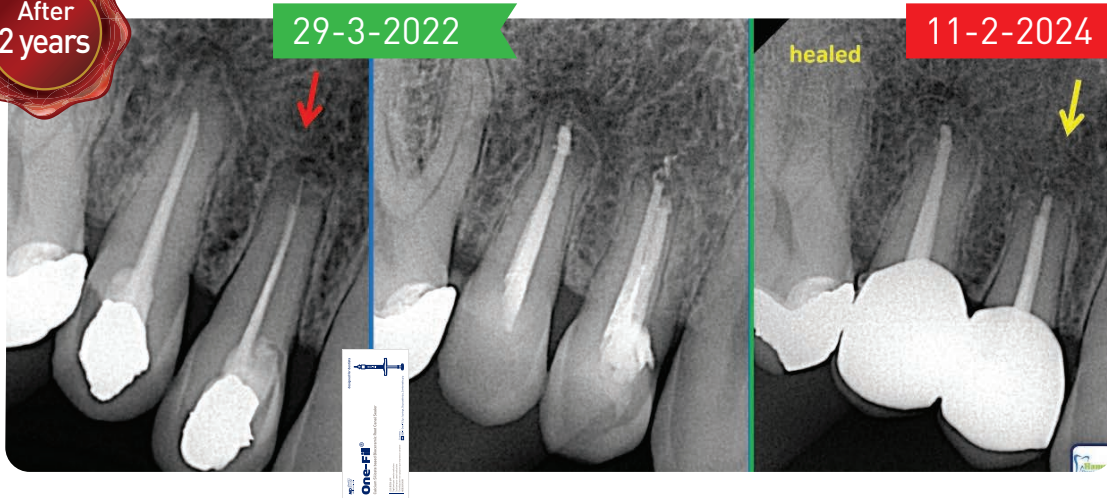

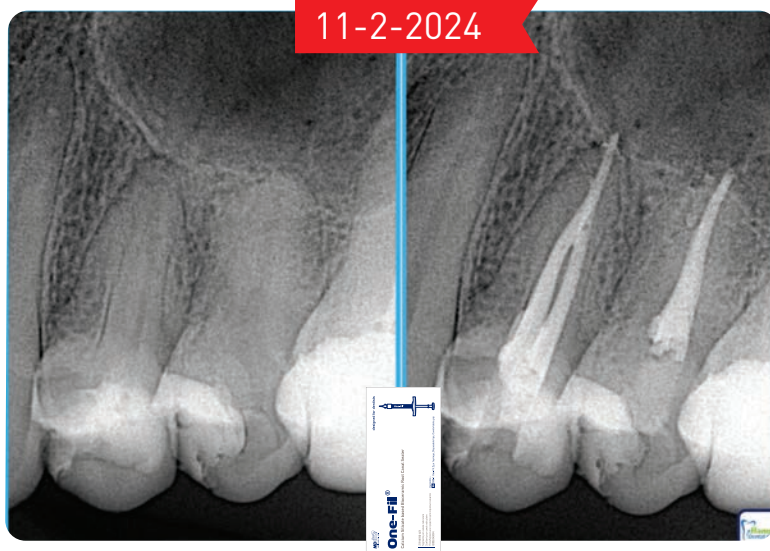

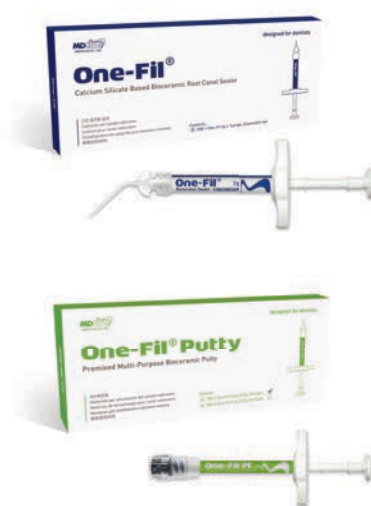

2024

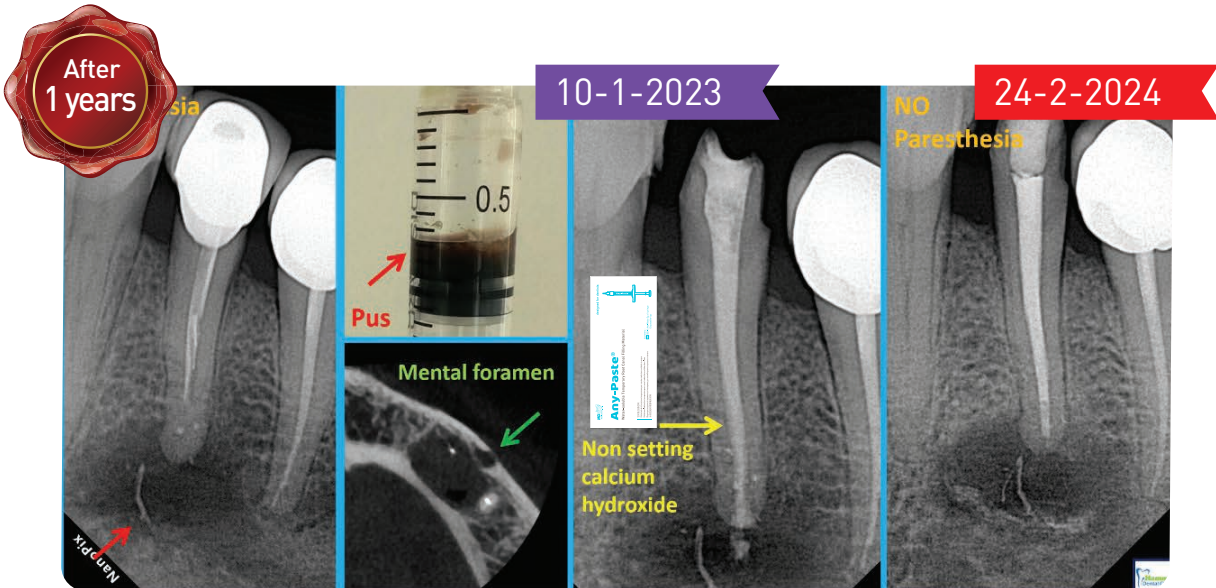

Chronic Abscess

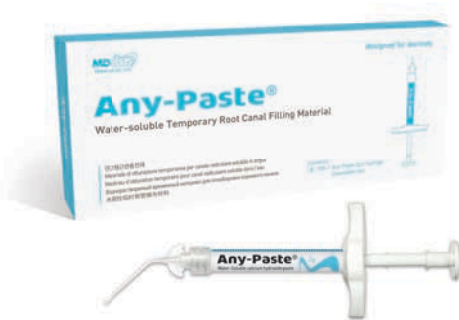

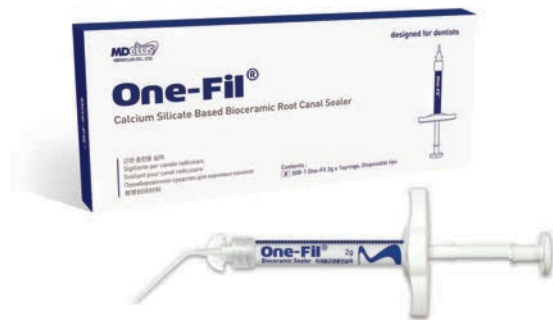

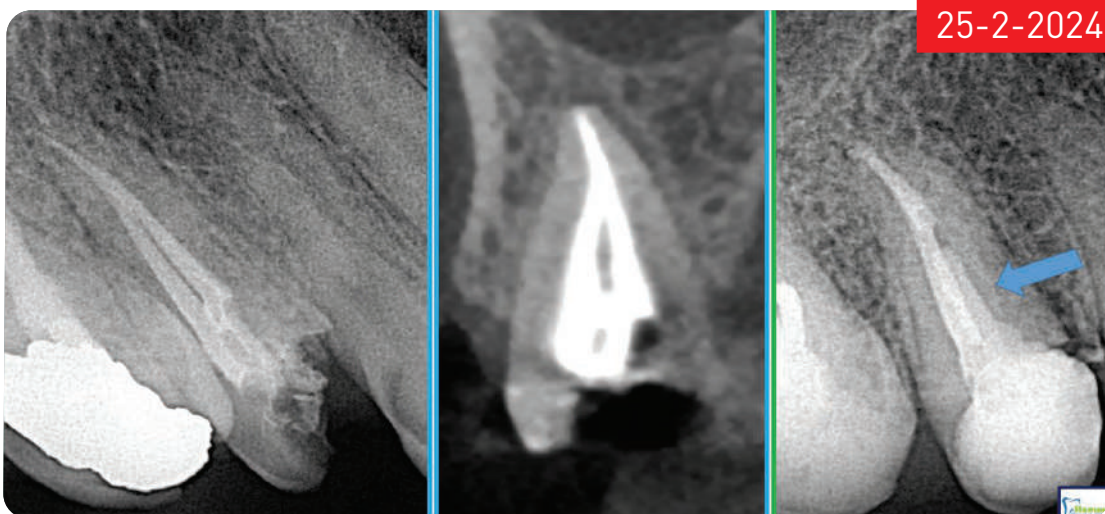

Build up with fiber post

2024



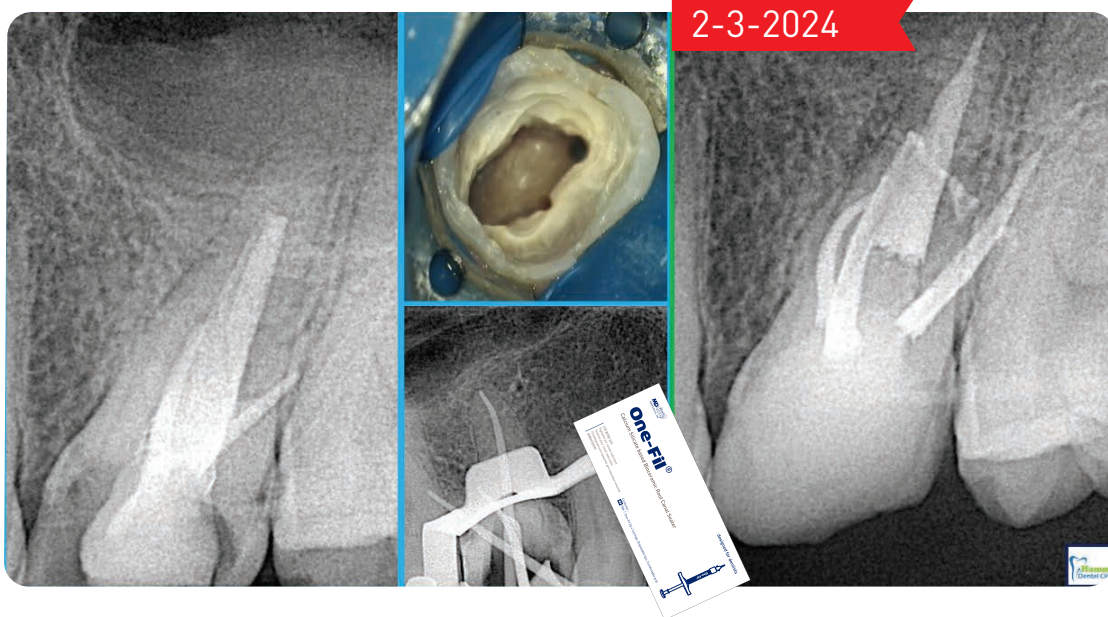

2024

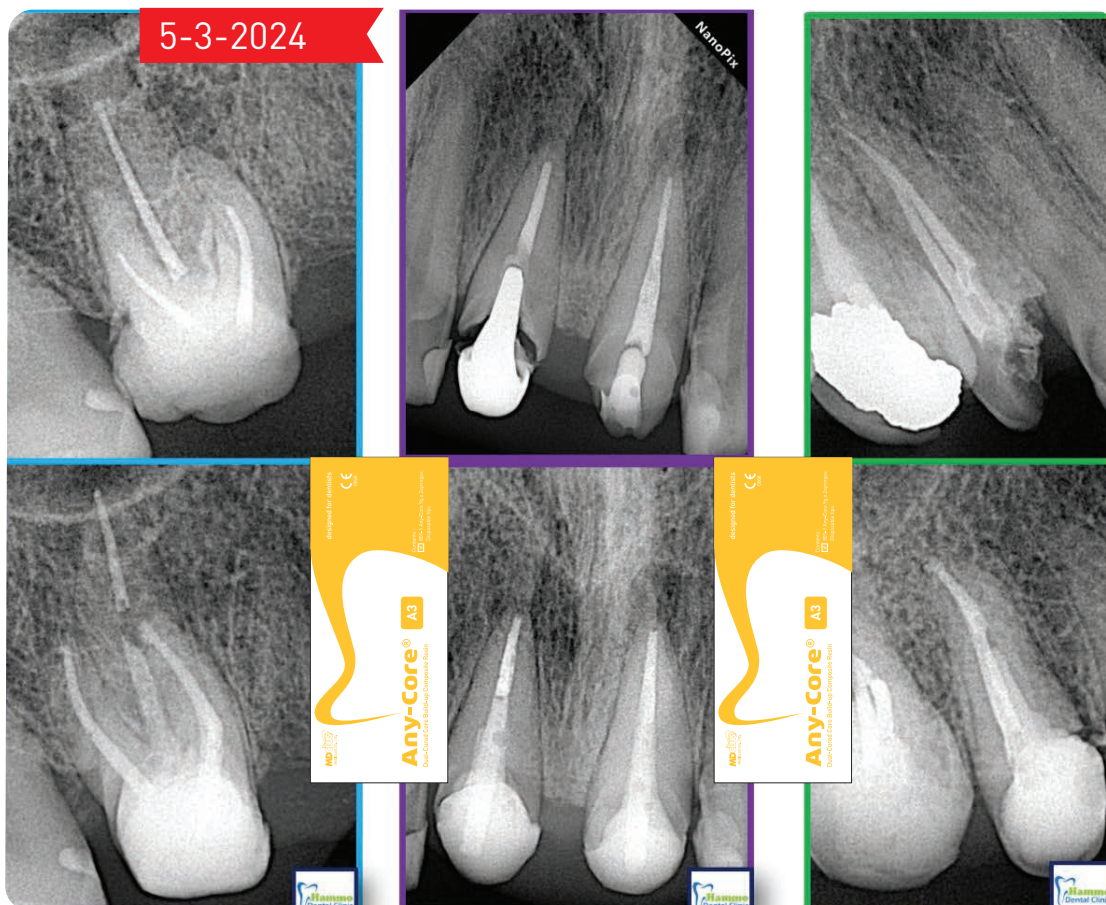

Fiber posts with Any-Core

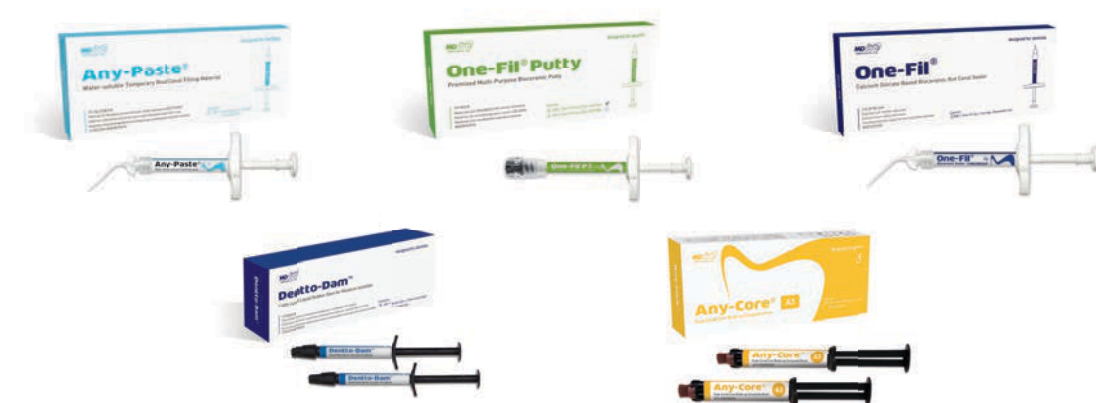

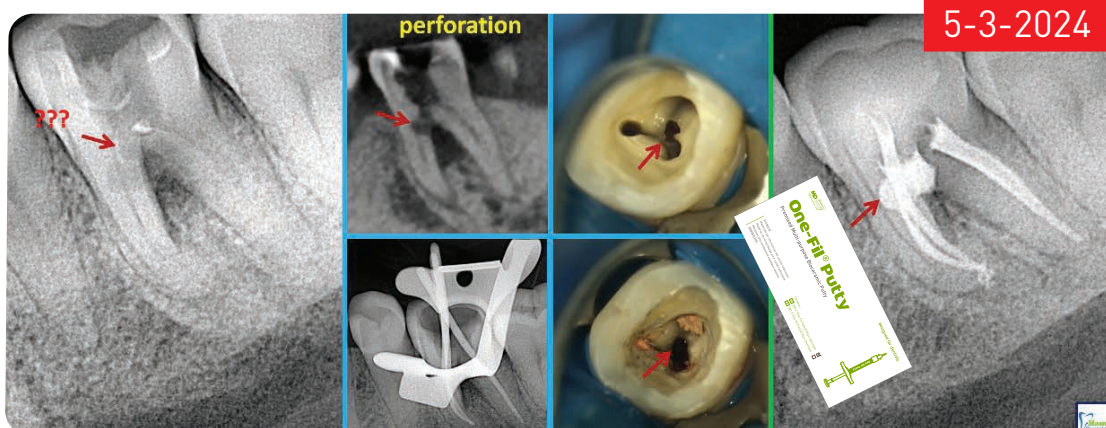

Perforation Repair

2024



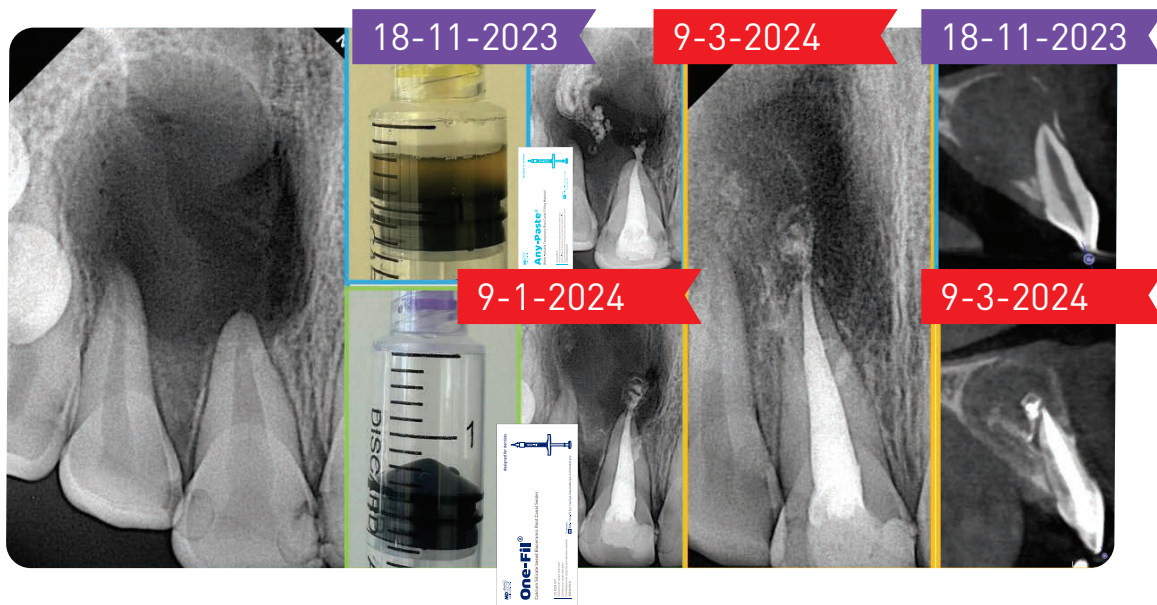

Large periapical lesion



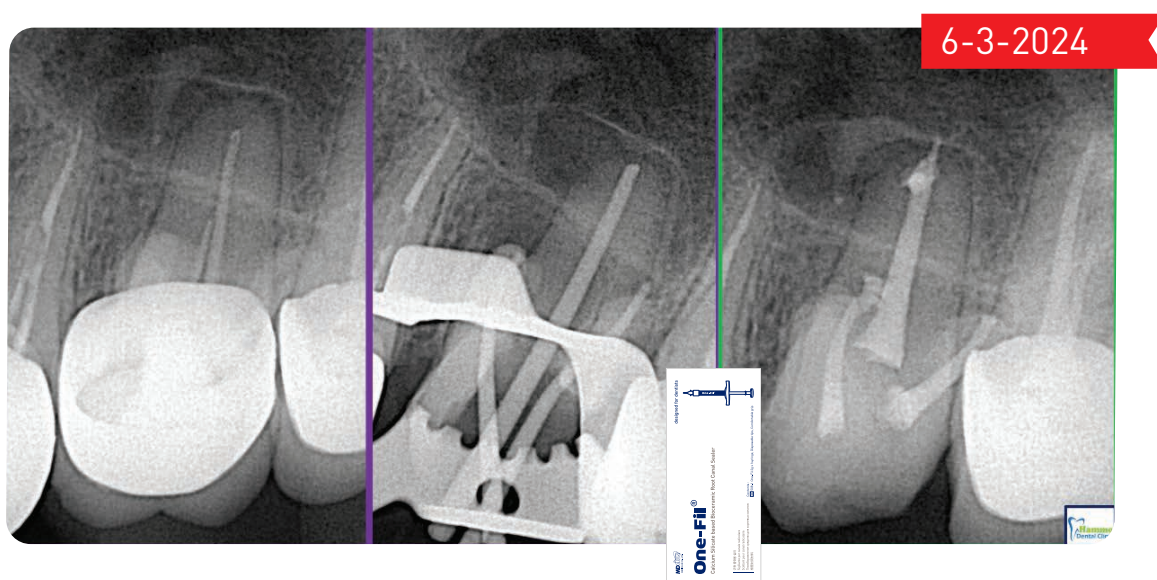

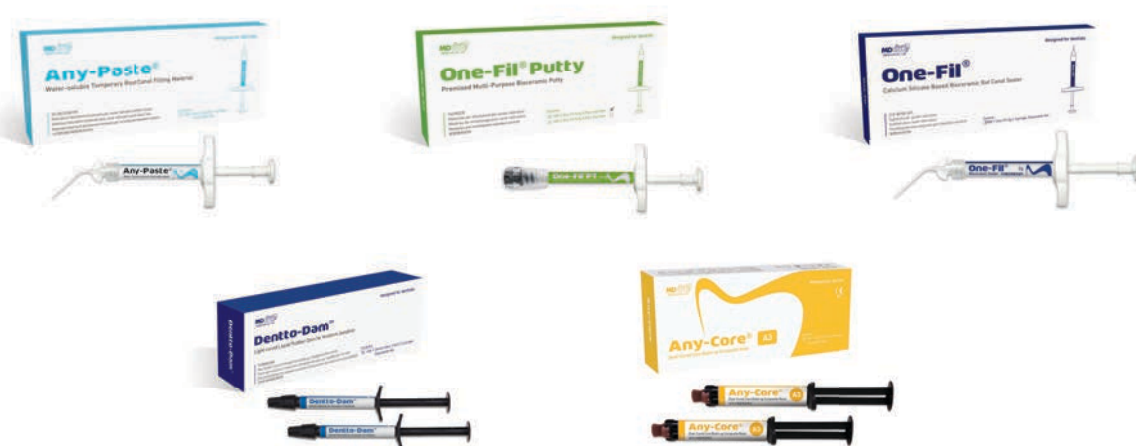

2024



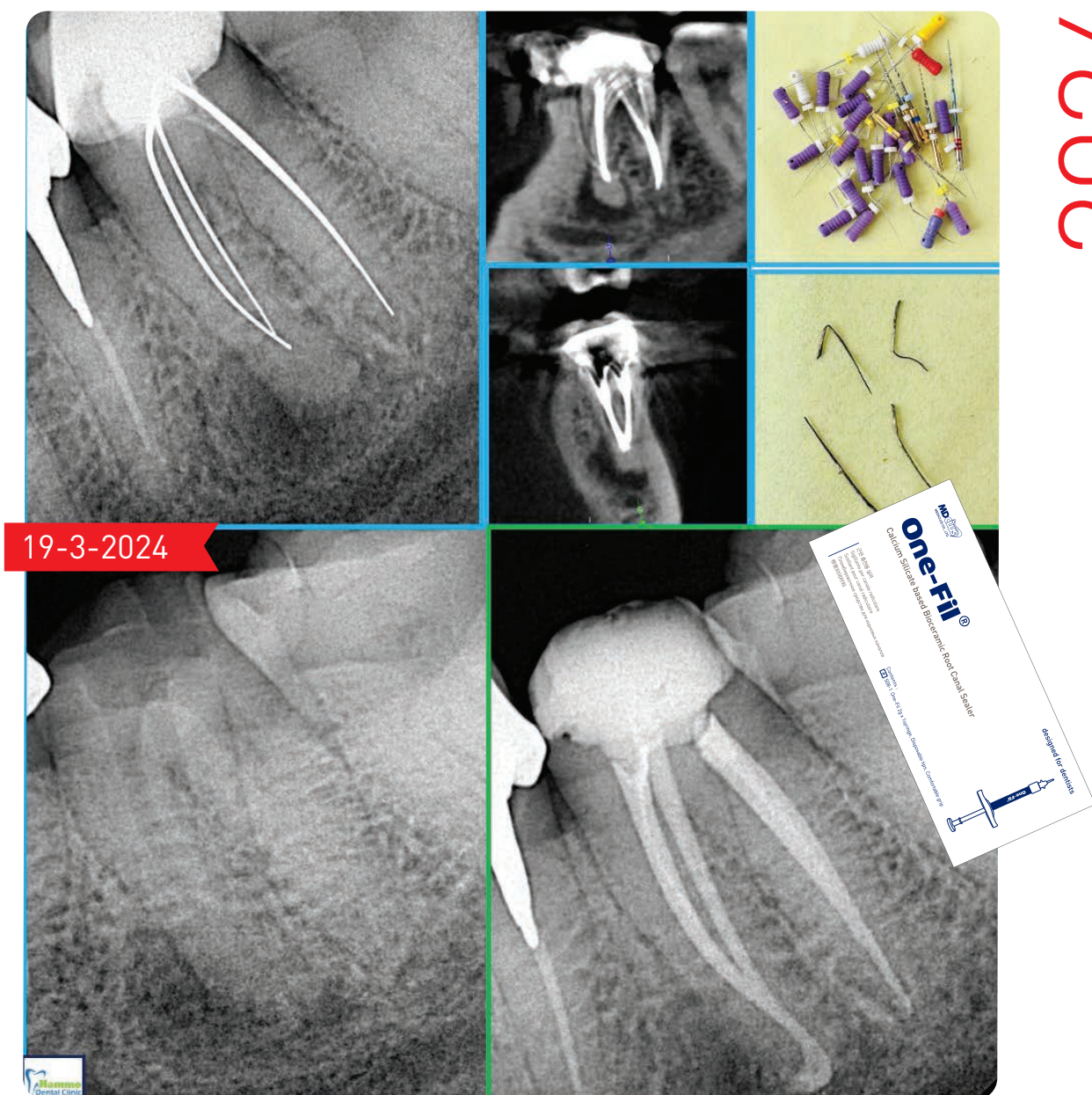

Silver Cones Retrieval

2024

20-6-2024

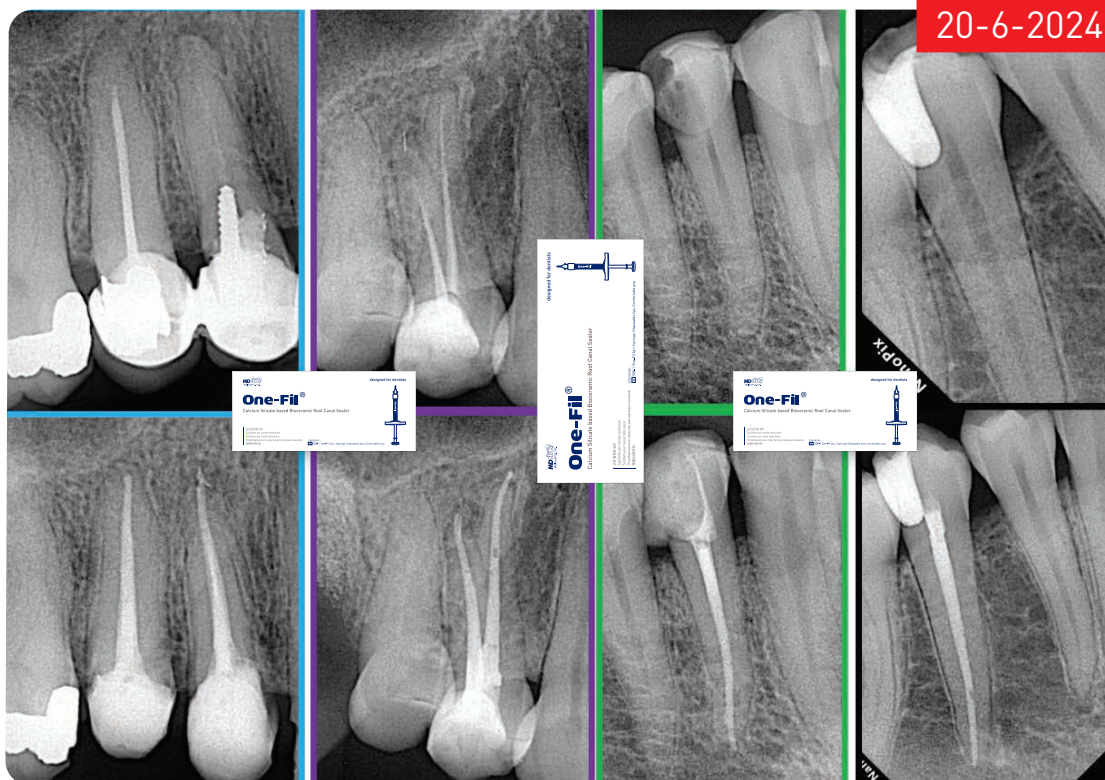

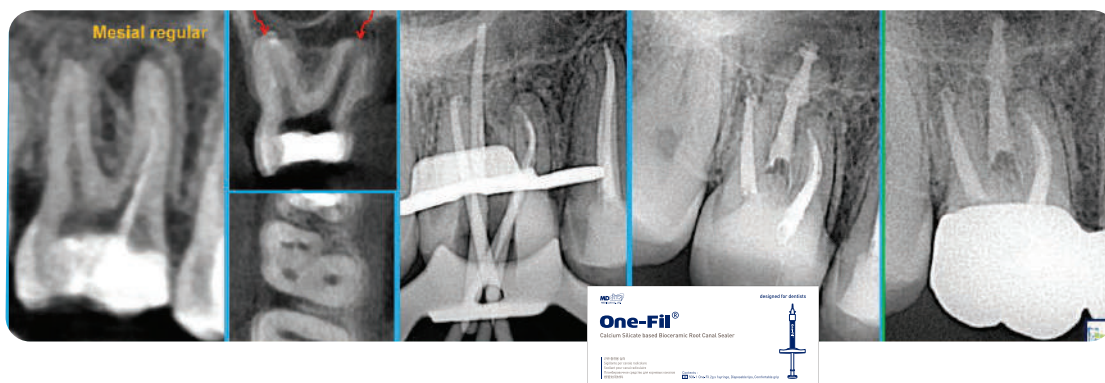

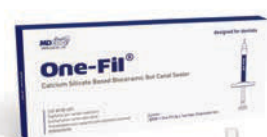

2024

26-6-2024



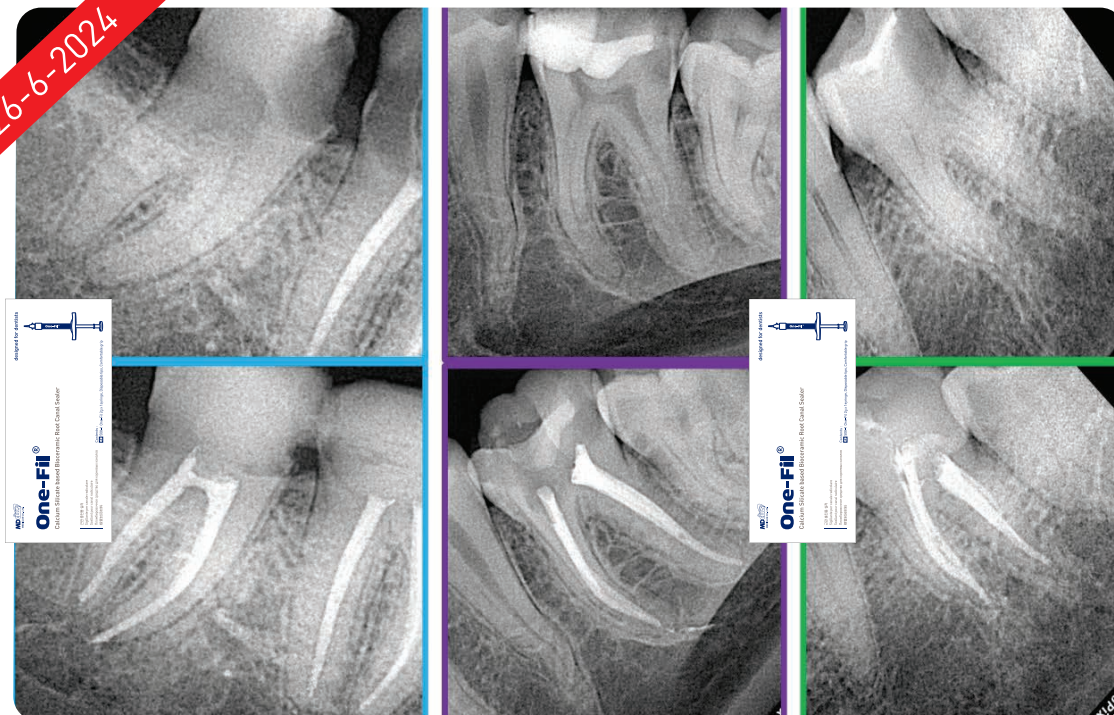

29-6-2024



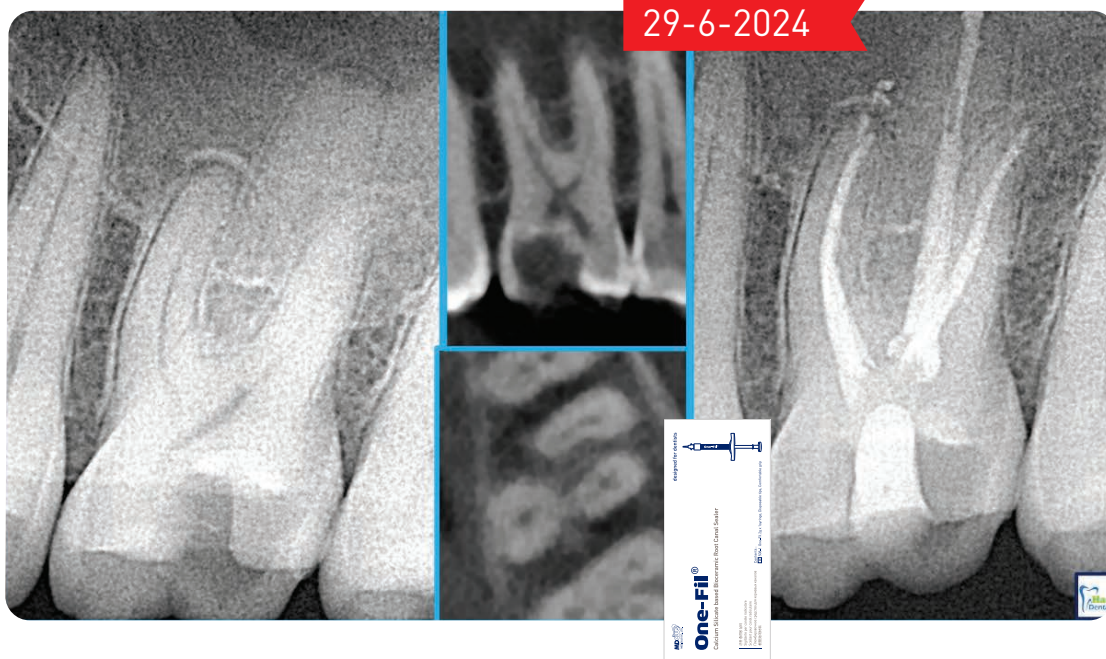

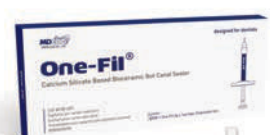

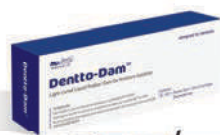

2024



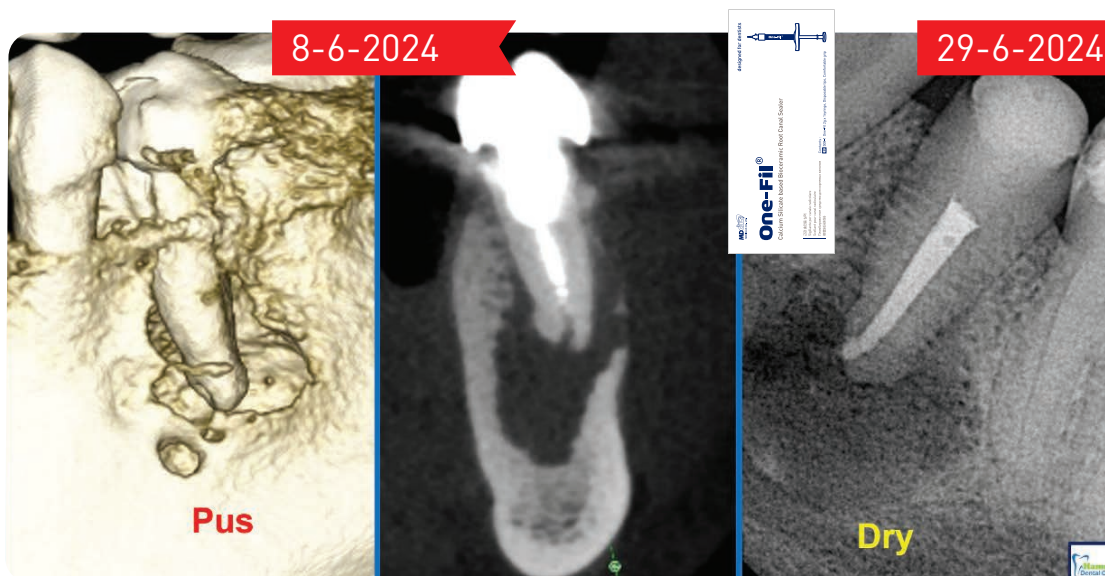

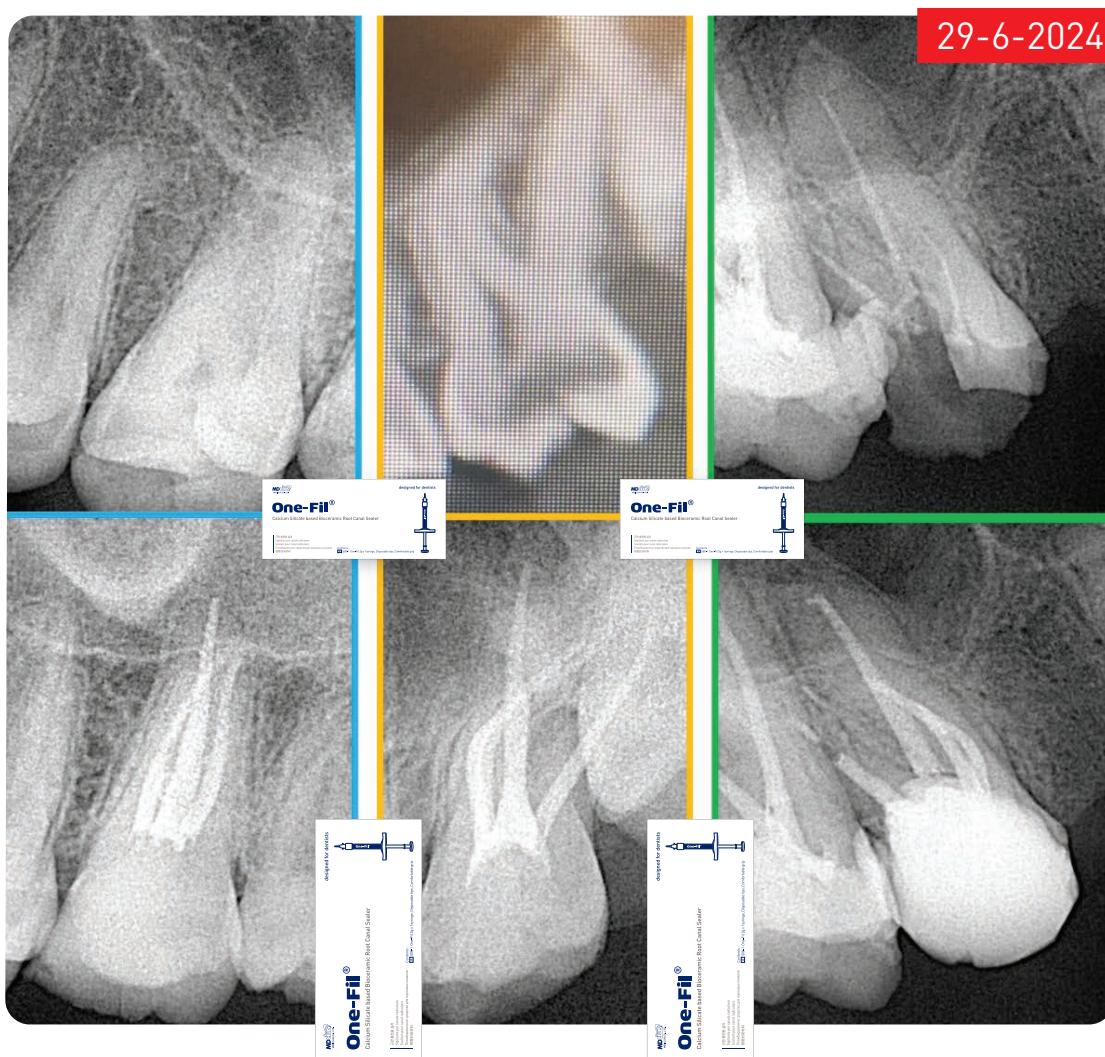

2024



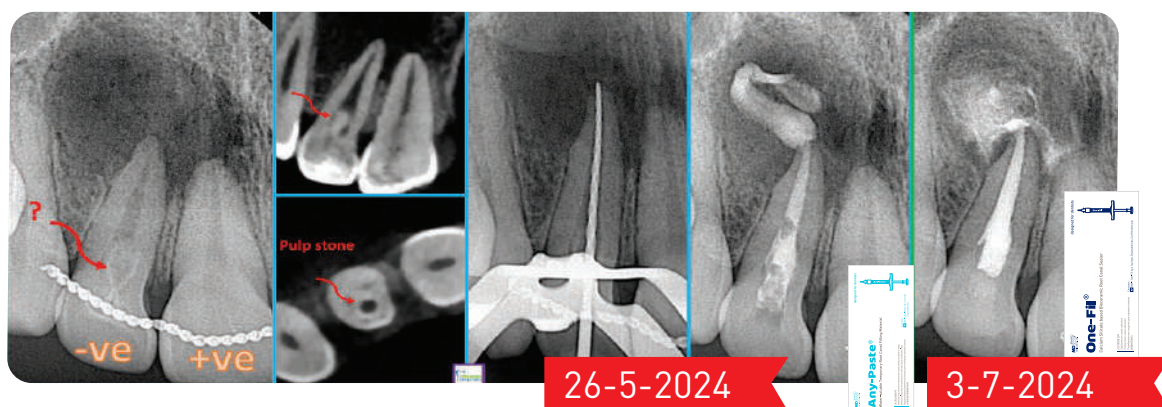

Periapical Abscess

2024

4-7-2024



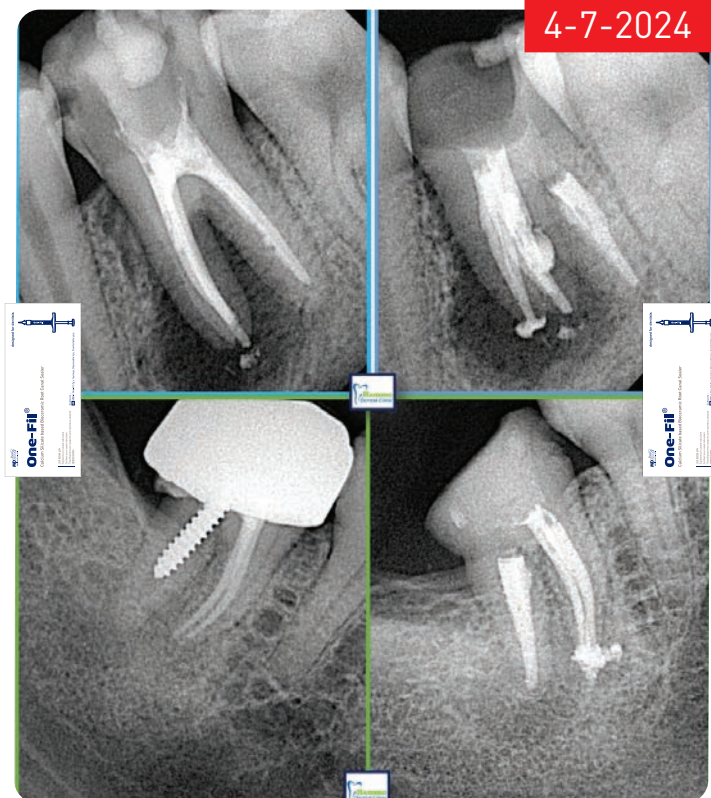

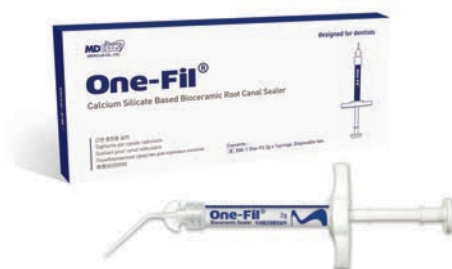

After 6 months

5-1-2023



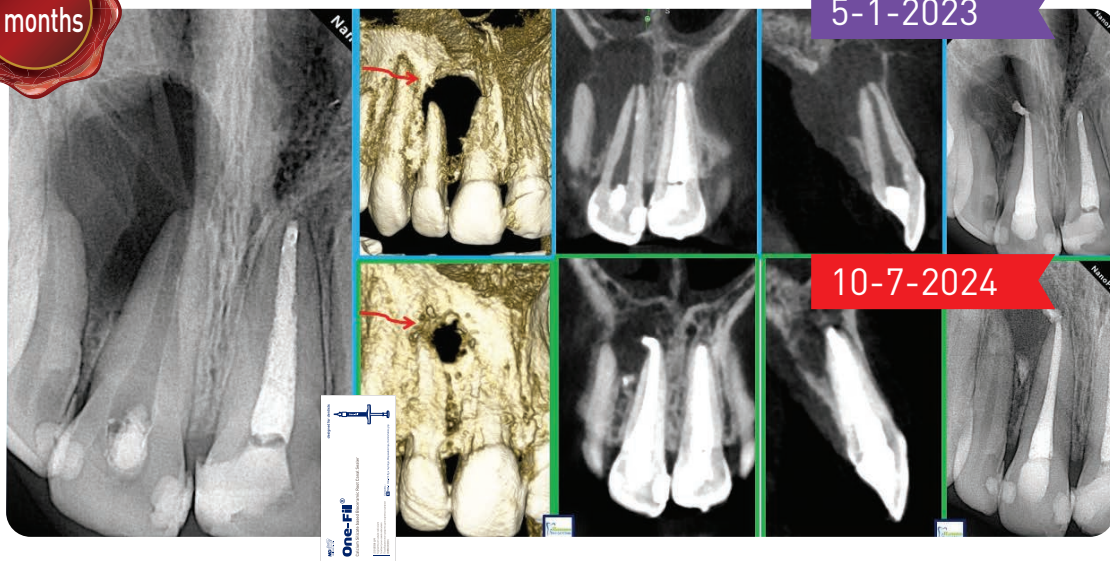

10-7-2024

Healing...a matter of time



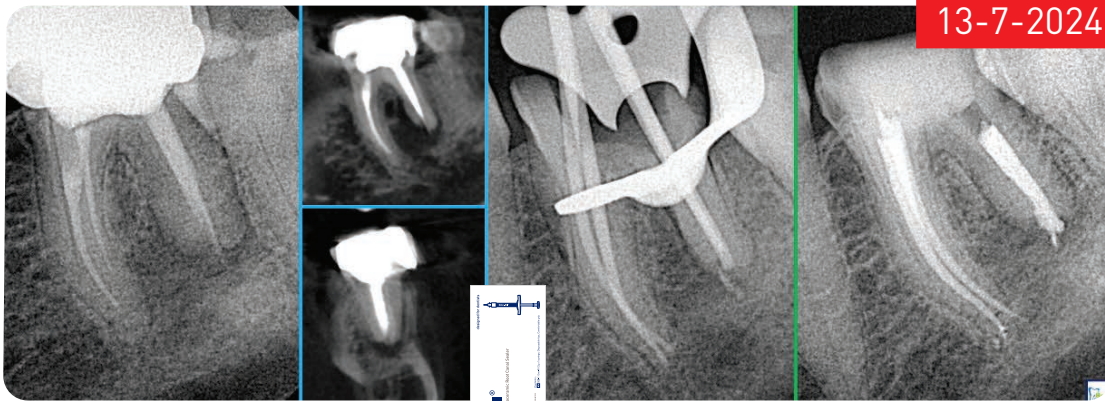

2024

“

Thank you for your support on this clinical case.
We really appreciate your time and effort in taking these all photos.

We will definitely take it into consideration when
you give valuable feedback.

Your advice will help us improve and move in a better direction

So please keep updated and share your
clinical case for us

Thank you again

”

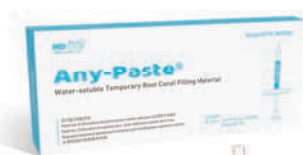

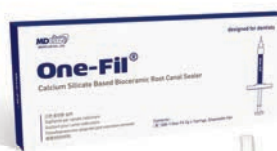

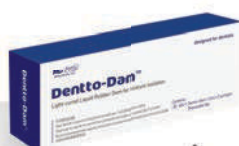

2024

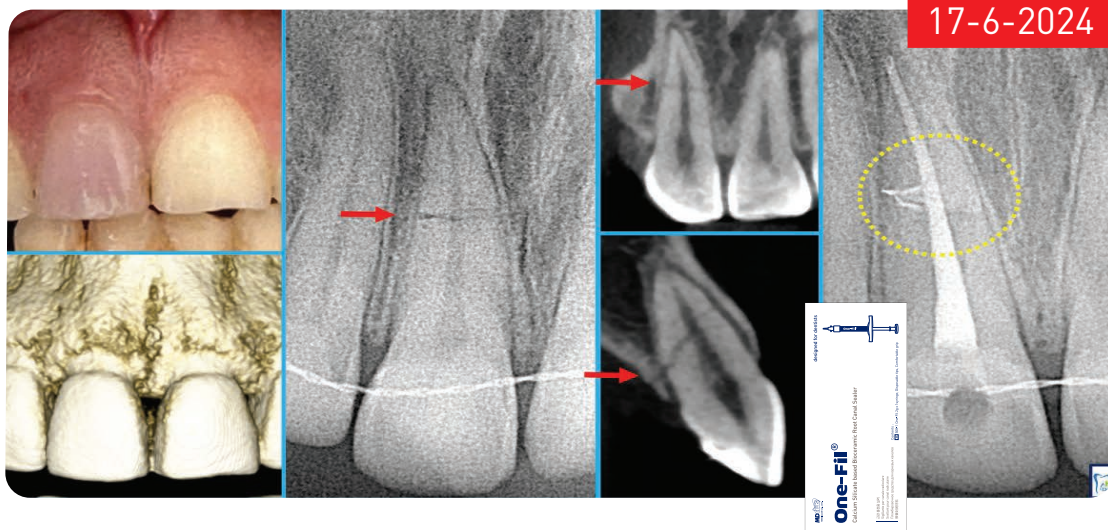

17-6-2024

Horizontal Fracture



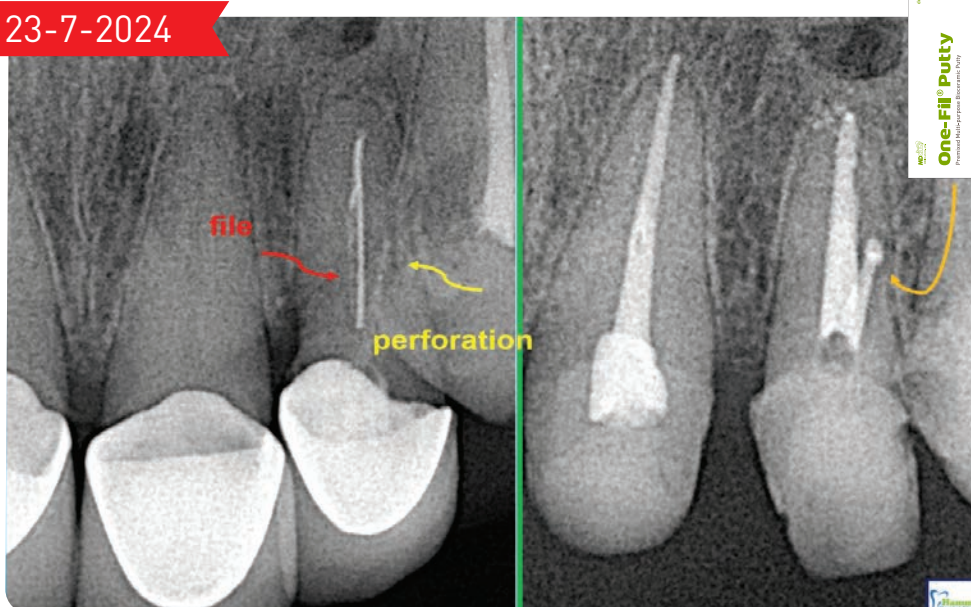

23-7-2024



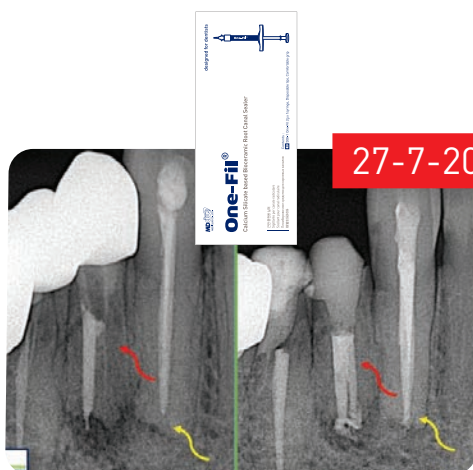

27-7-2024



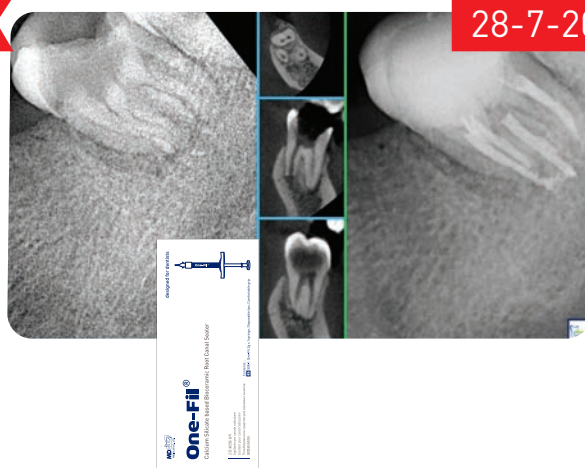

28-7-2024



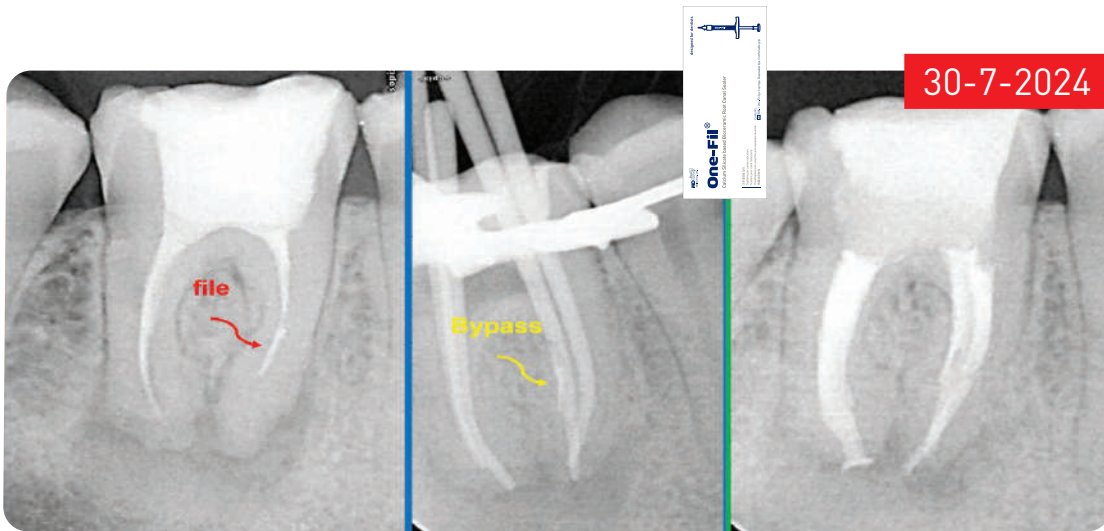

Bypass...go to end



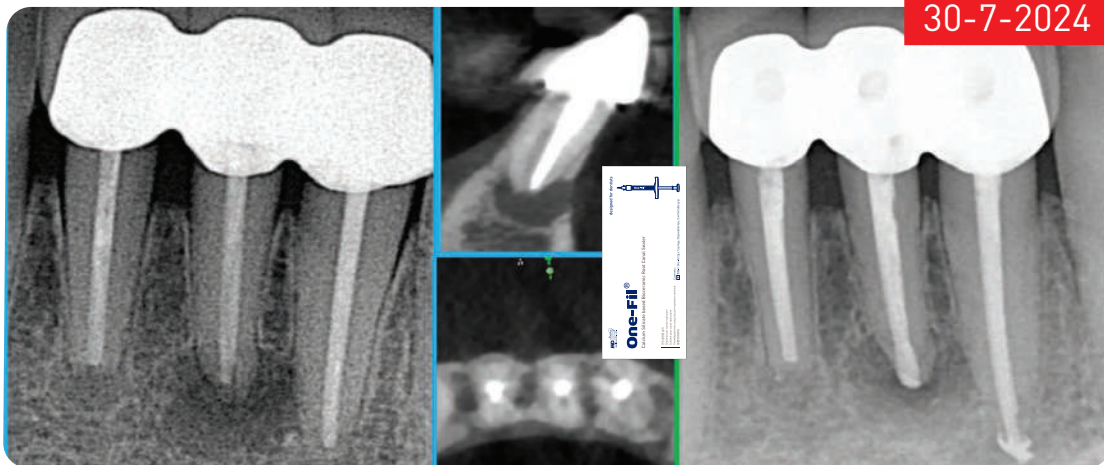

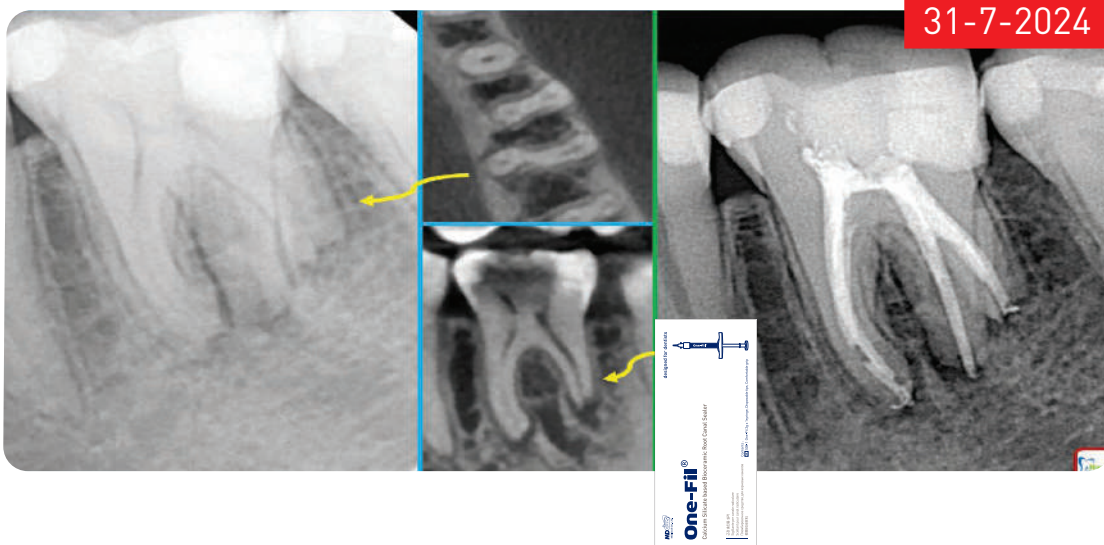

2024



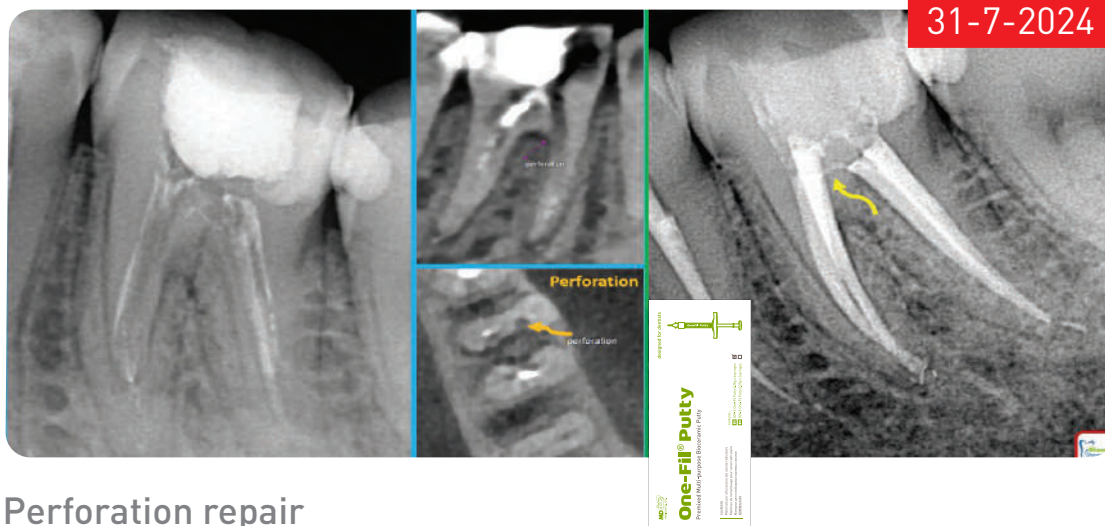

Perforation repair

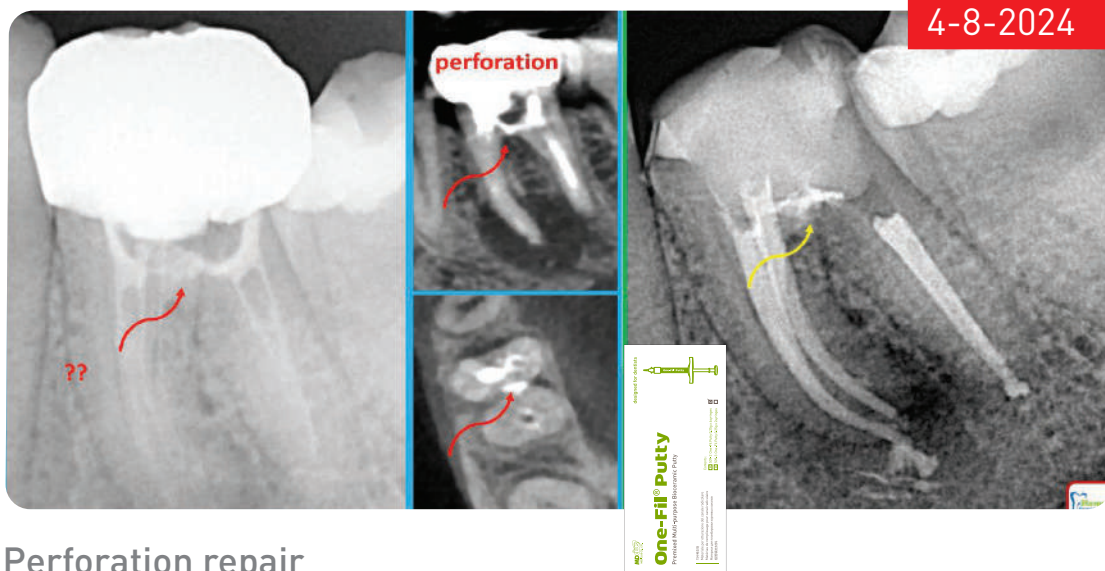

Perforation repair

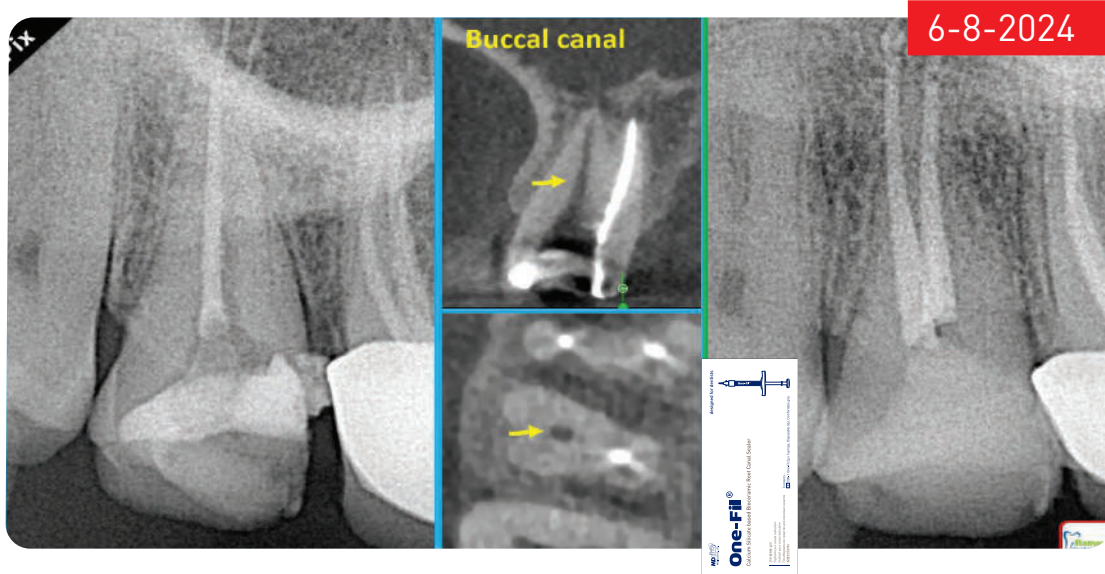

A maxillary 2nd molar with 2 roots

endo diary | 52

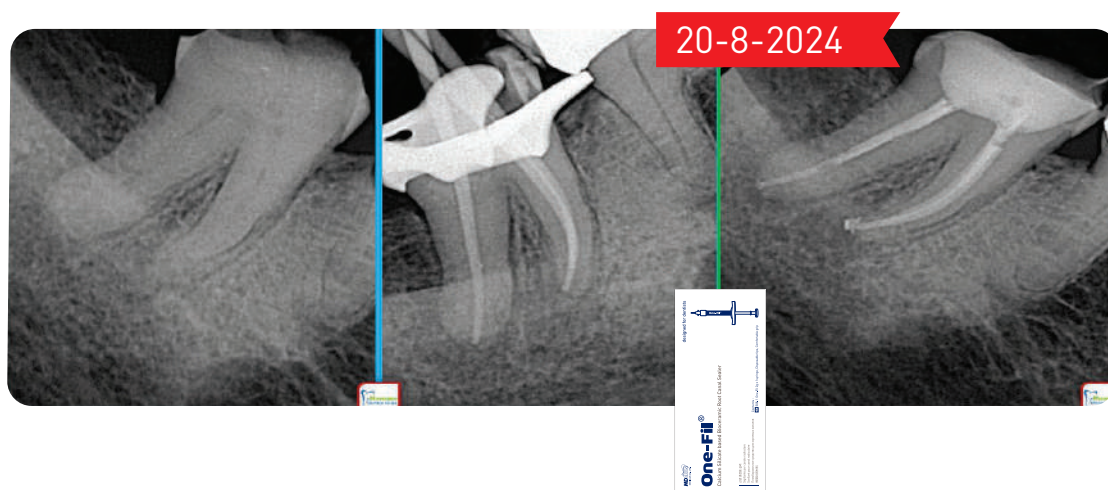

2024

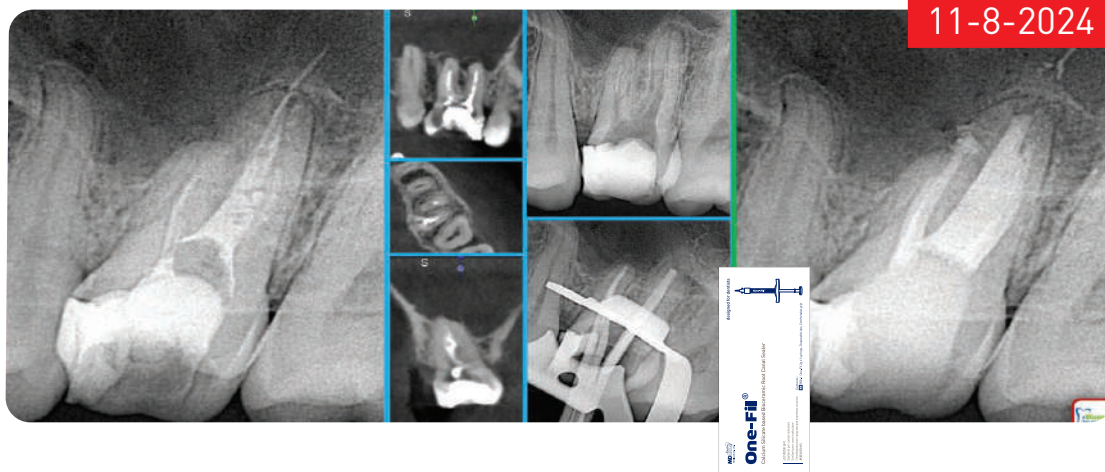

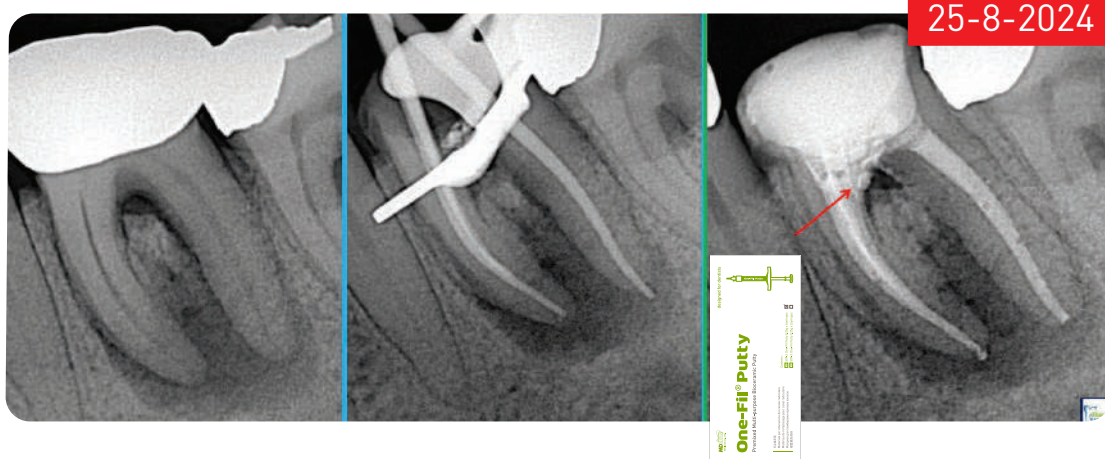

Perforation repair

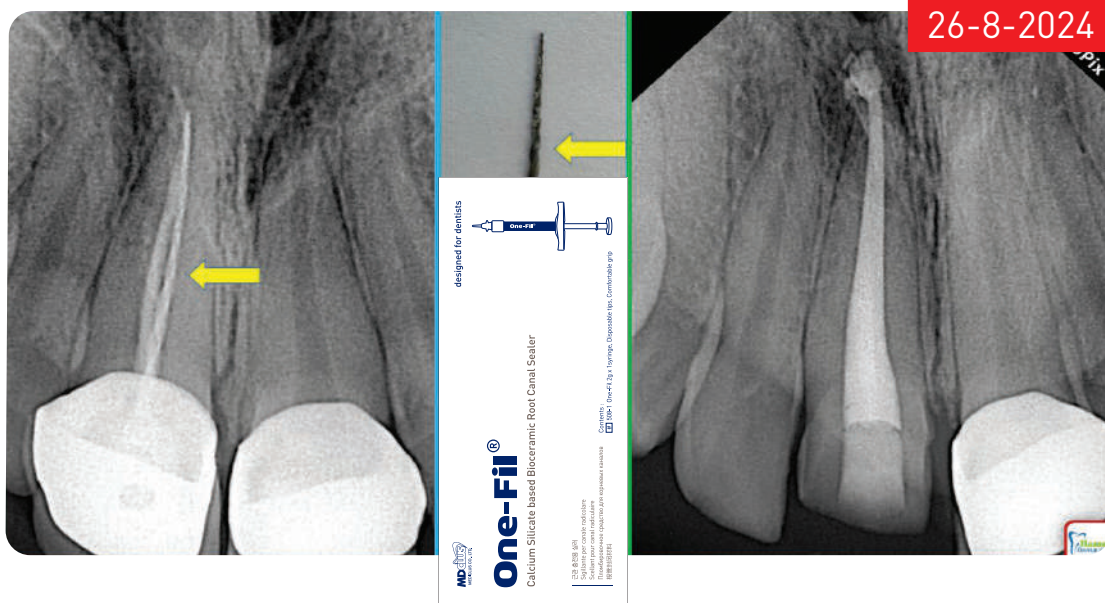

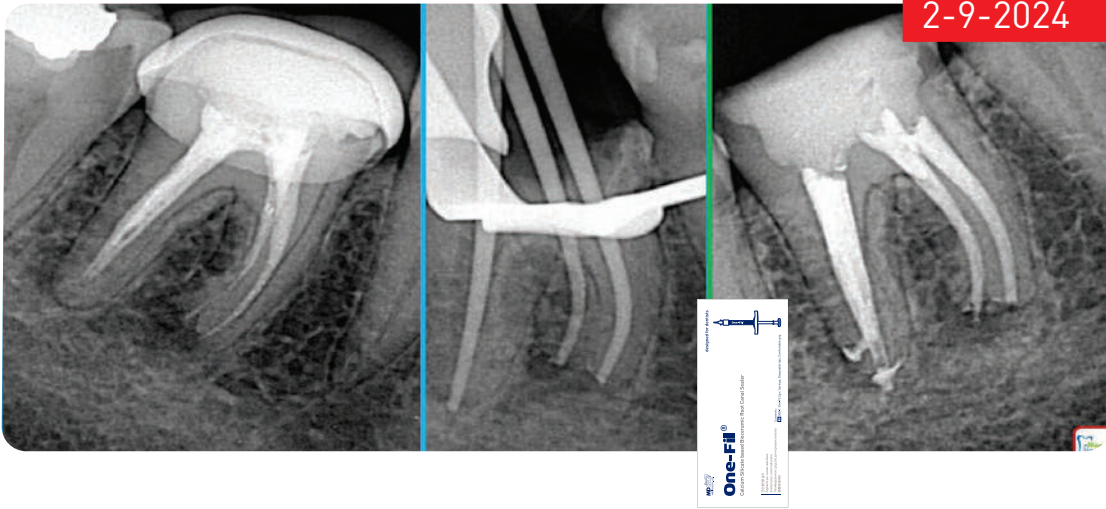

2024

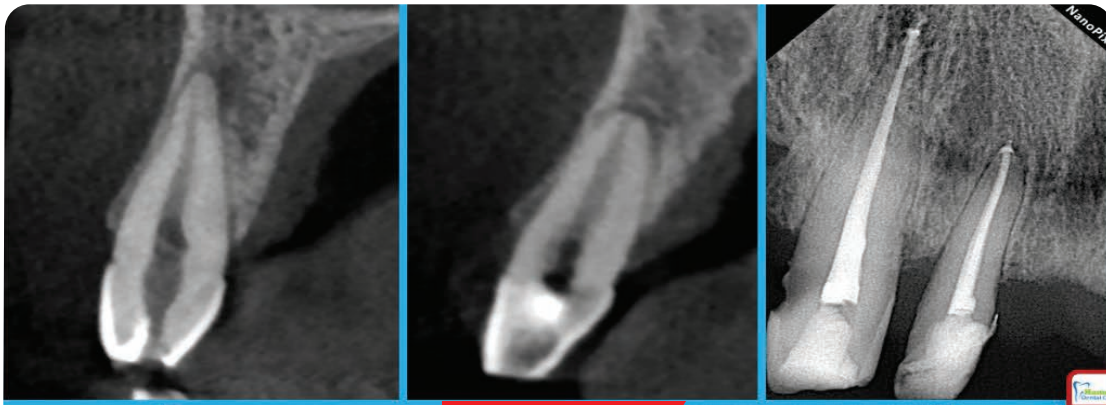

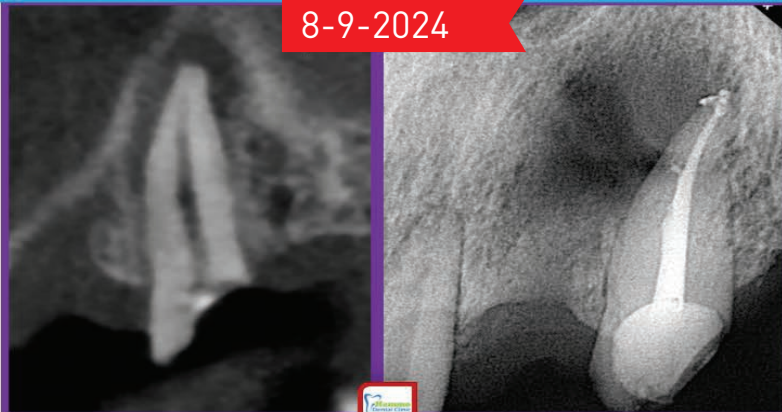

2024

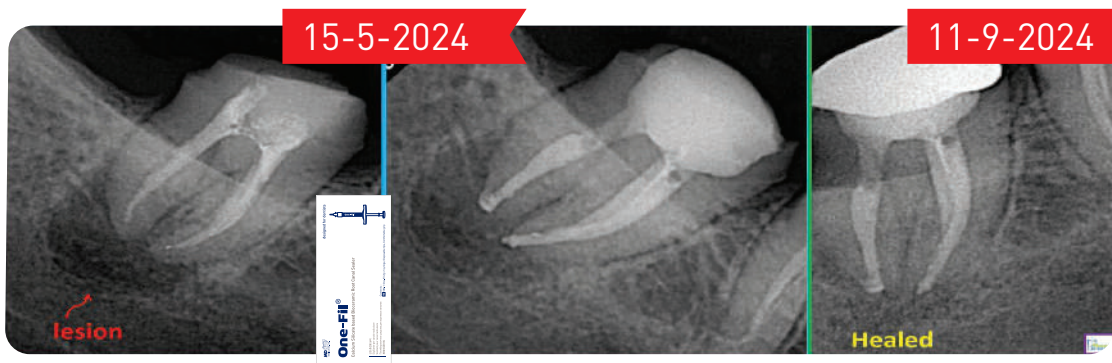

Healed after 4 months with One-Fil®





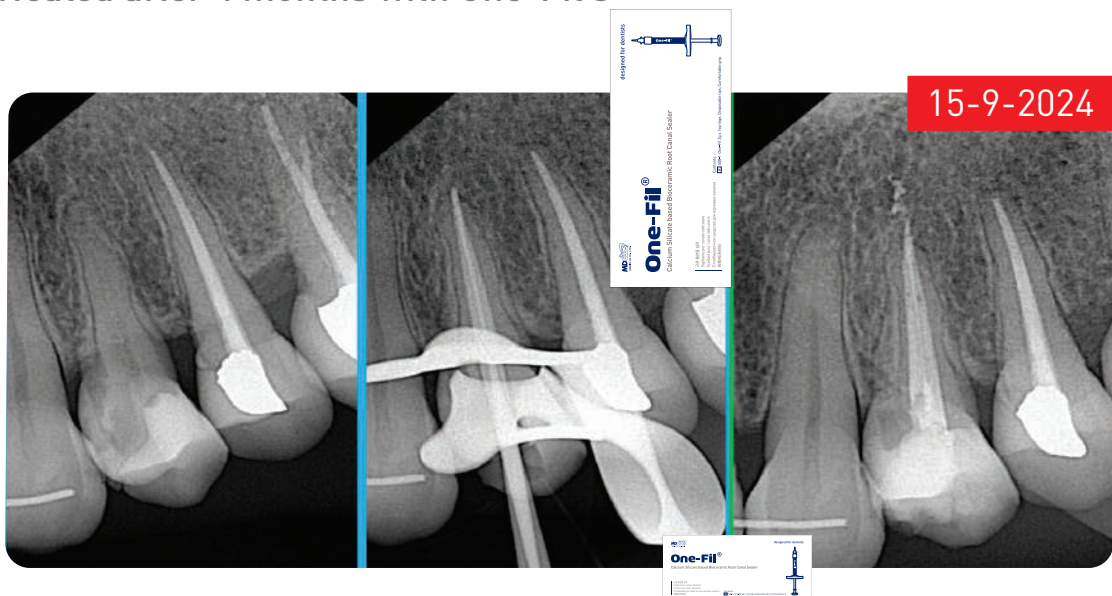

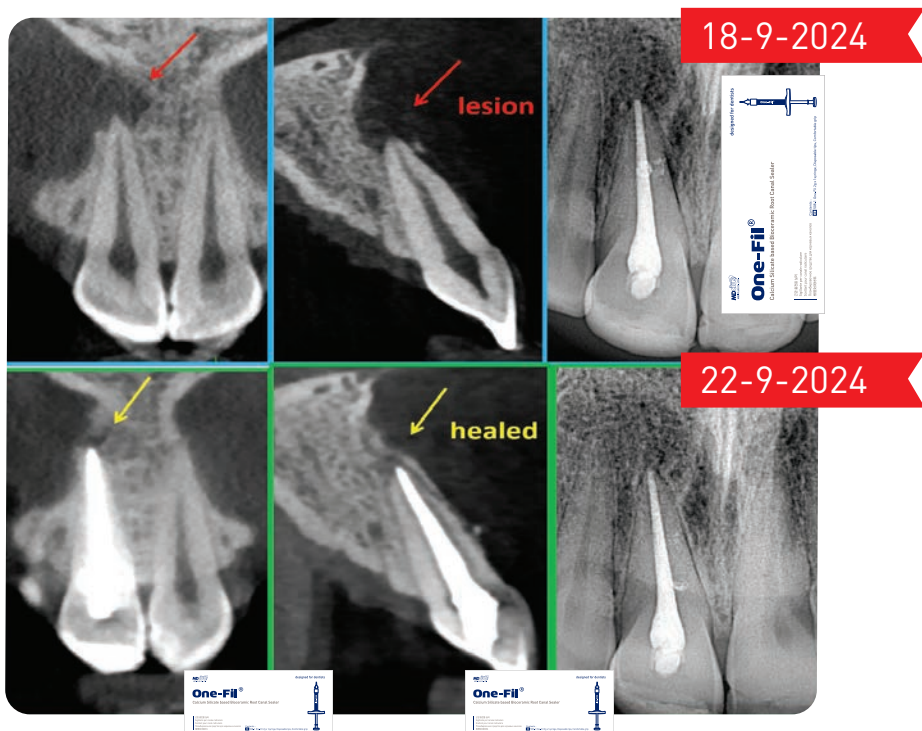

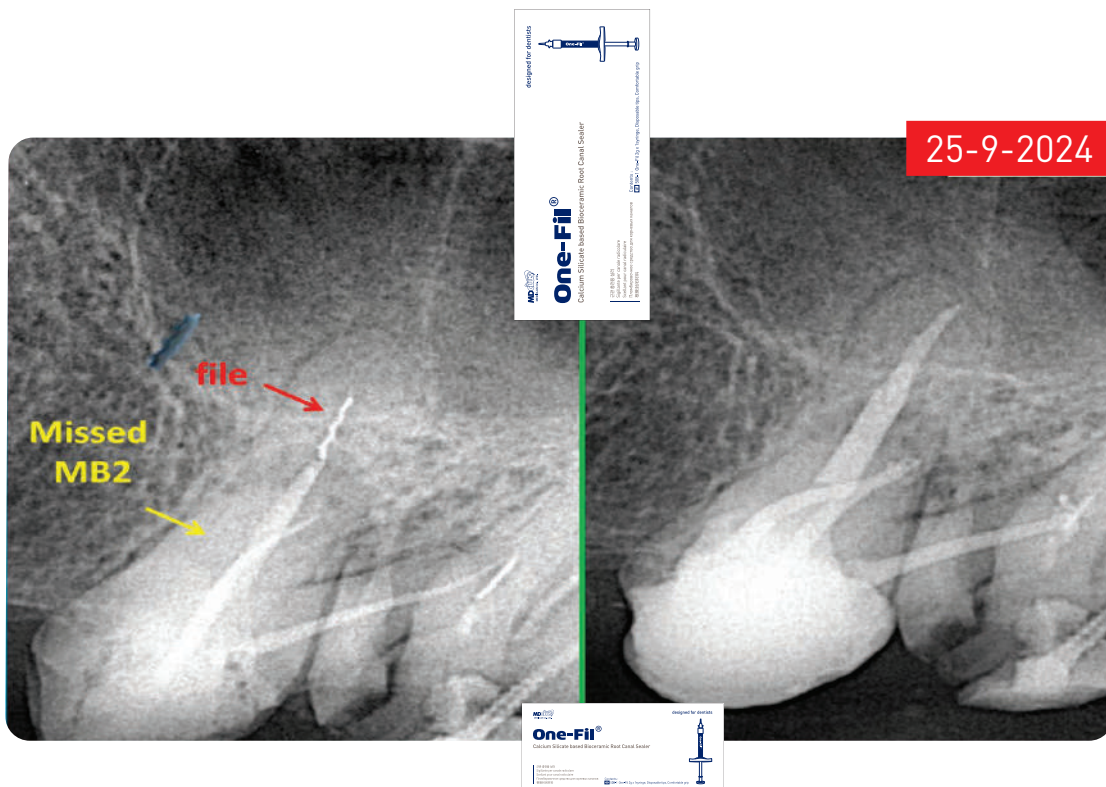

2024

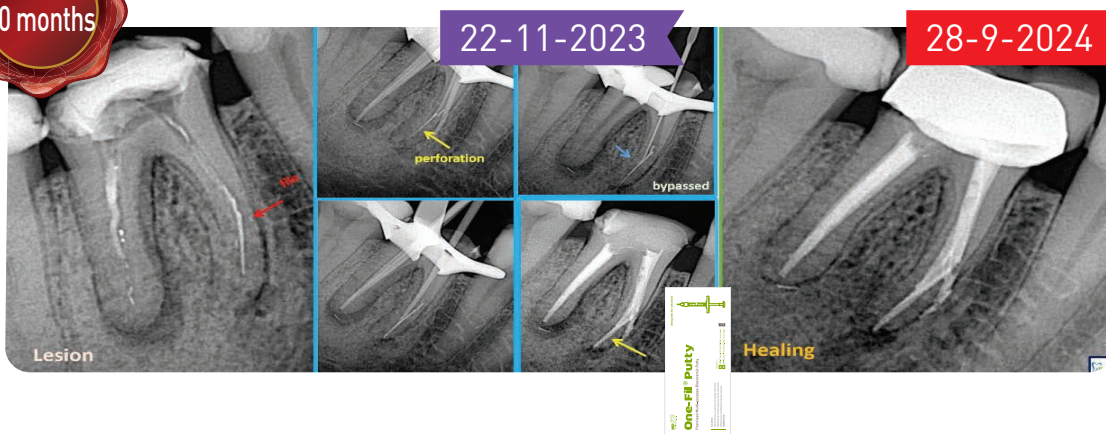

Perforation repair

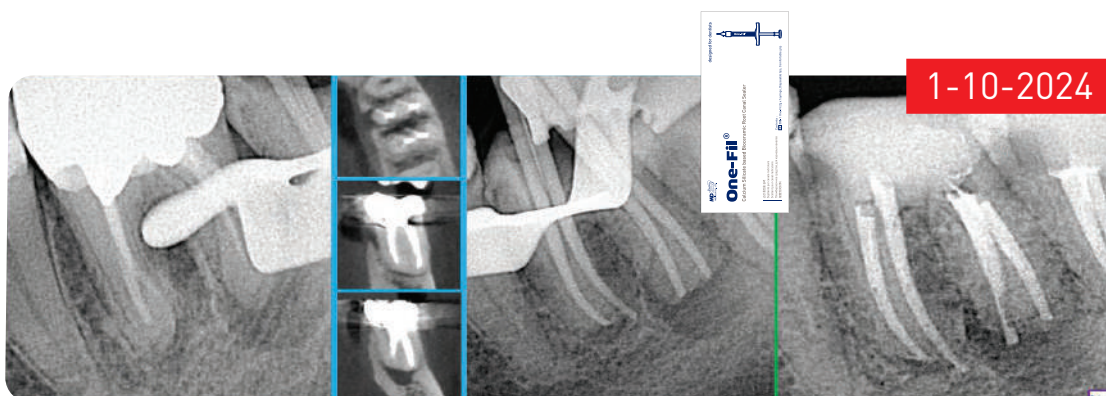

2024

25-9-2024



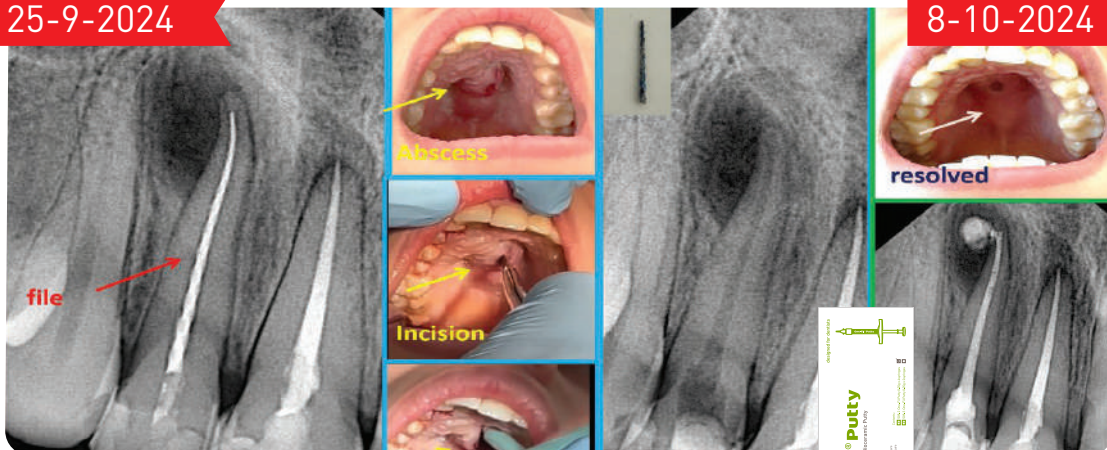

8-10-2024



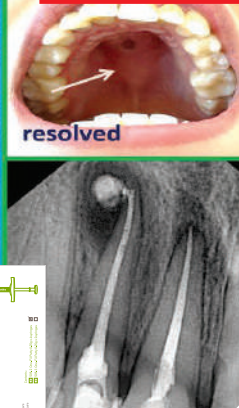

Perforation repair



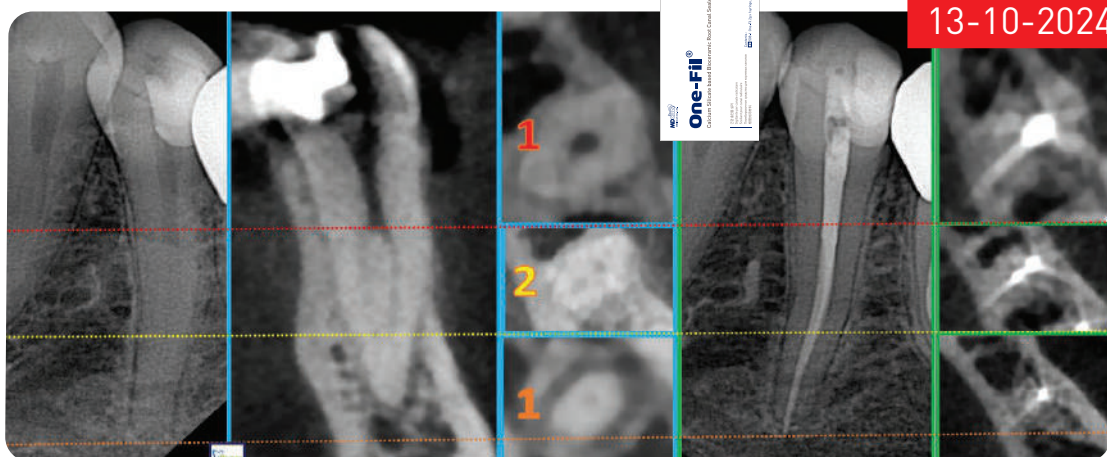

13-10-2024

A complex Anatomy

17-10-2024



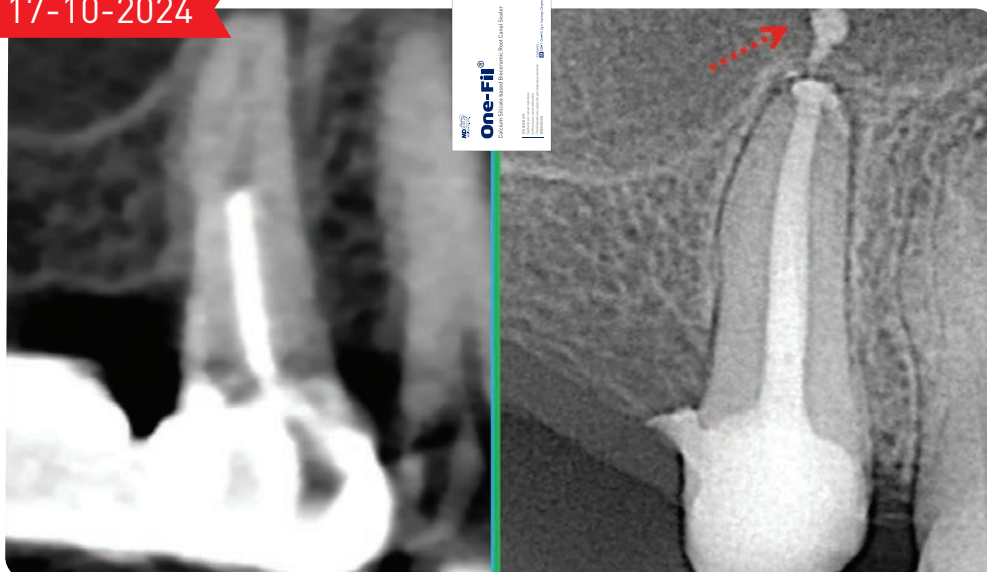

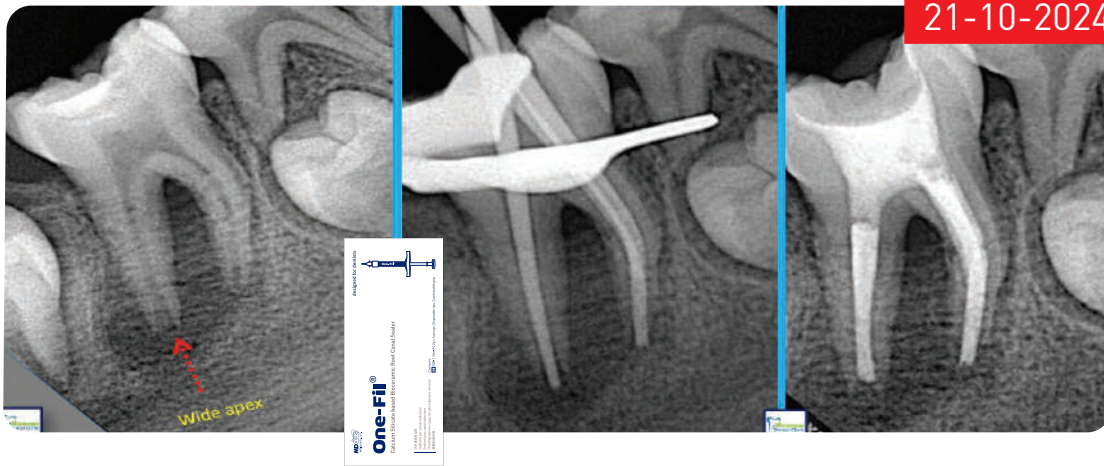

2024

Open Apex with One-Fil®



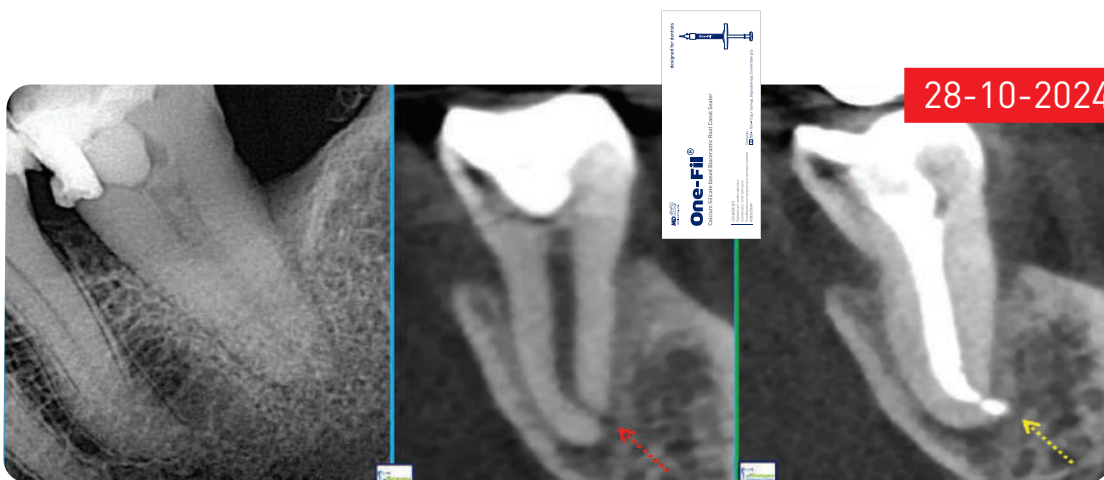

Lateral Foramen



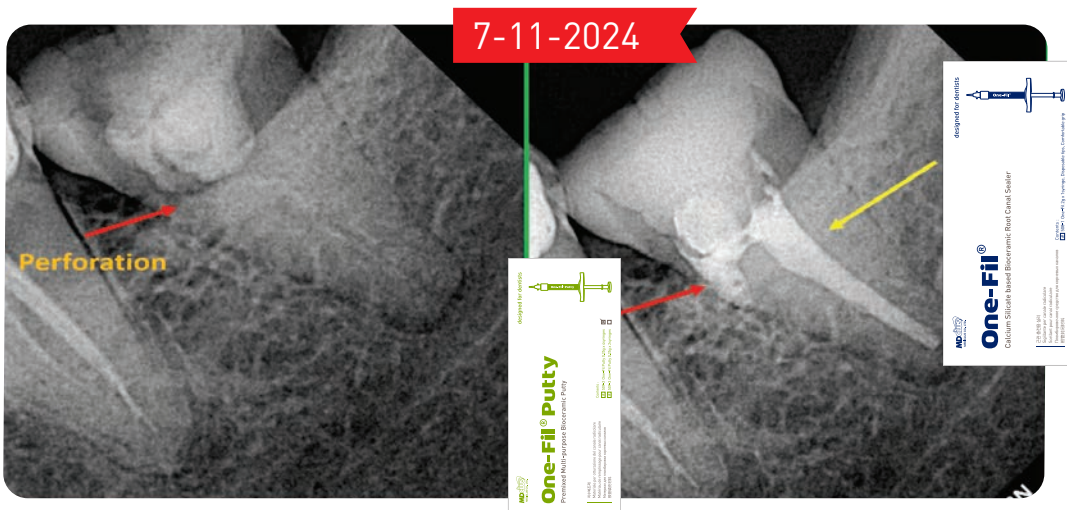

2024



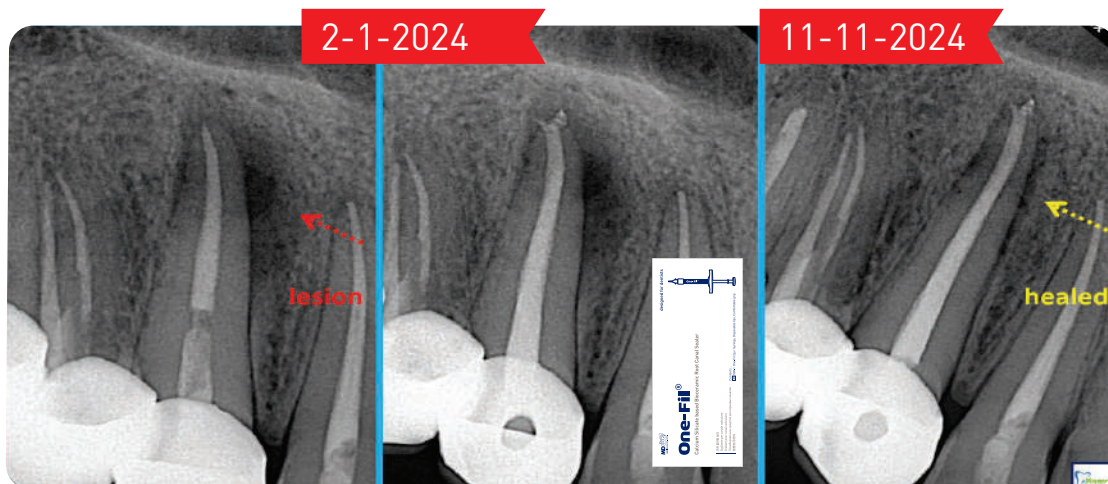

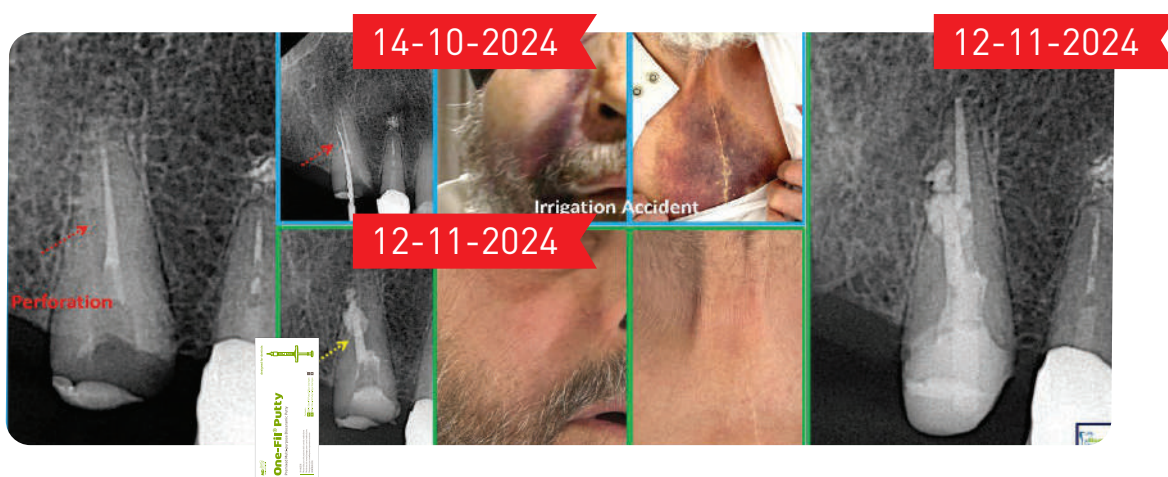

Perforation repair



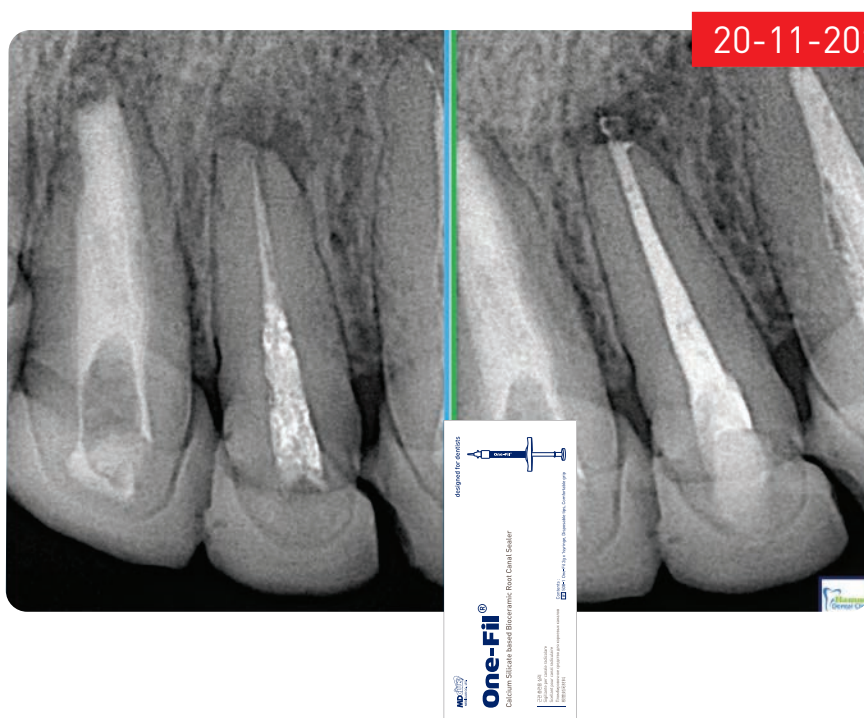

2024



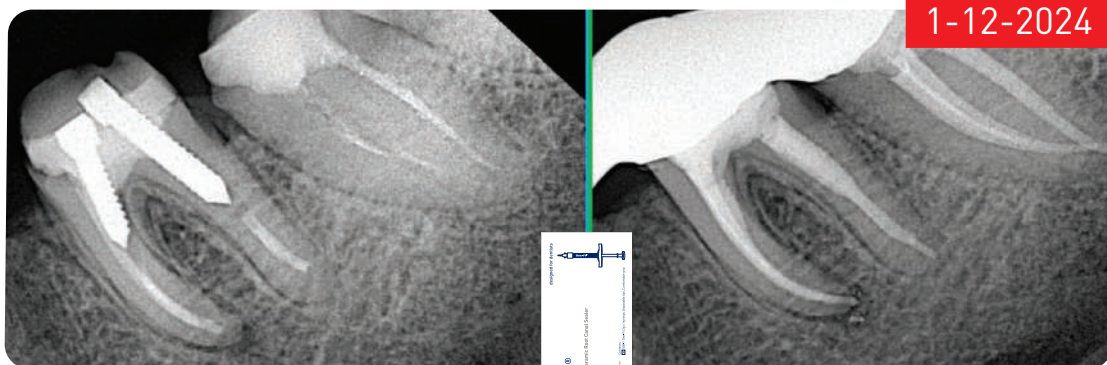

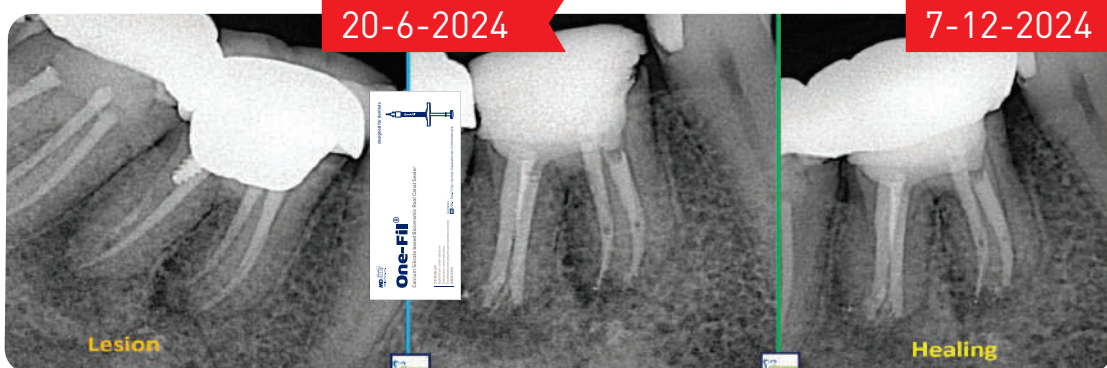

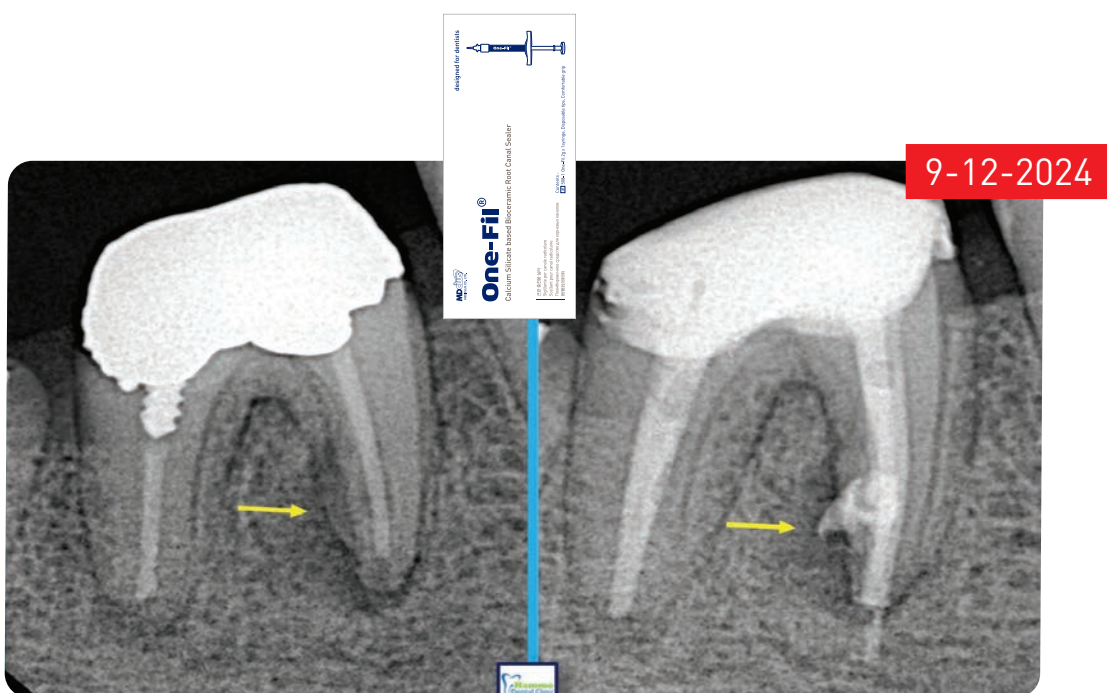

Lateral Canal

2024

designed for dentists

One-Fil®

Calcium Silicate based Bioceramic Root Canal Sealer

근관 충전용 실러
Séillant per canale radicolare
Scellant pour canal radulaire
Пломбировочное средство для корневых каналов
根管封药材料

Contents :
[] 50g-1 One-Fil 2g x 1 syringe, Disposable tips, Comfortable grip

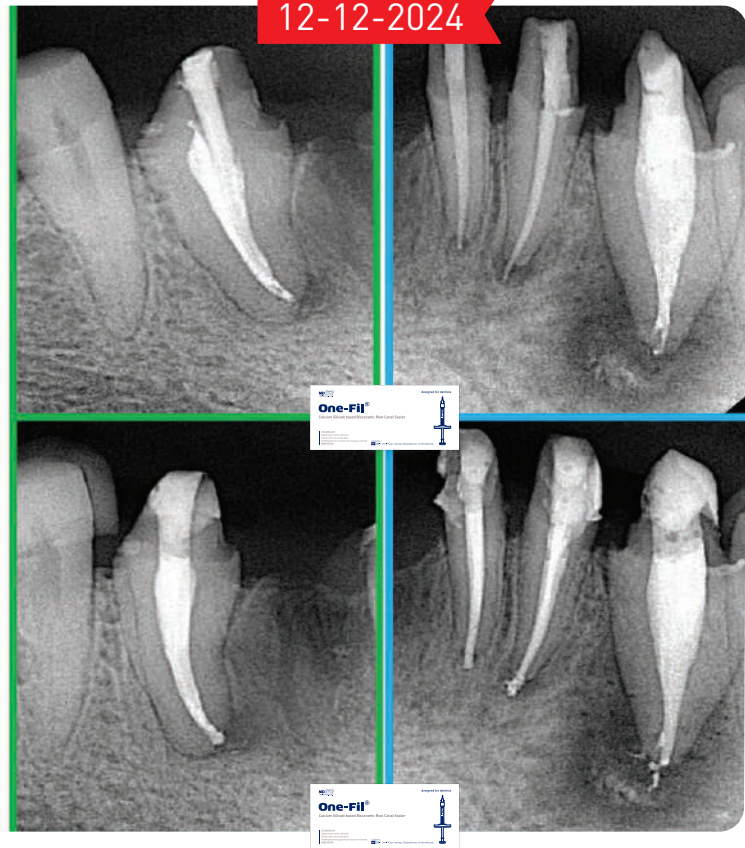

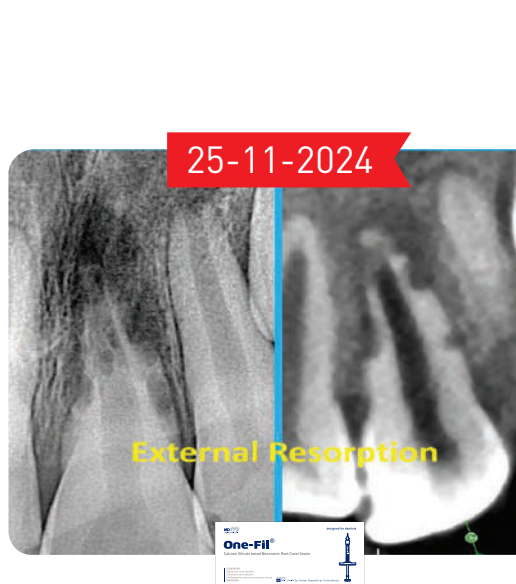

designed for dentists

One-Fil®

Calcium Silicate based Bioceramic Root Canal Sealer

근관 충전용 실러
Séillant per canale radicolare
Scellant pour canal radulaire
Пломбировочное средство для корневых каналов
根管封药材料

Contents :
[] 50g-1 One-Fil 2g x 1 syringe, Disposable tips, Comfortable grip

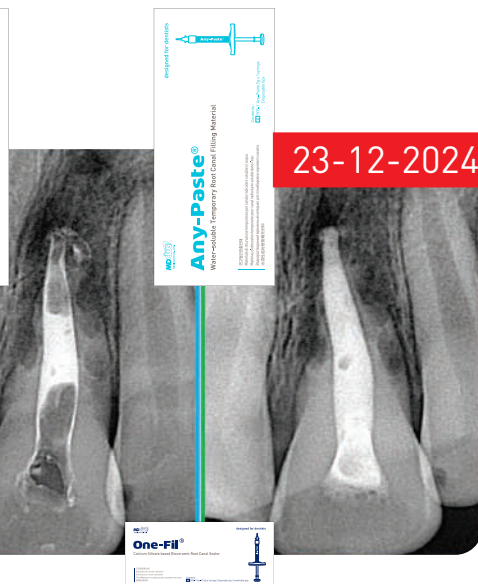

designed for dentists

Any-Paste®

Water-soluble Temporary Root Canal Filling Material

근관 충전용 실러
Séillant per canale radicolare
Scellant pour canal radulaire
Пломбировочное средство для корневых каналов
根管封药材料

Contents :
[] 50g-1 Any-Paste 2g x 1 syringe, Disposable tips, Comfortable grip

An attempt to save the tooth



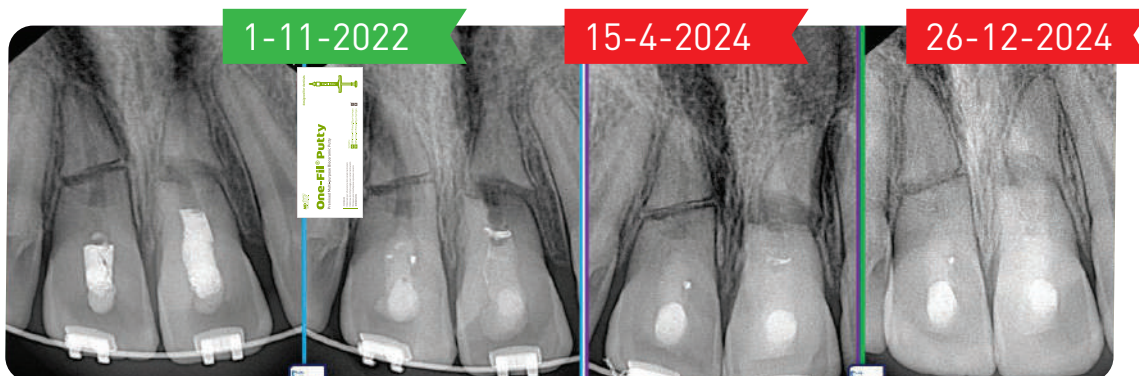

2024

Heroic Attempt!!



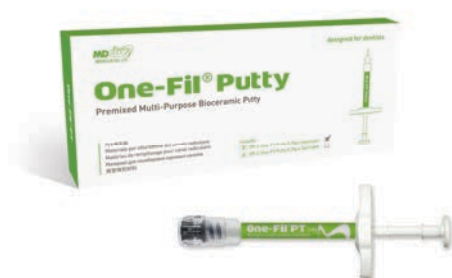

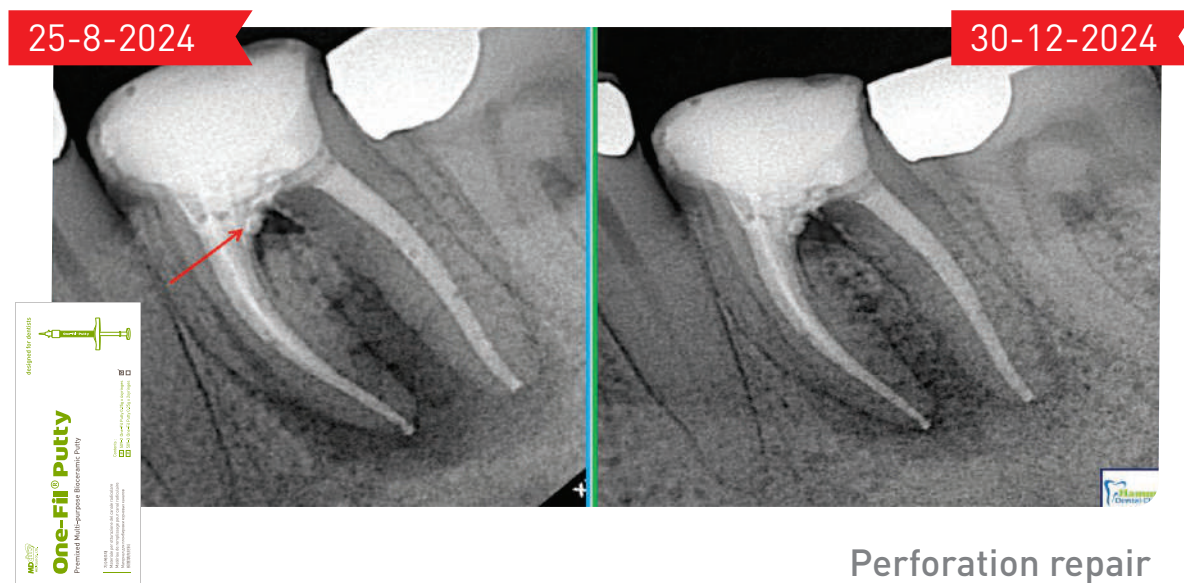

Perforation repair

2025





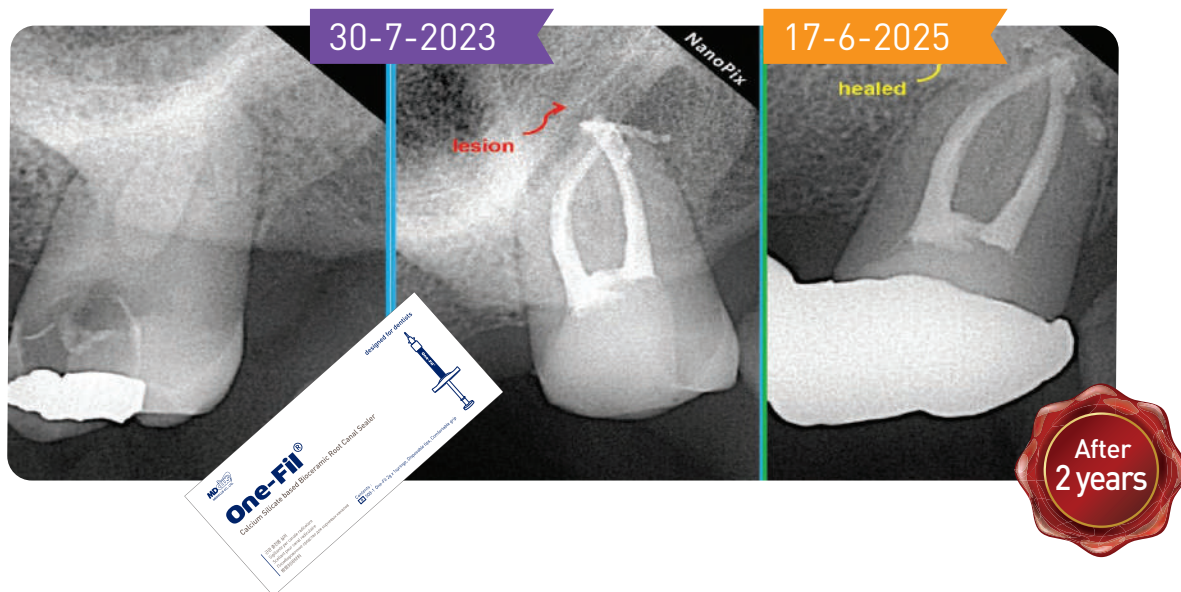

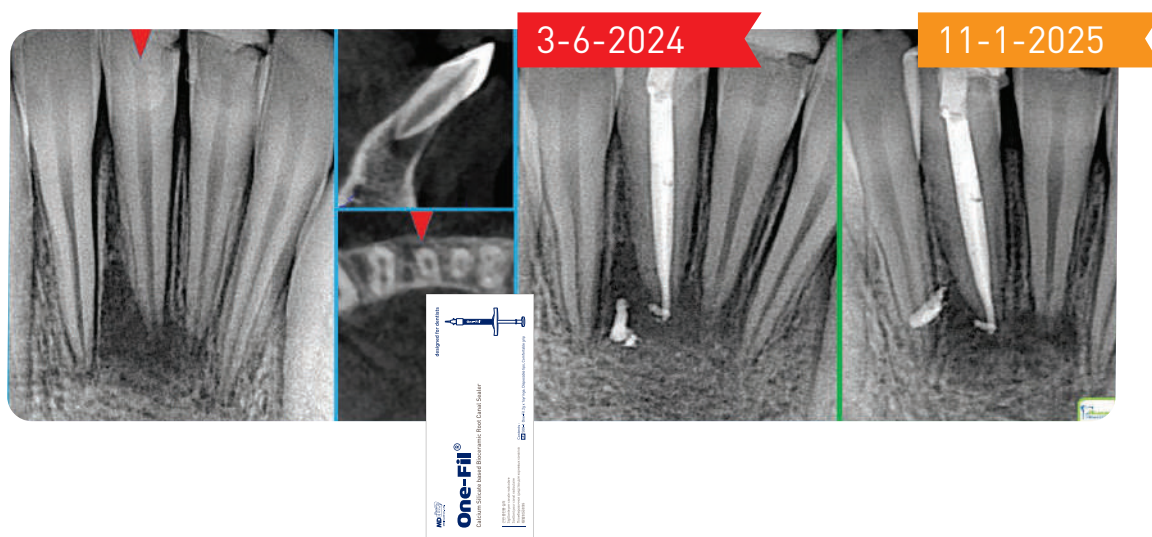

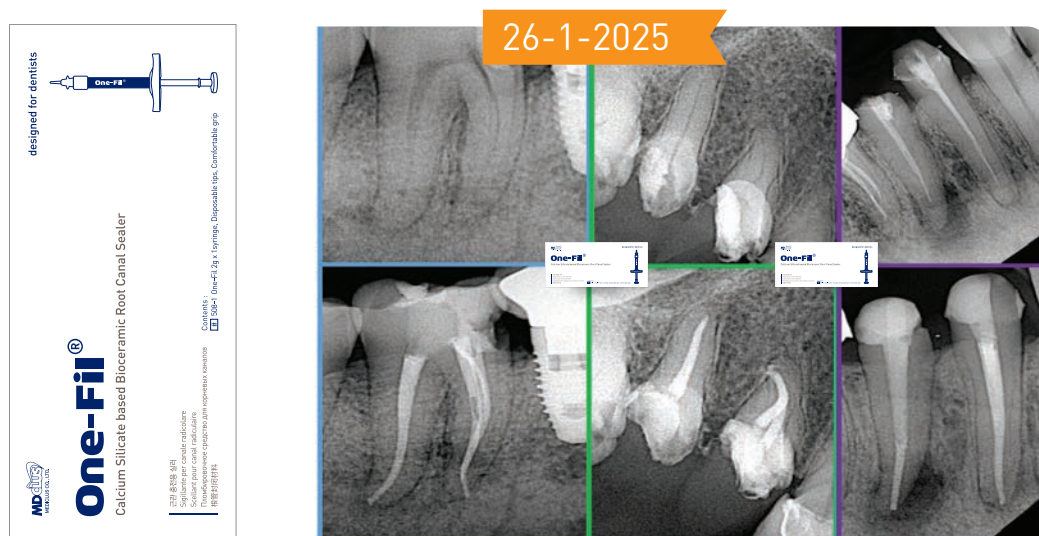

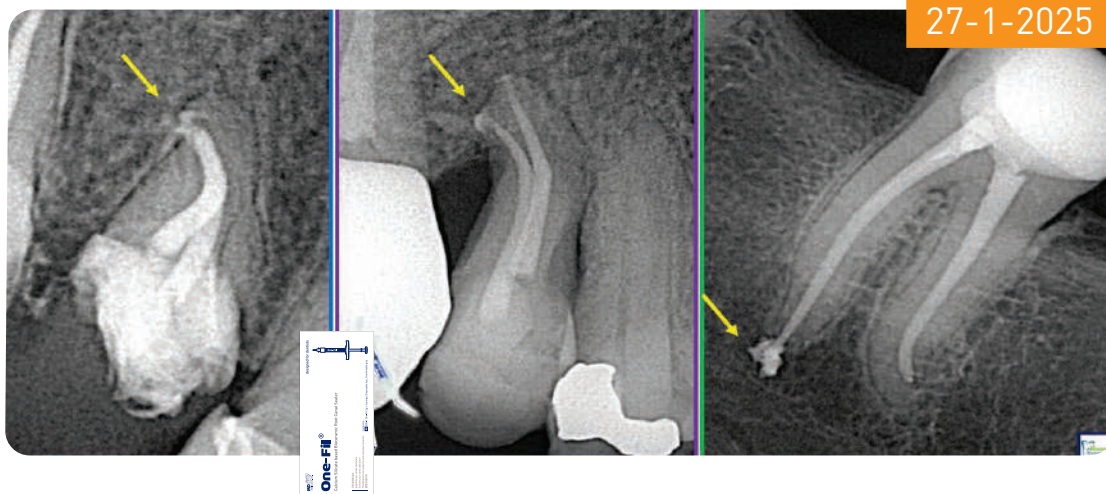

27-1-2025

I Love Sealer Puffs



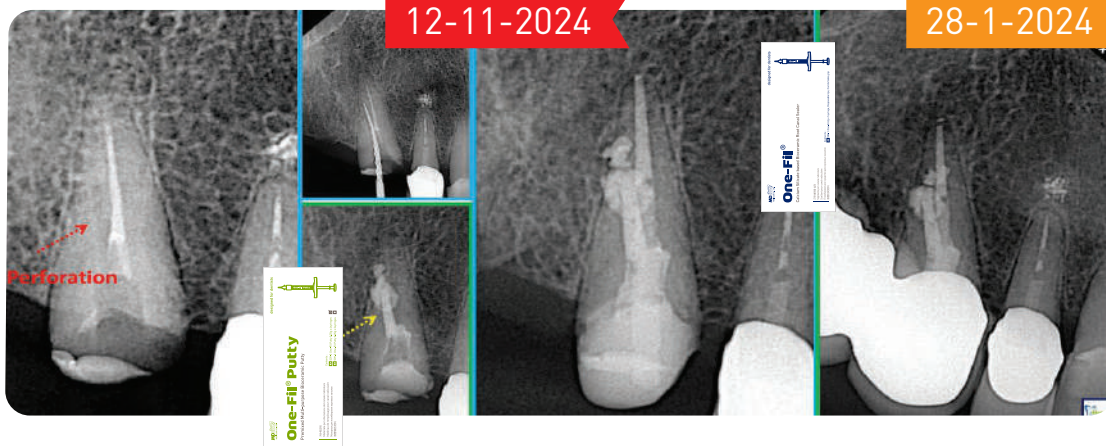

12-11-2024

28-1-2024

Perforation repair



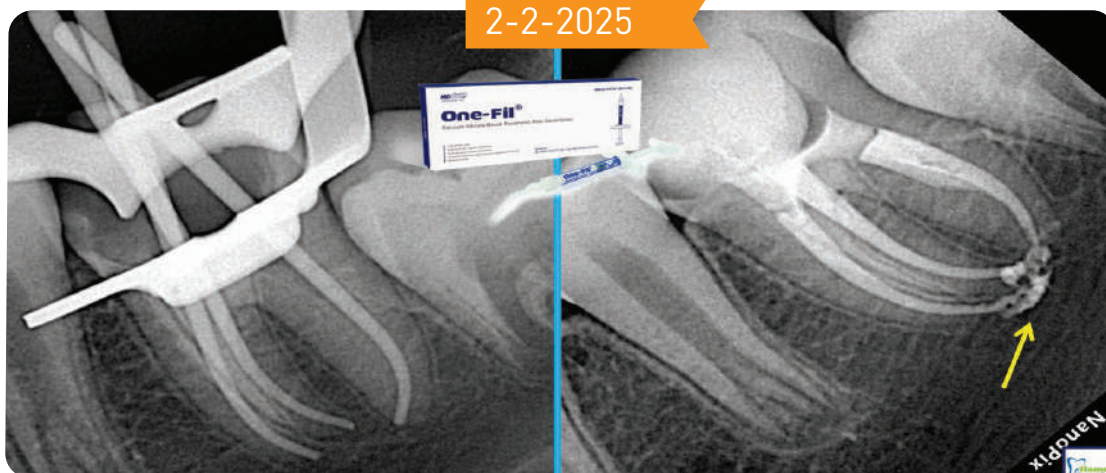

2-2-2025

One-Fil® Puffs is harmless

2025

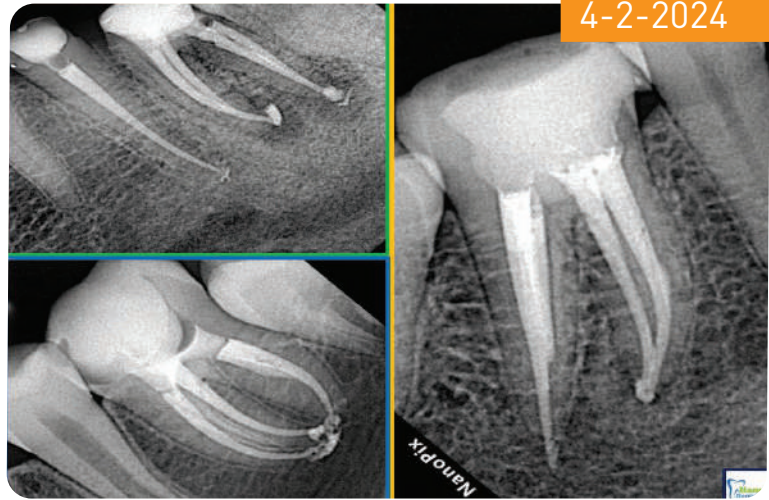

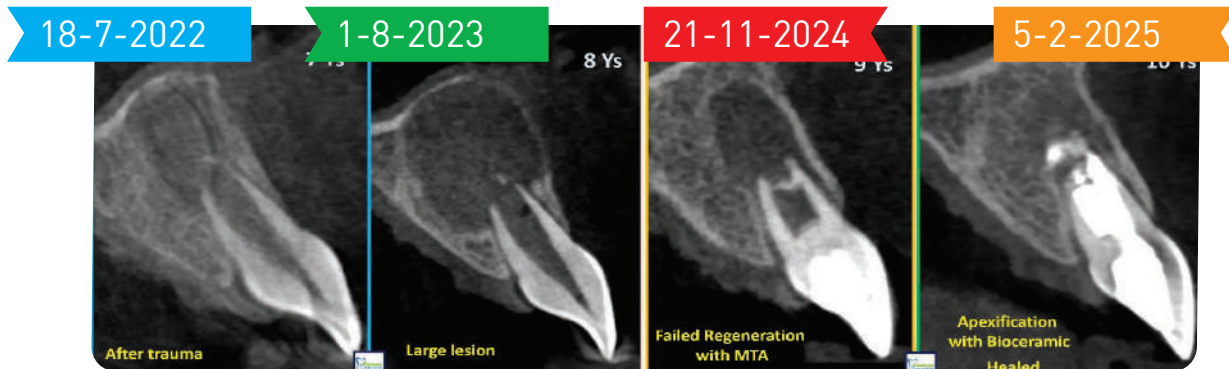

Don't stop until it's done

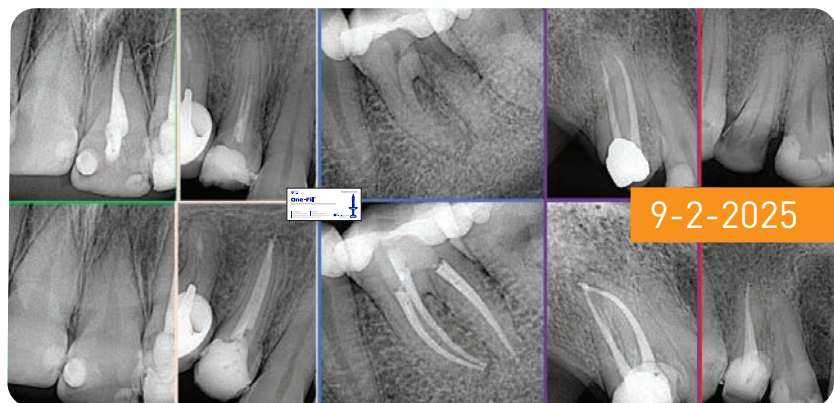

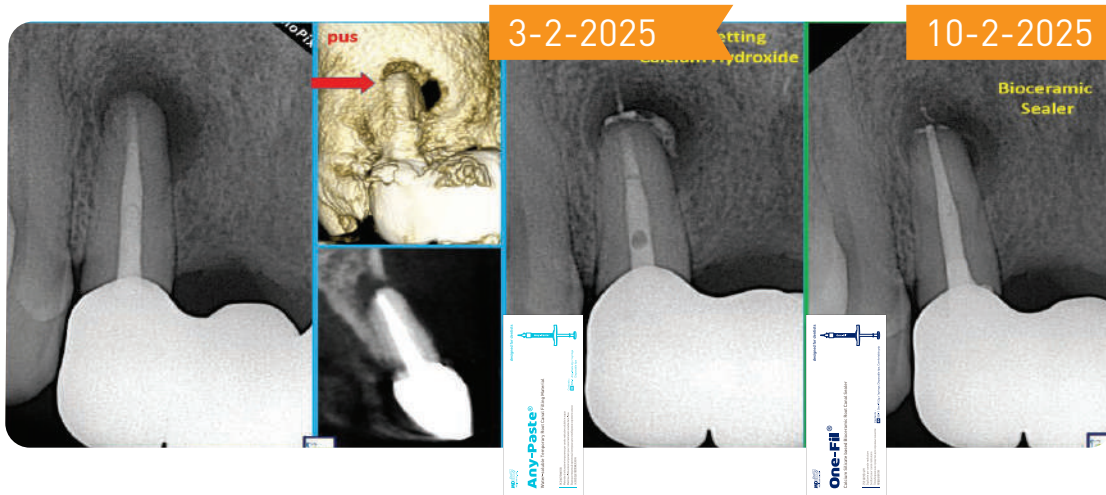

Chronic Abscess

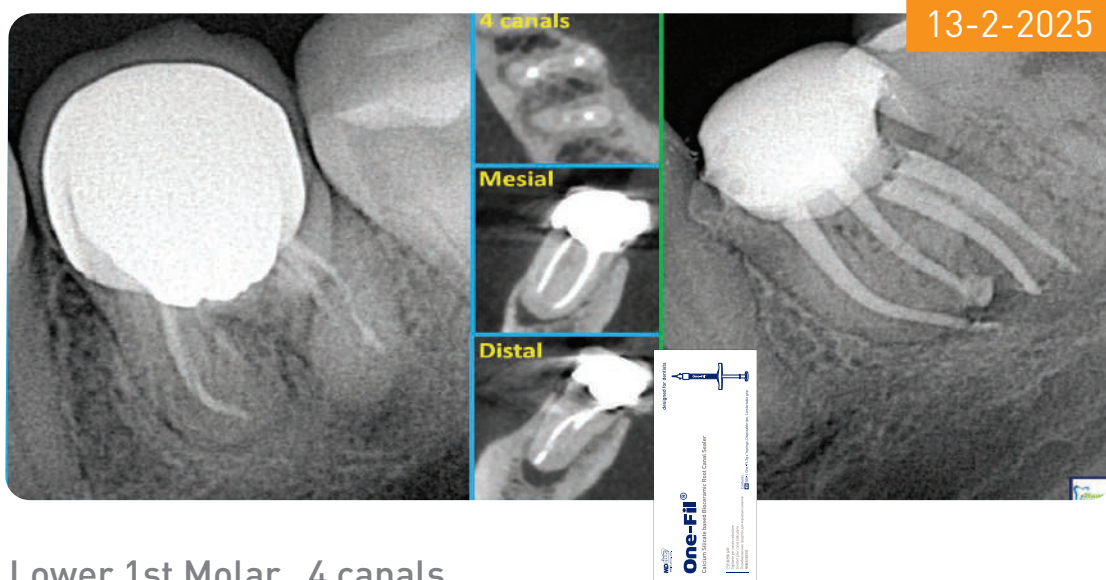

Lower 1st Molar...4 canals

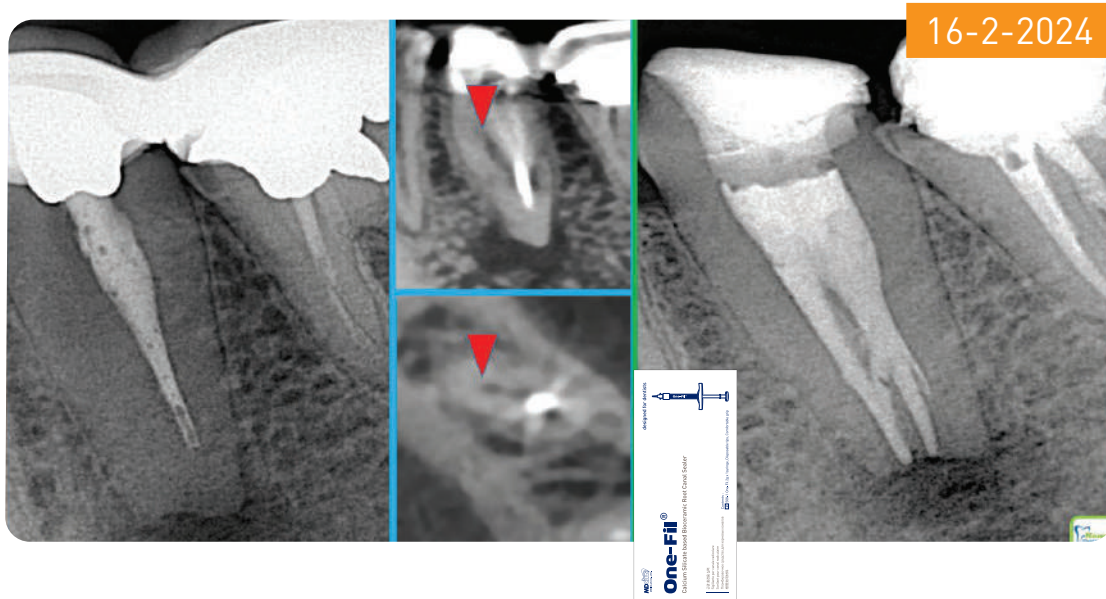

2025

2025

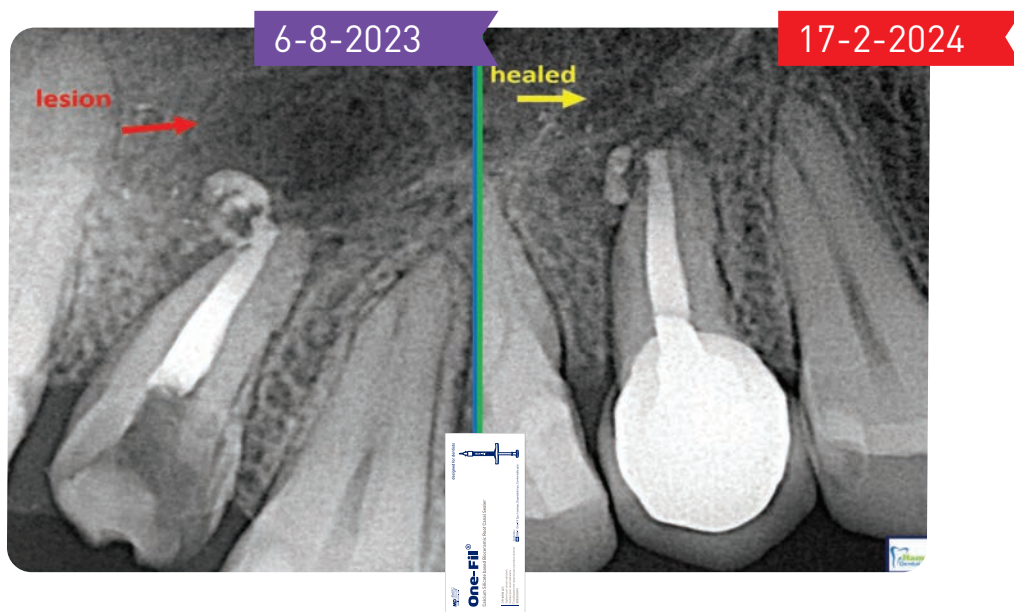

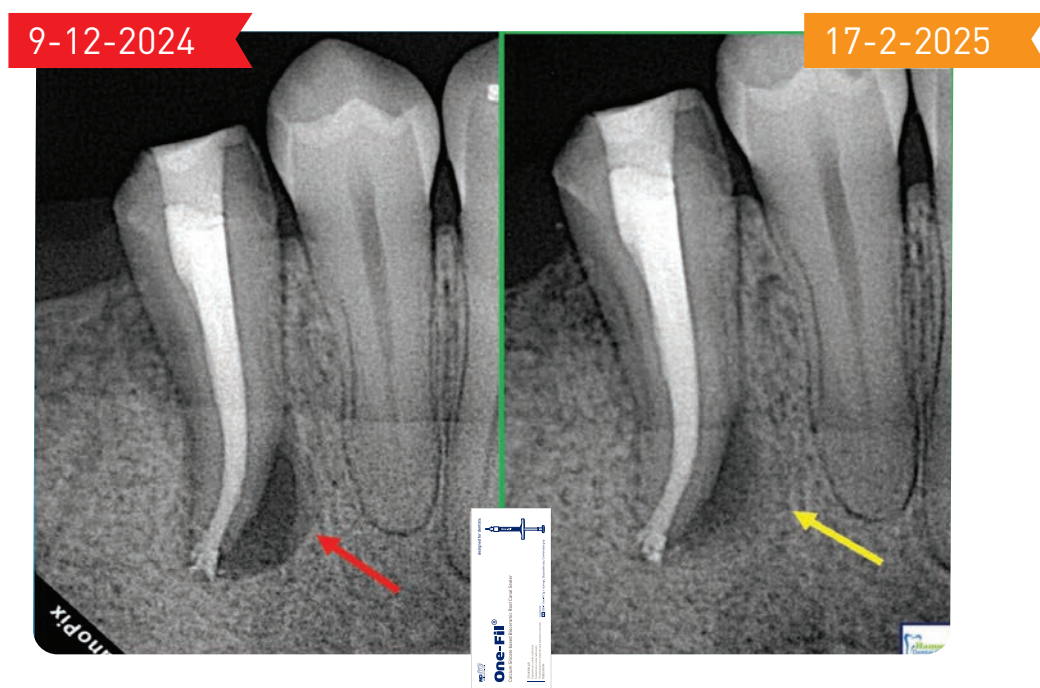

Healing....



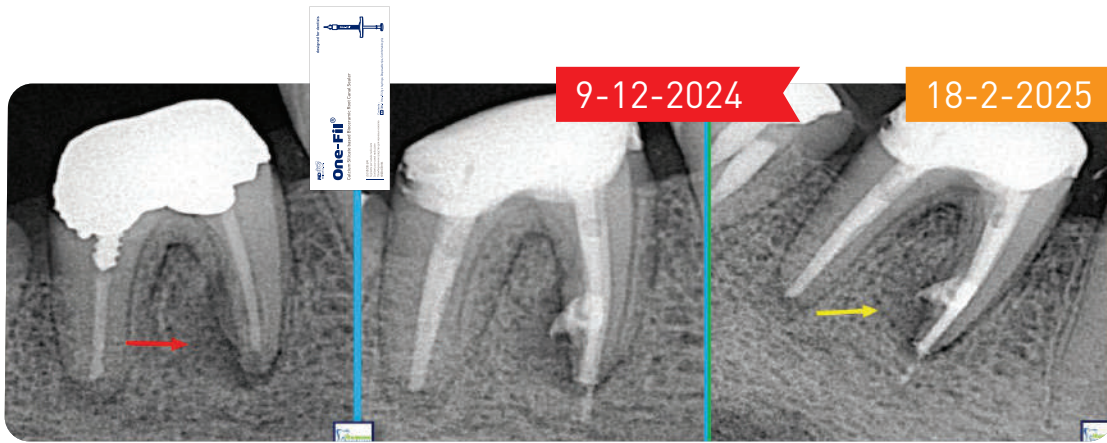

2025

Lateral Canal



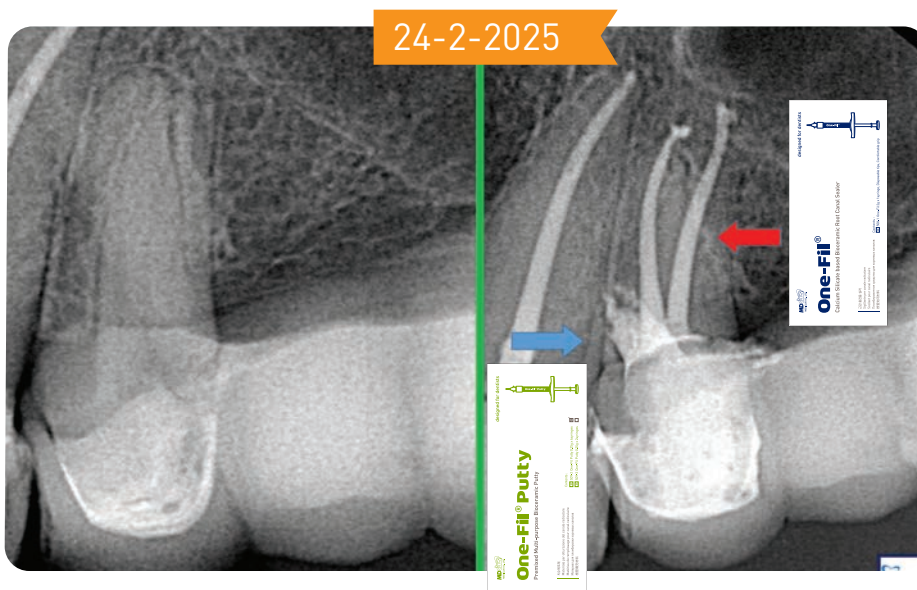

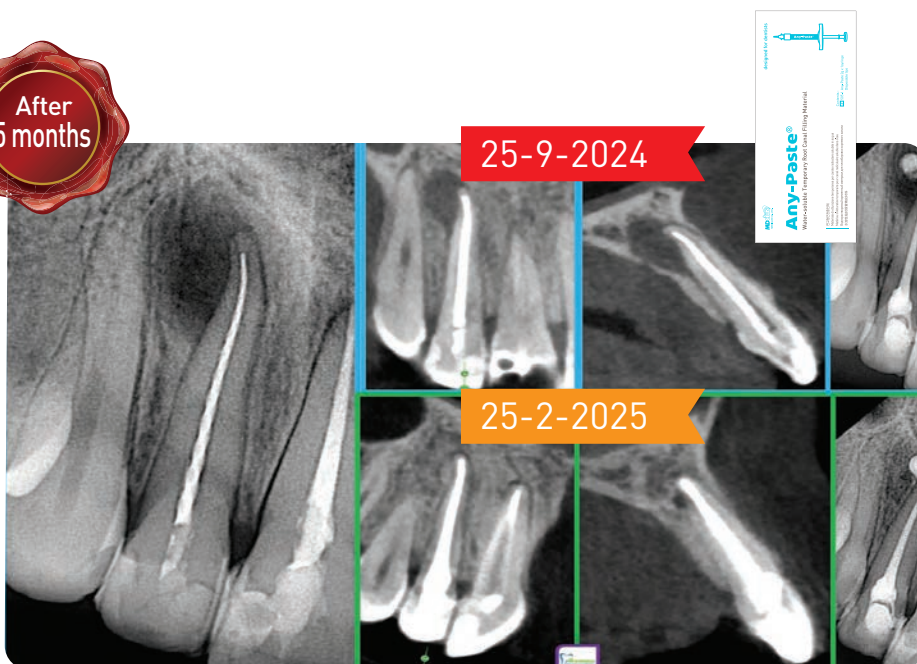

www.mediclus.co.kr

(주) 메디클러스

서울사무소	010-6416-2875
-------	---------------

04510 서울시 중구 청파로 464 브라운스톤 206호
팩스 : 02-6499-1006 / E-mail : saleskr@mdclus.com

본 사	기술연구소
-----	-------

28576 충북 청주시 흥덕구 송정동 공단로 134 세종테크노밸리 1210호
전화 : 043-211-2877 / 팩스 : 043-211-2866



Instagram

